

Biplanar™ 600s

Intramedullary Nail
Lund University Hospital 2016



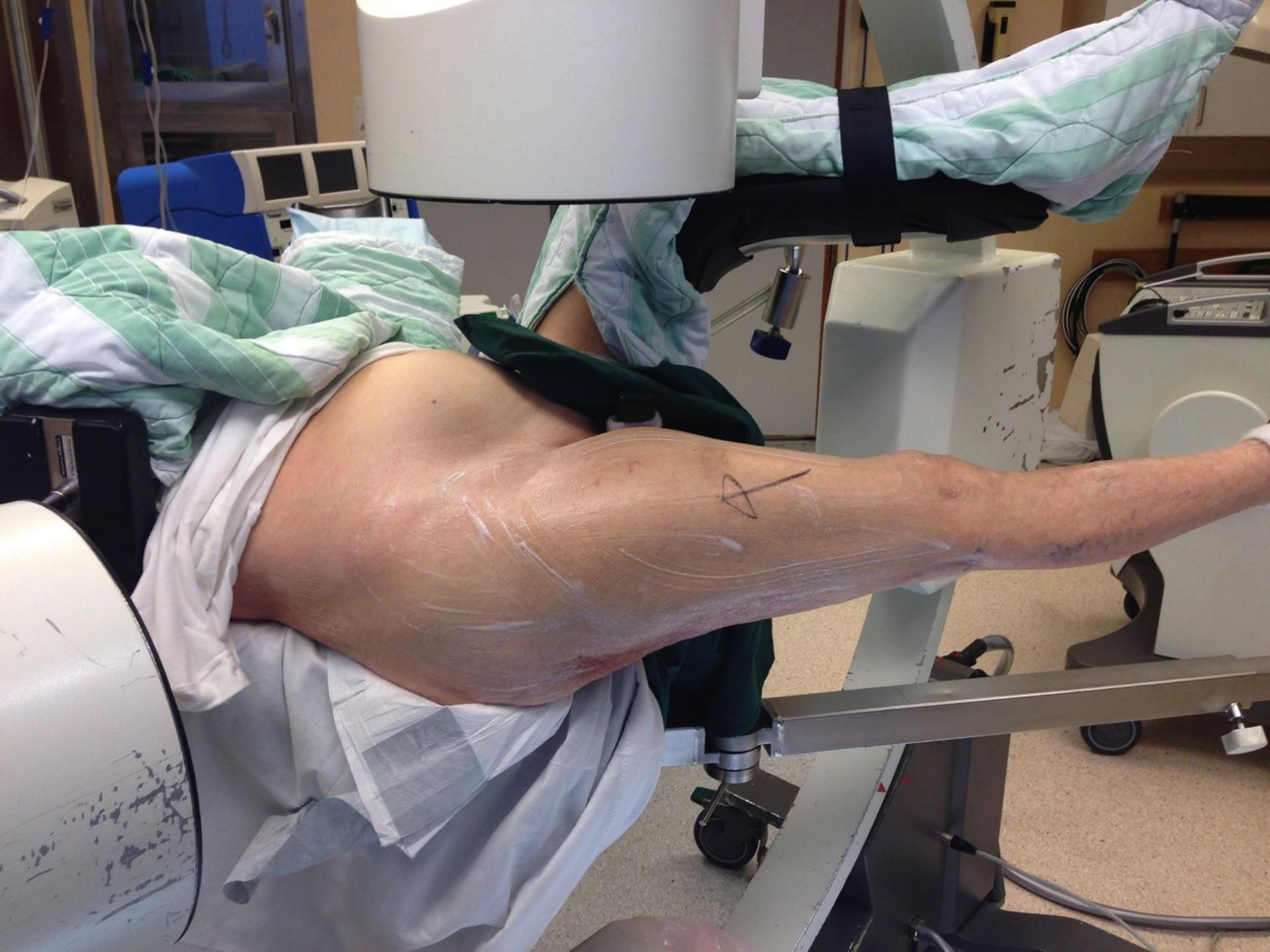

Biplanar™

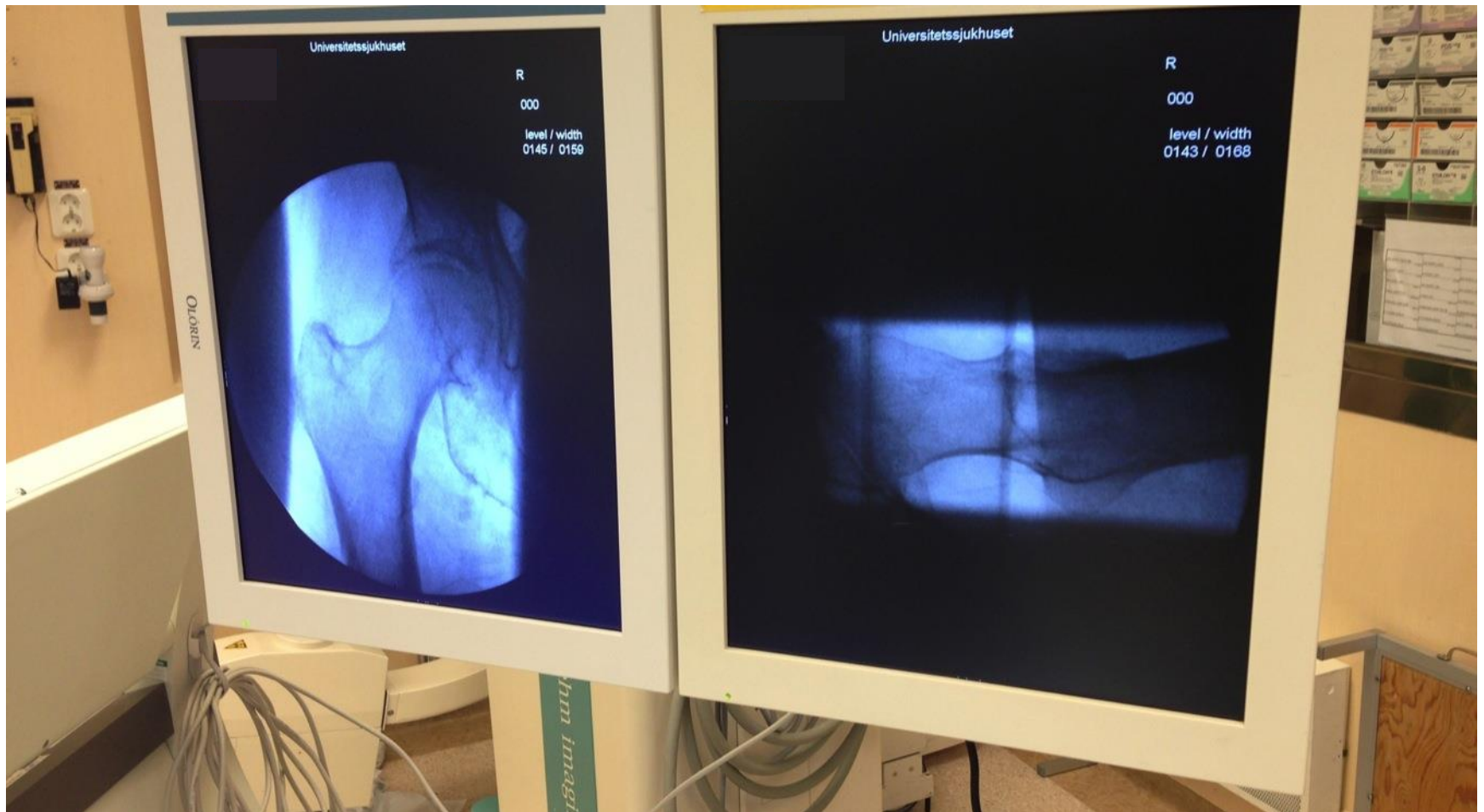

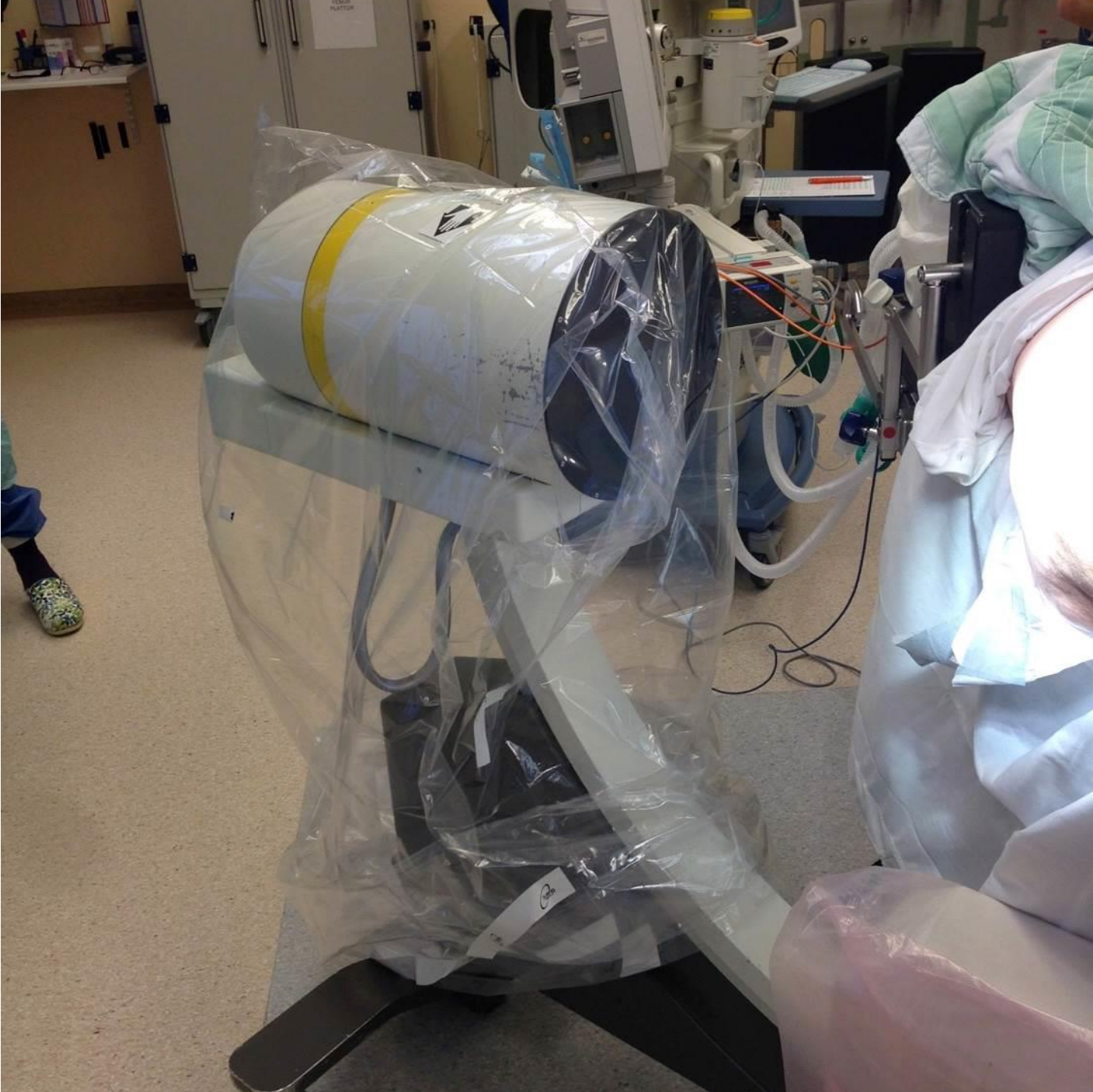

anar™



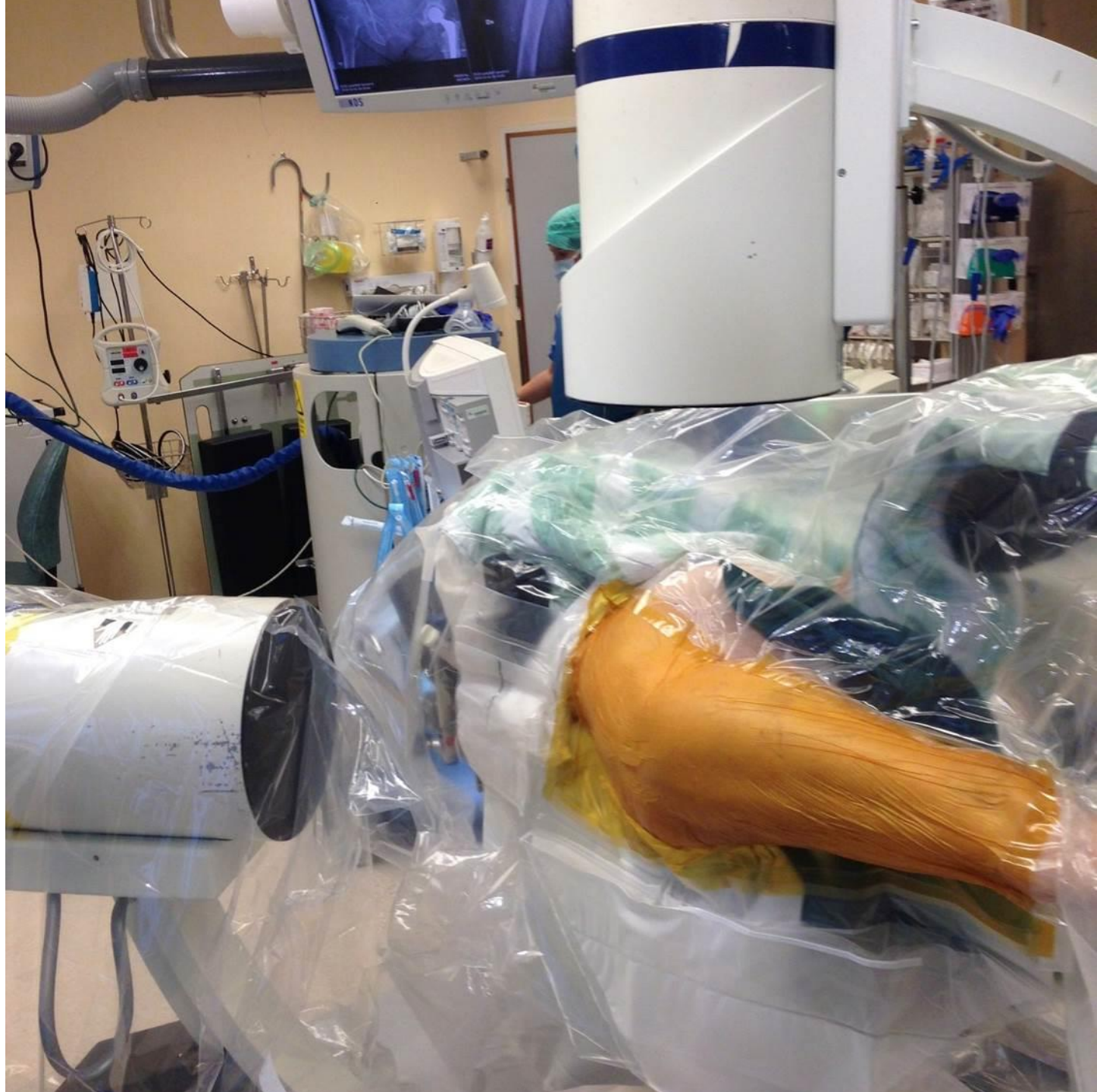

anar™



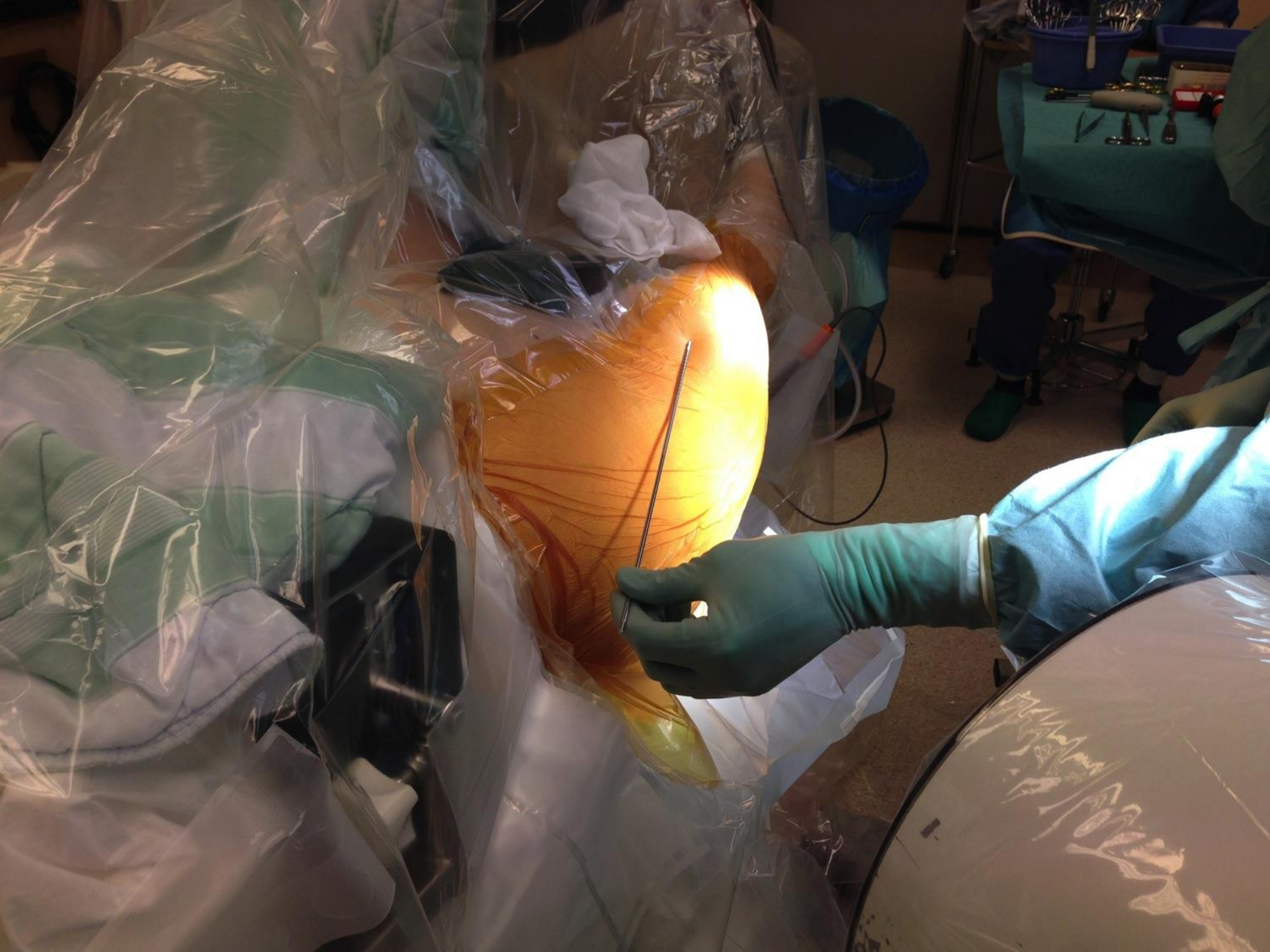

Universitetssjukhuset

R

000

level / width
0143 / 0162

OLÖRIN

anar™



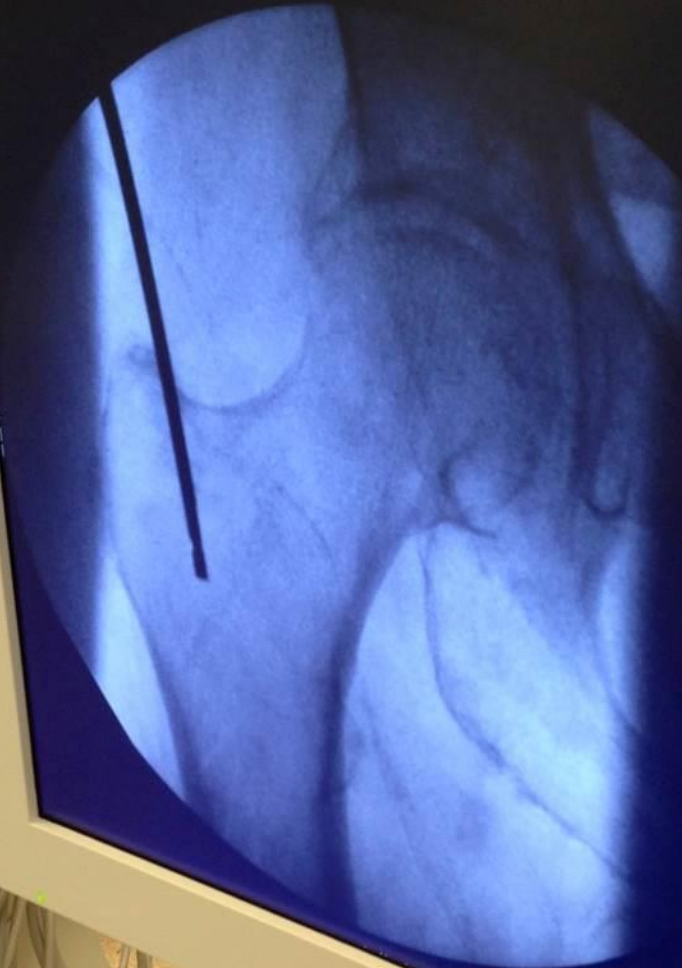

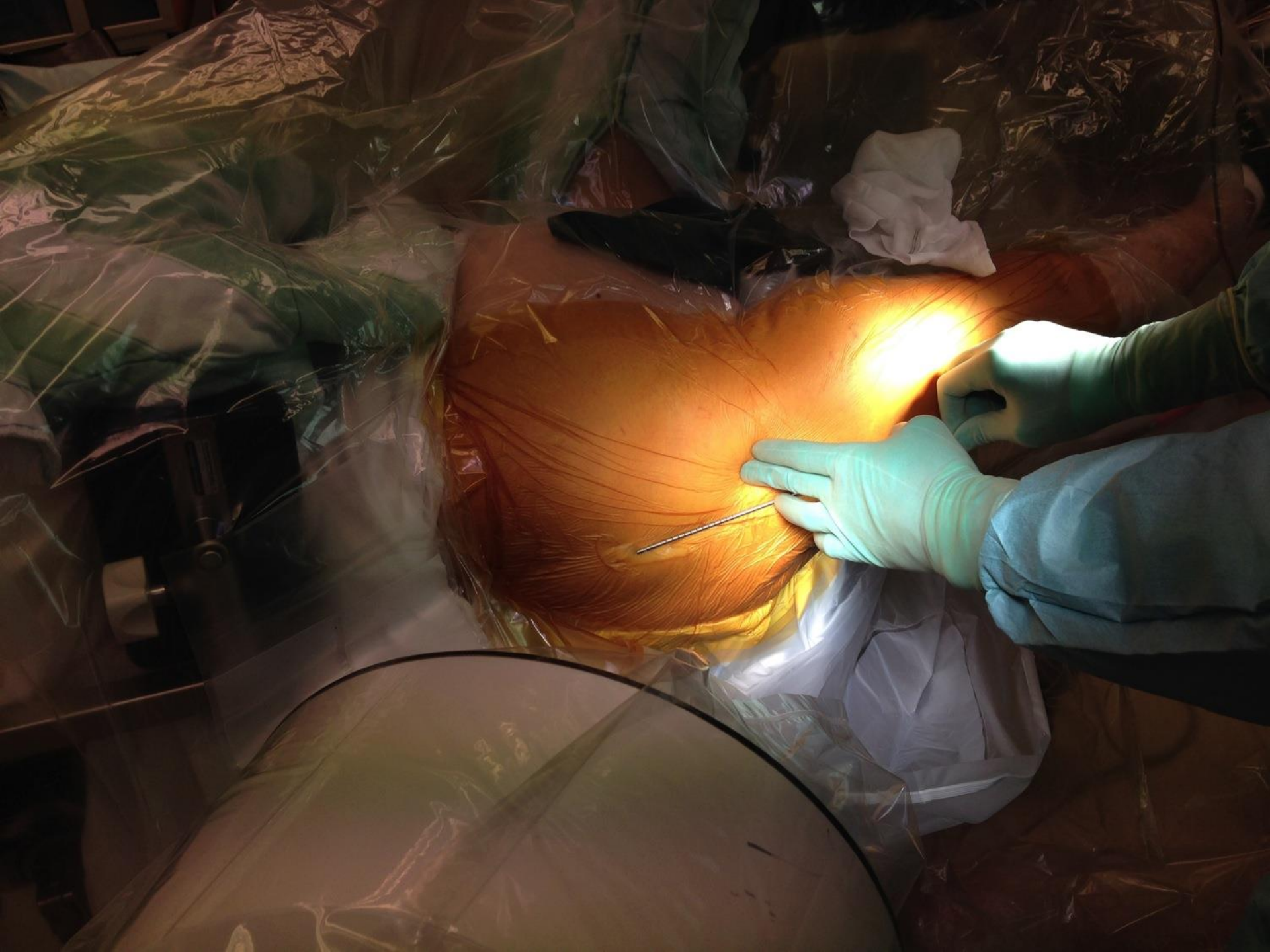

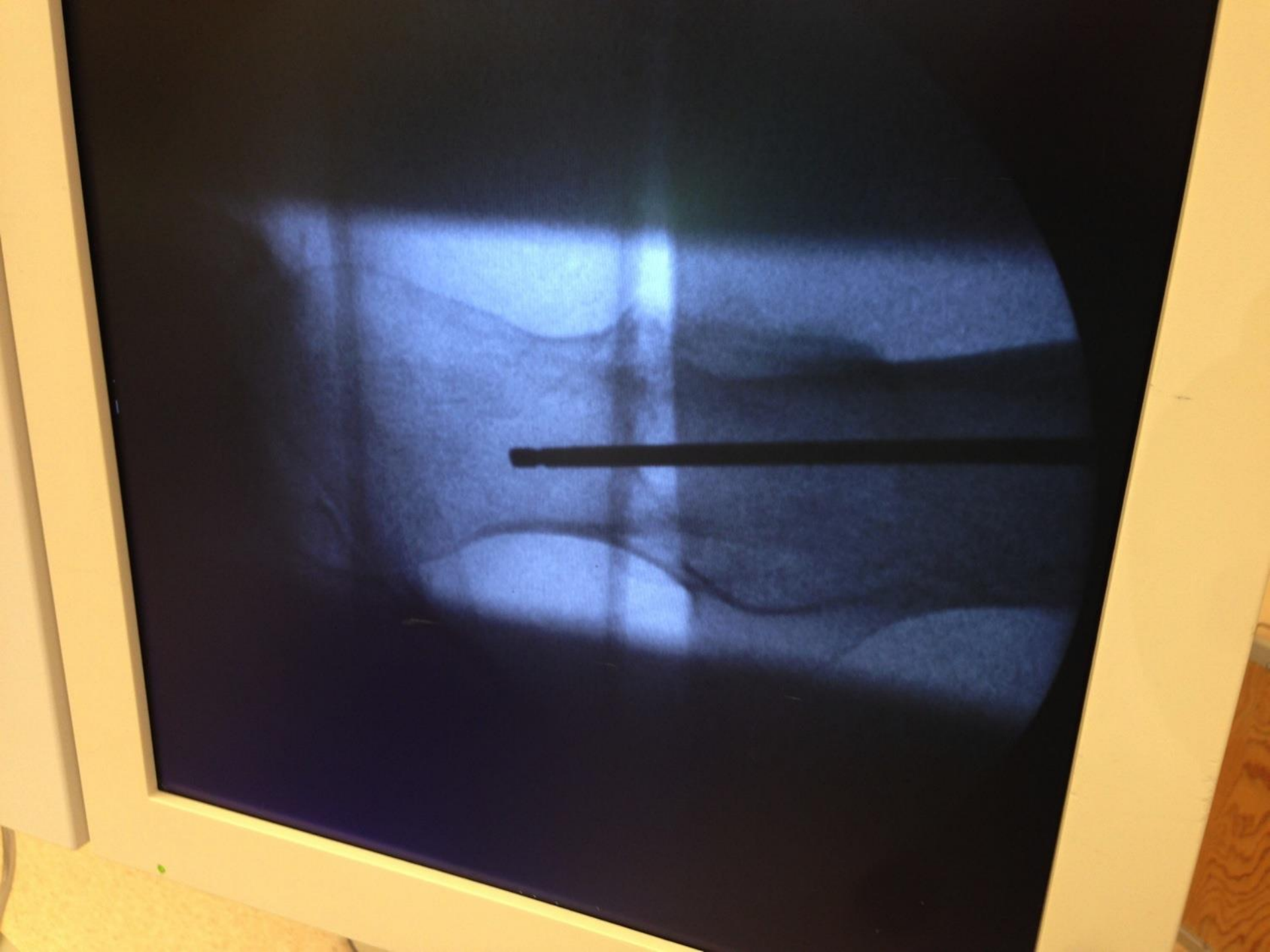

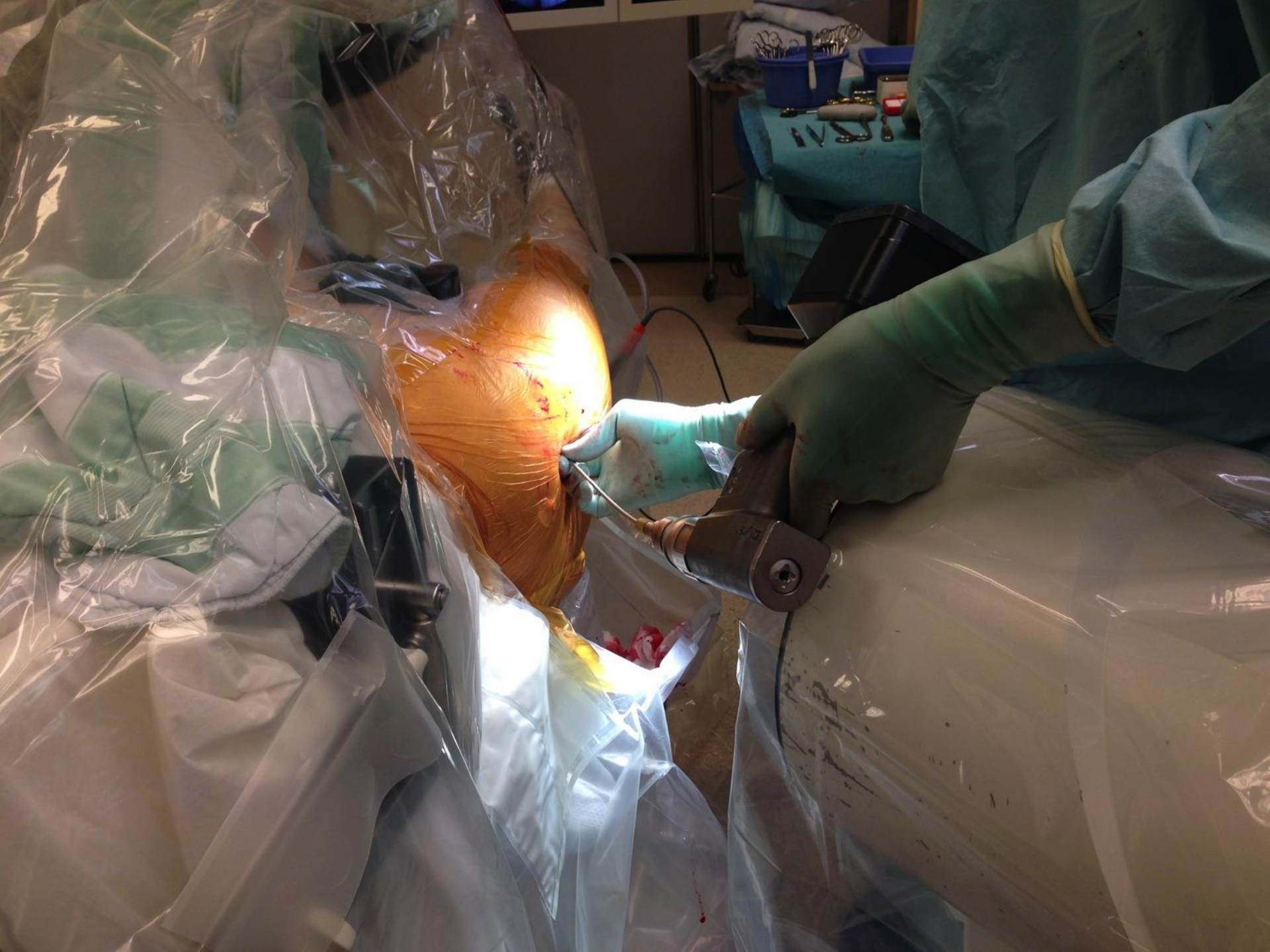

OLÓRIN



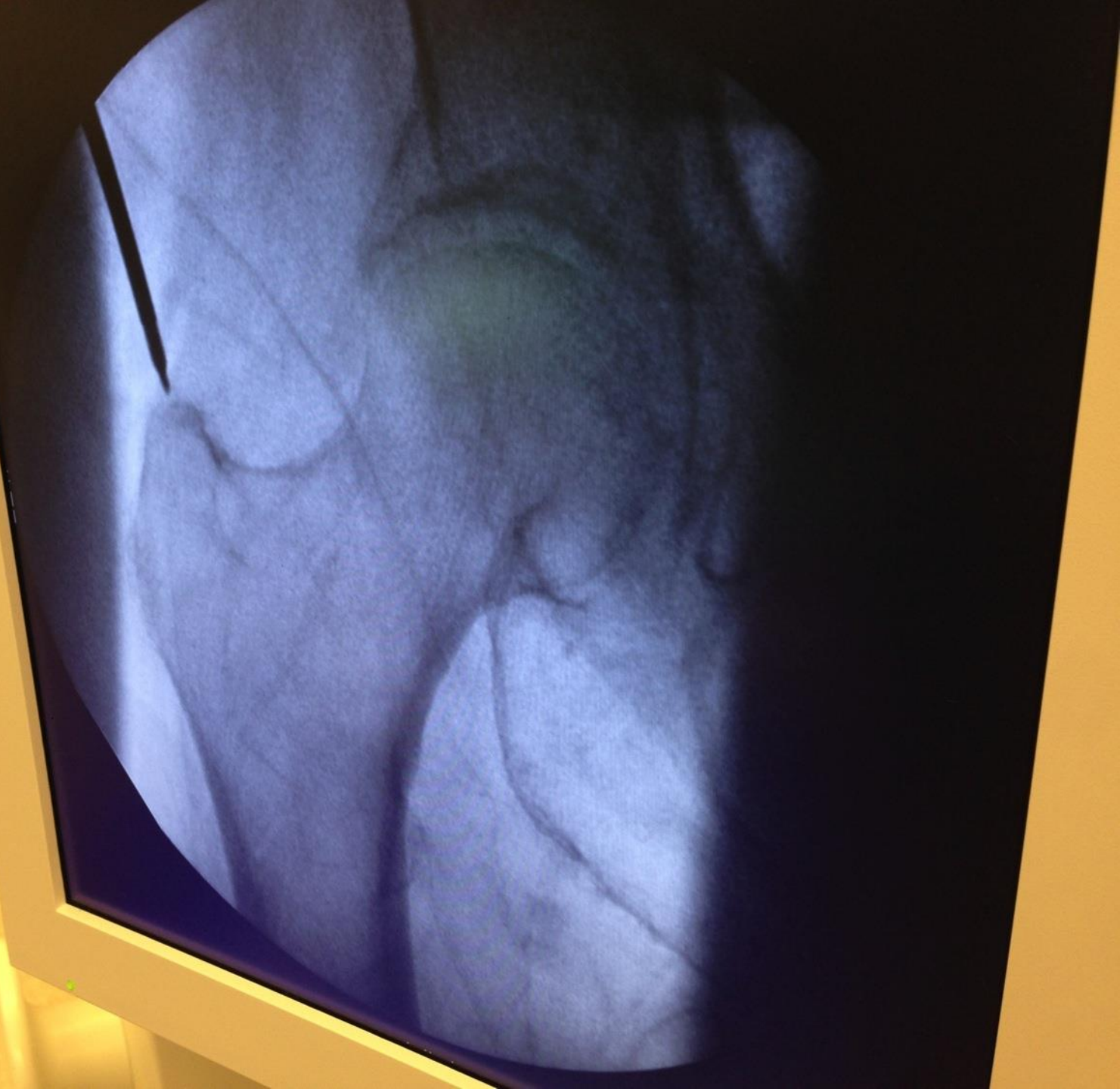

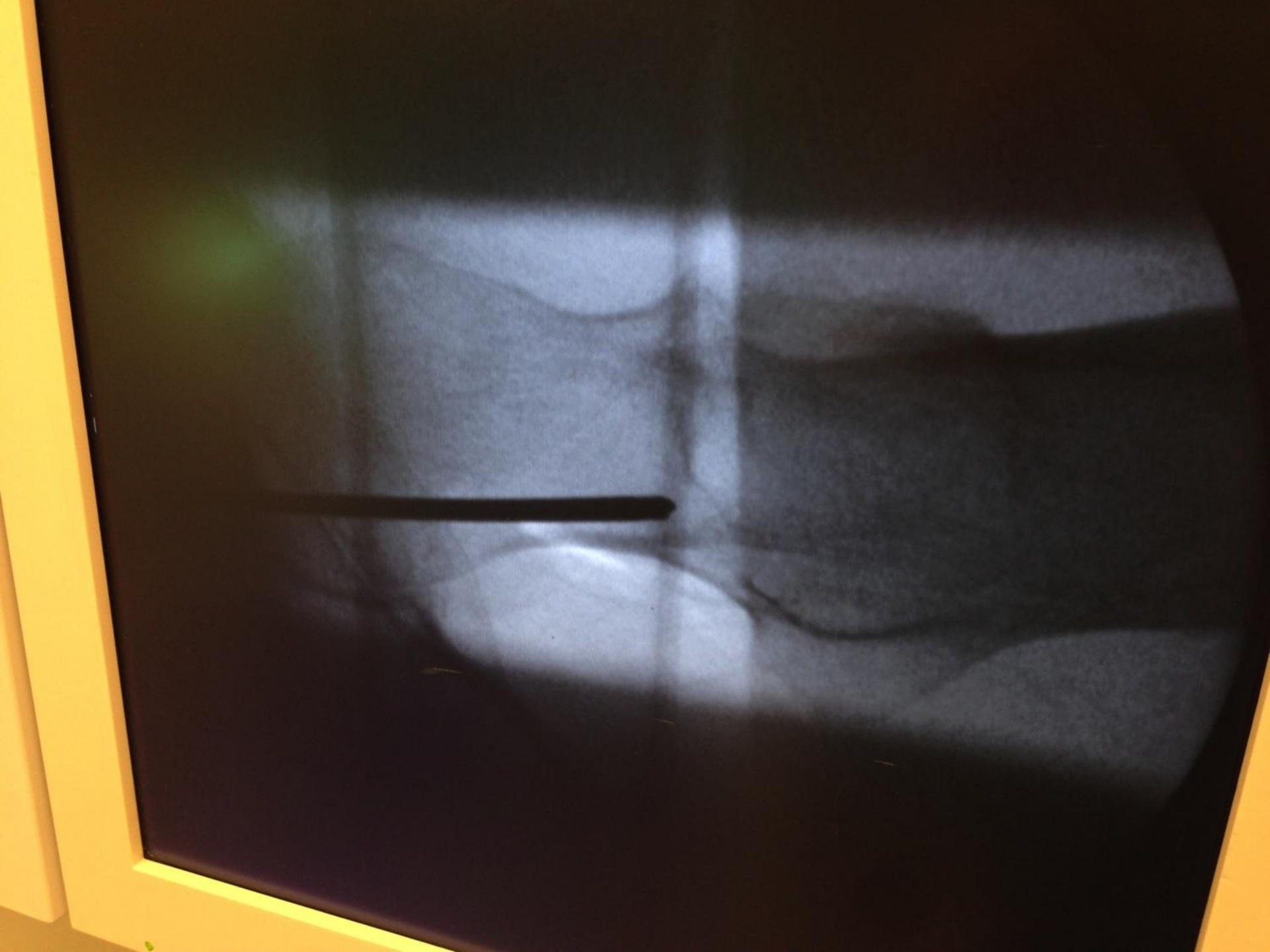

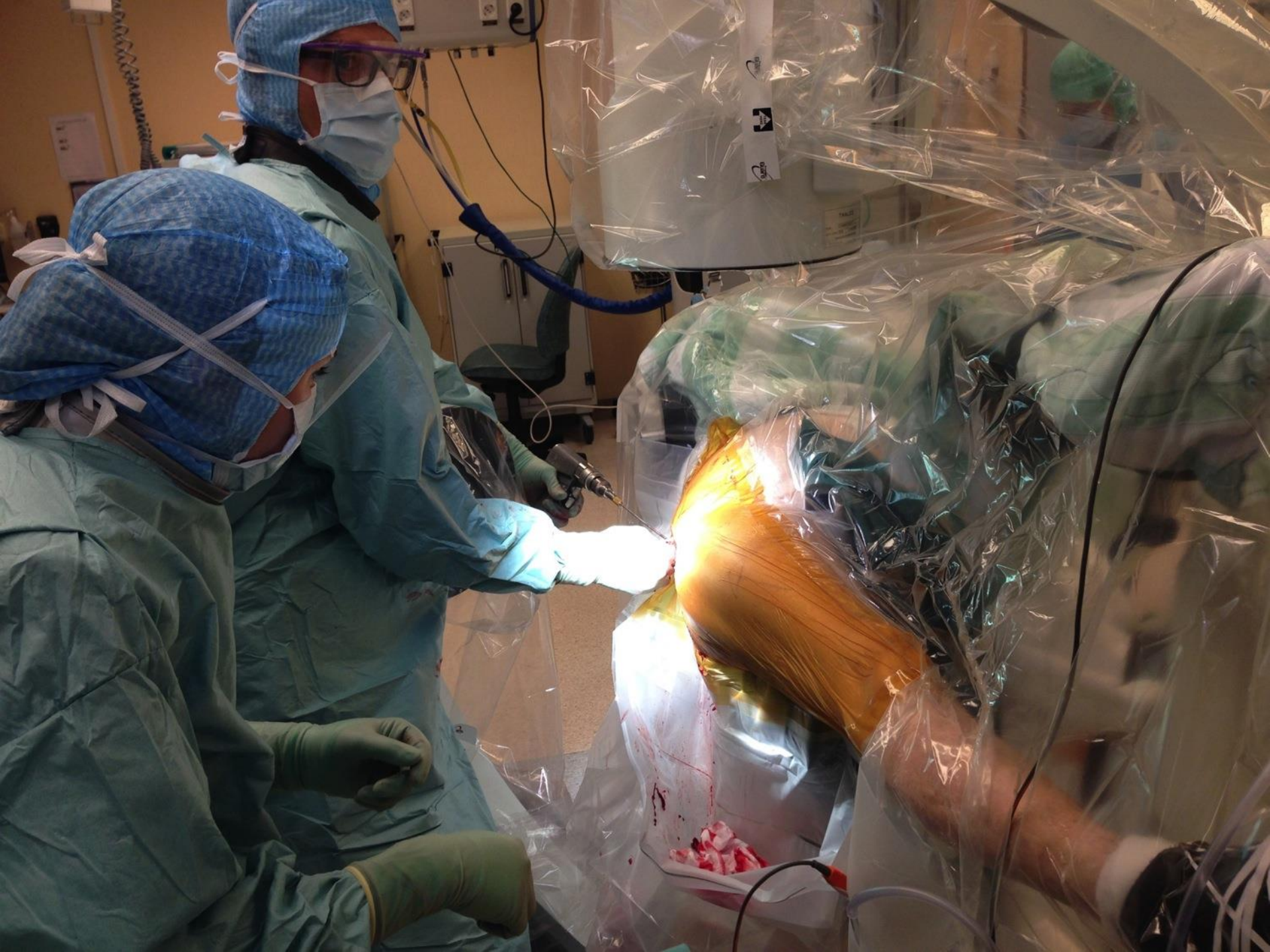

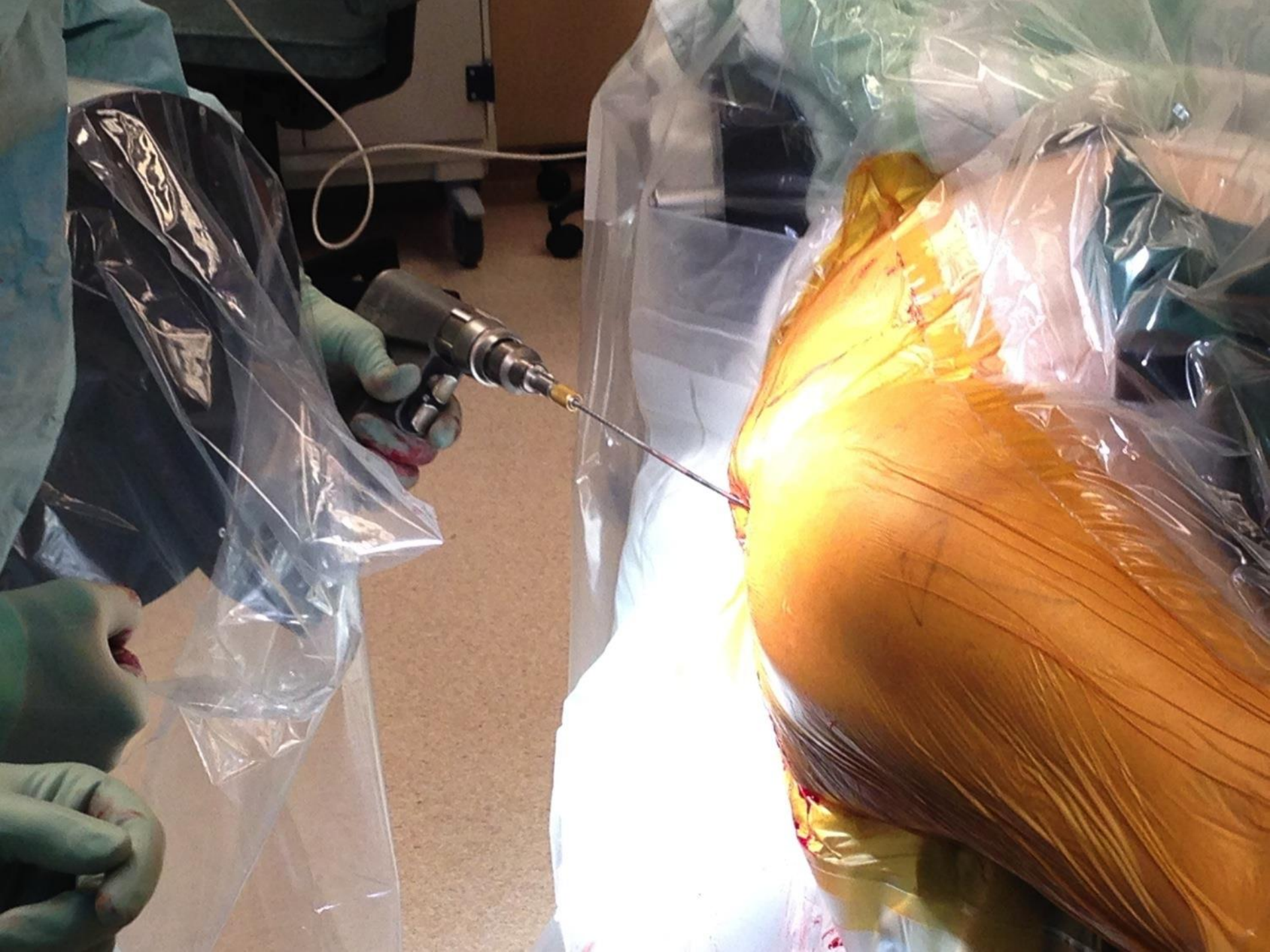

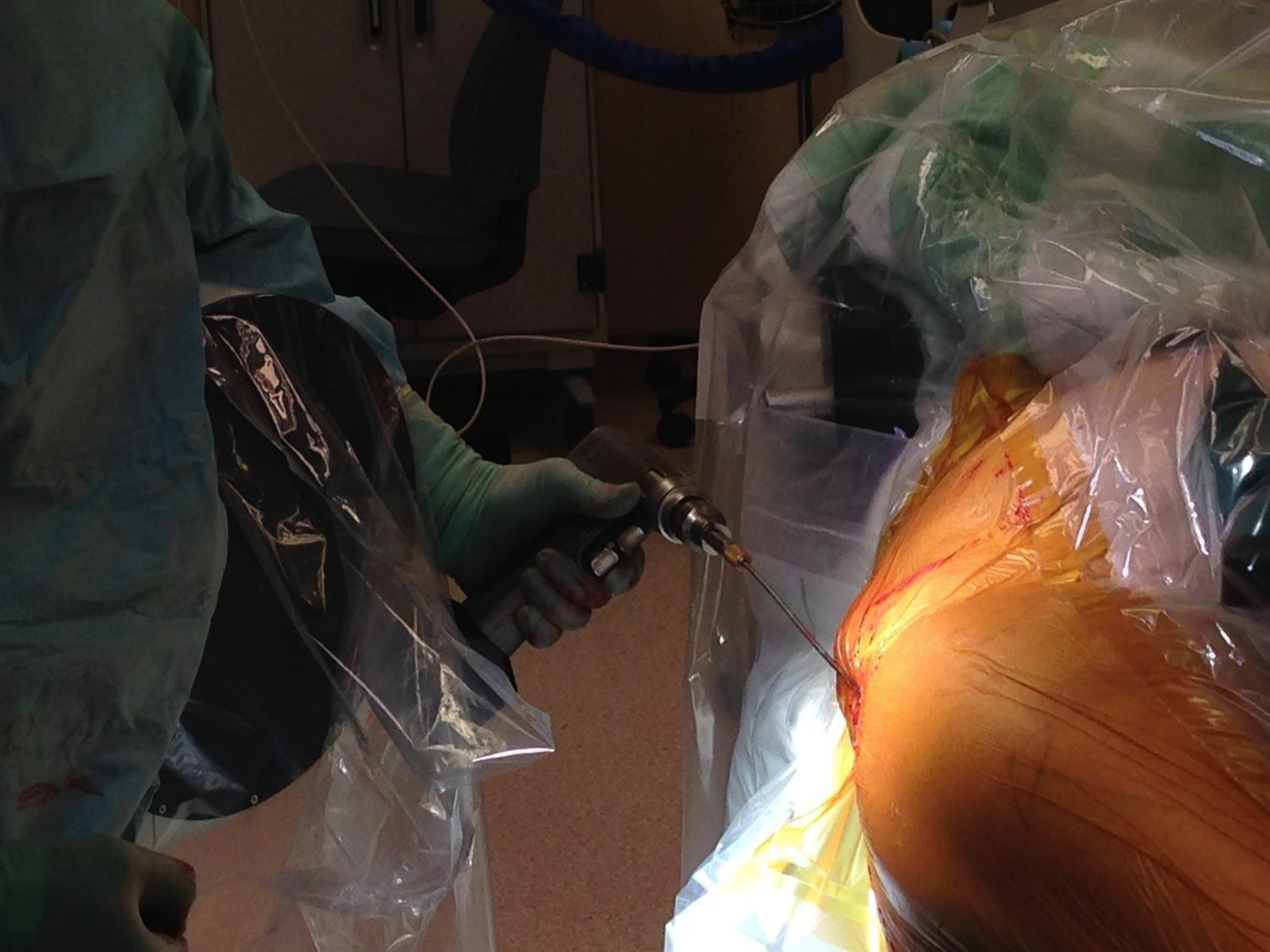

OLÓRIN

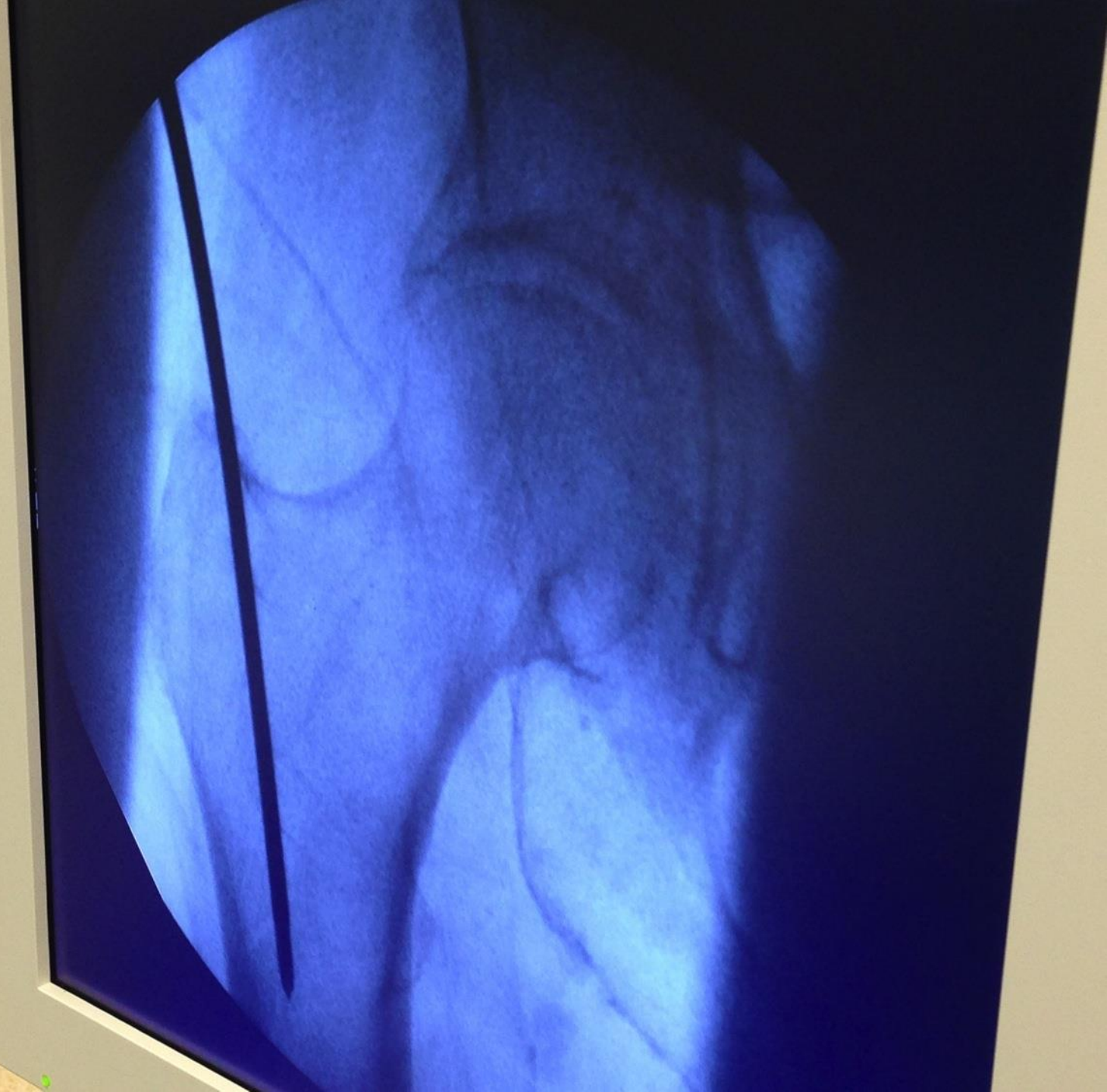

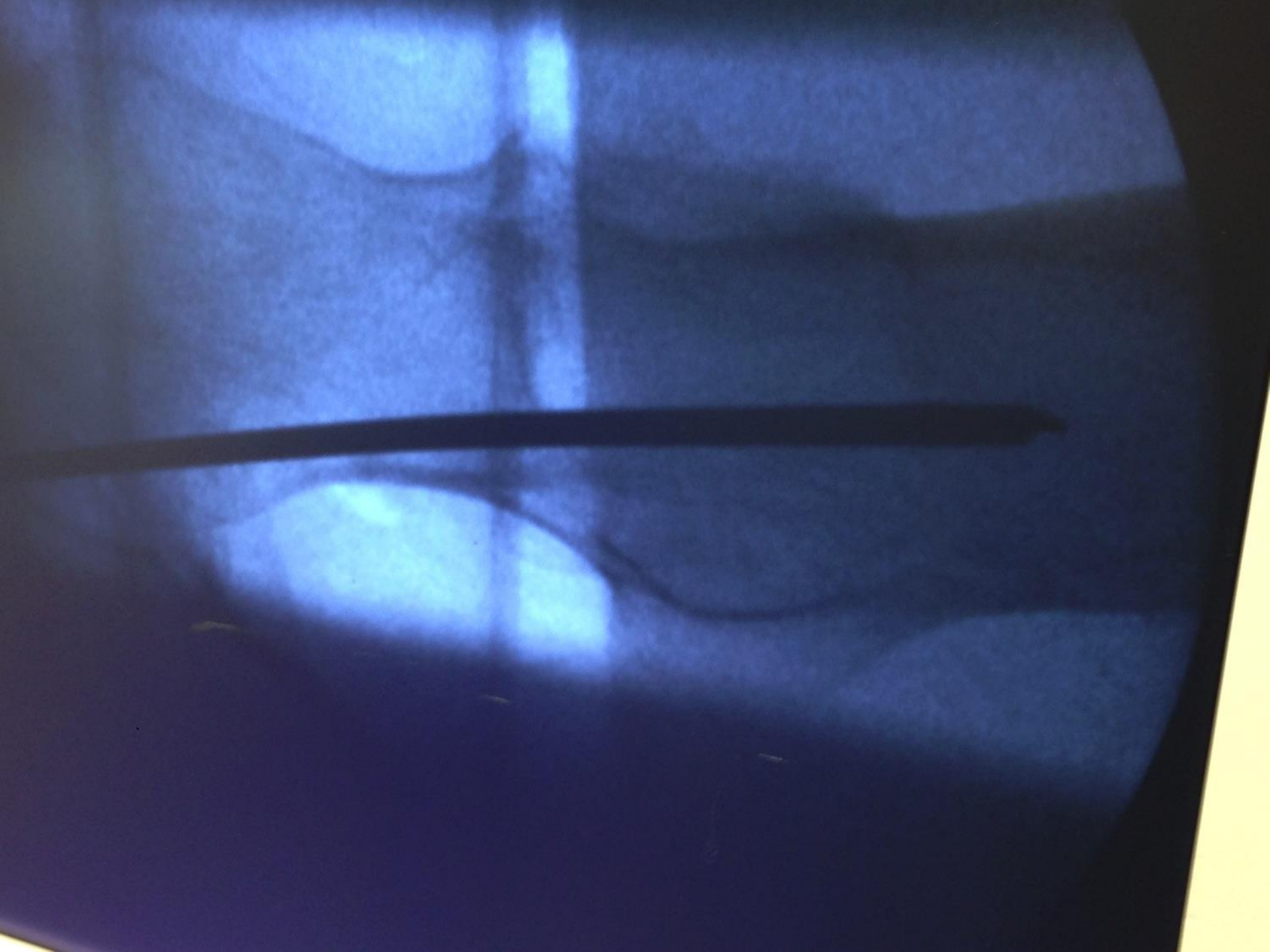

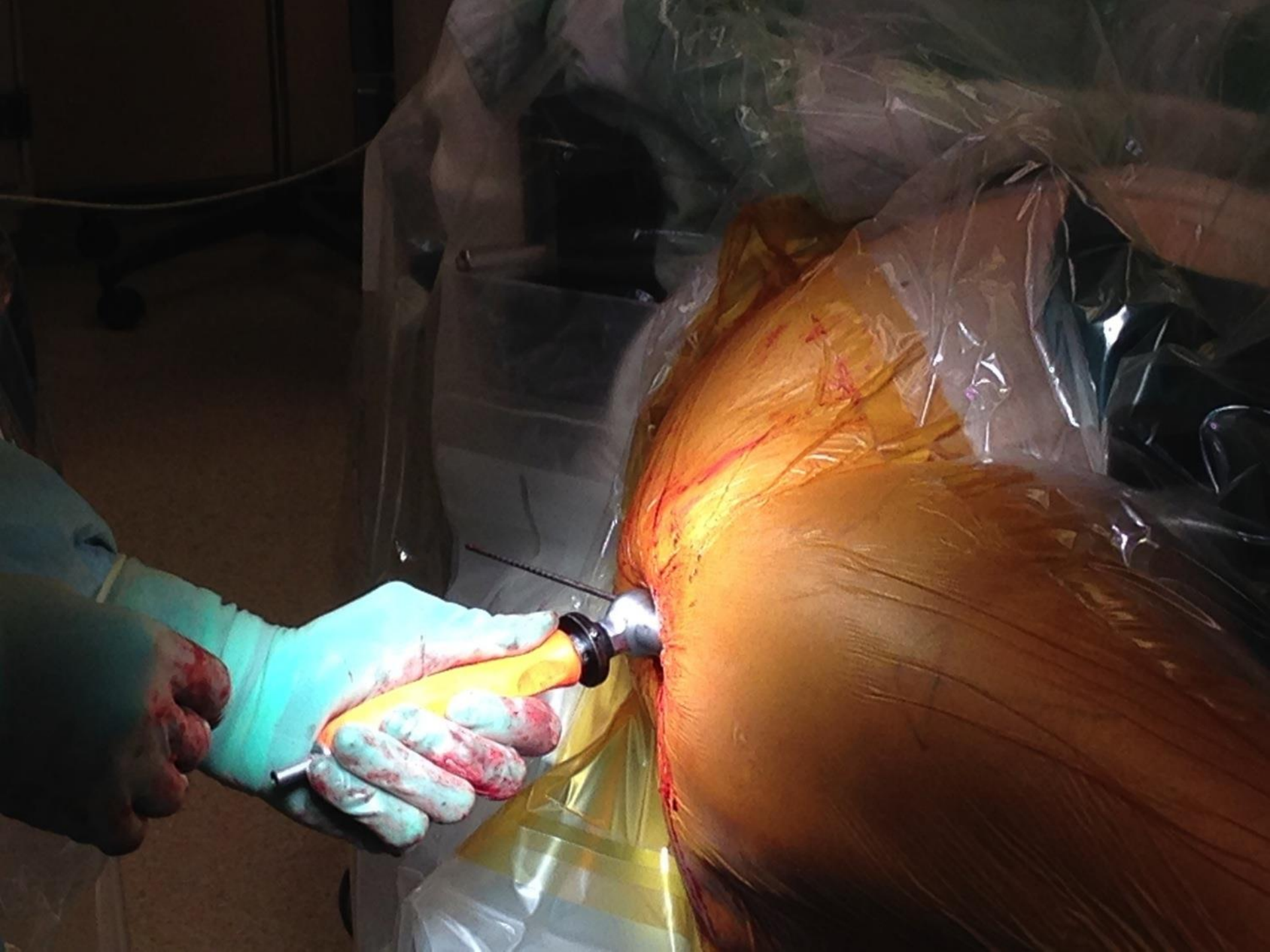

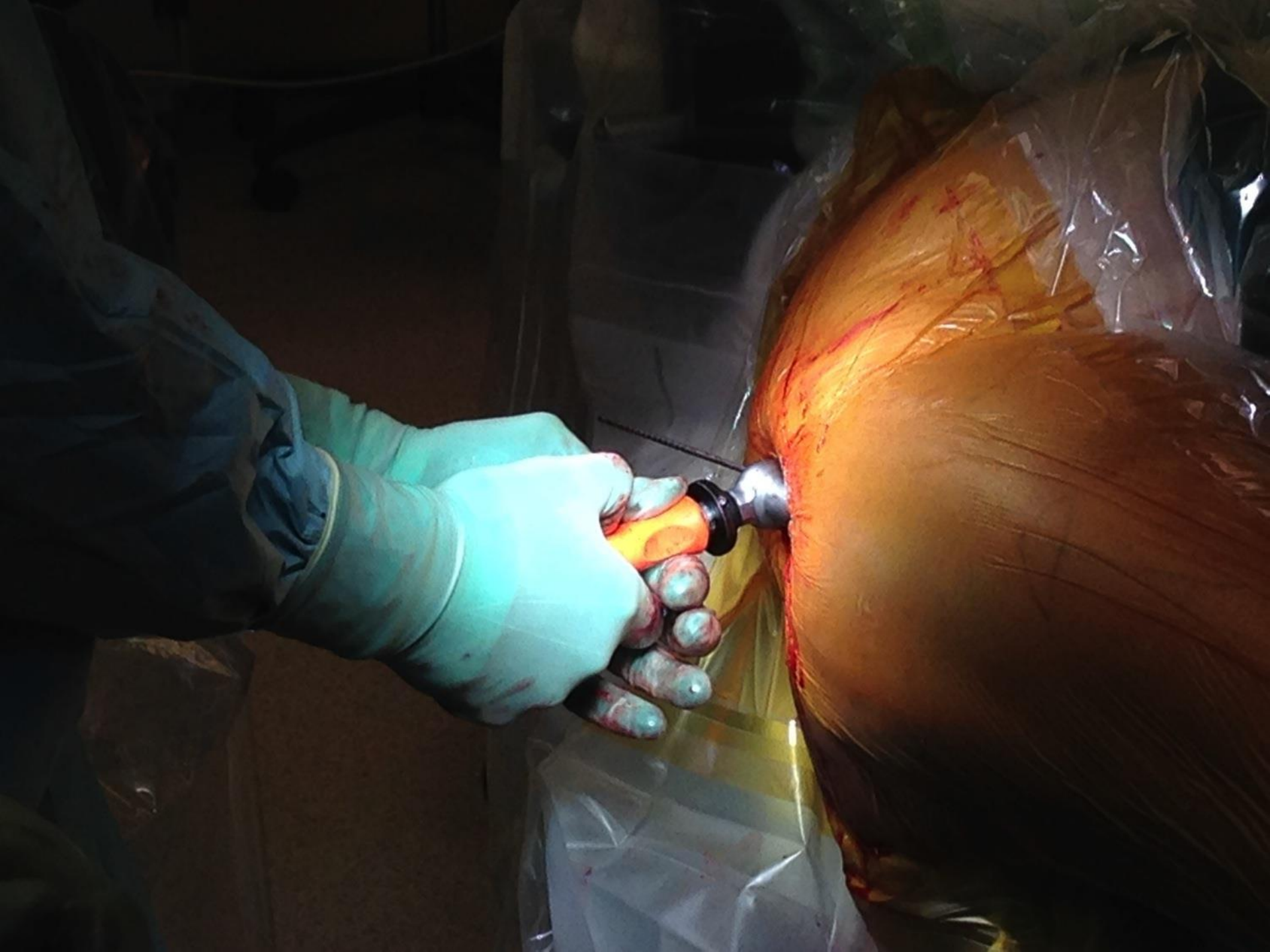

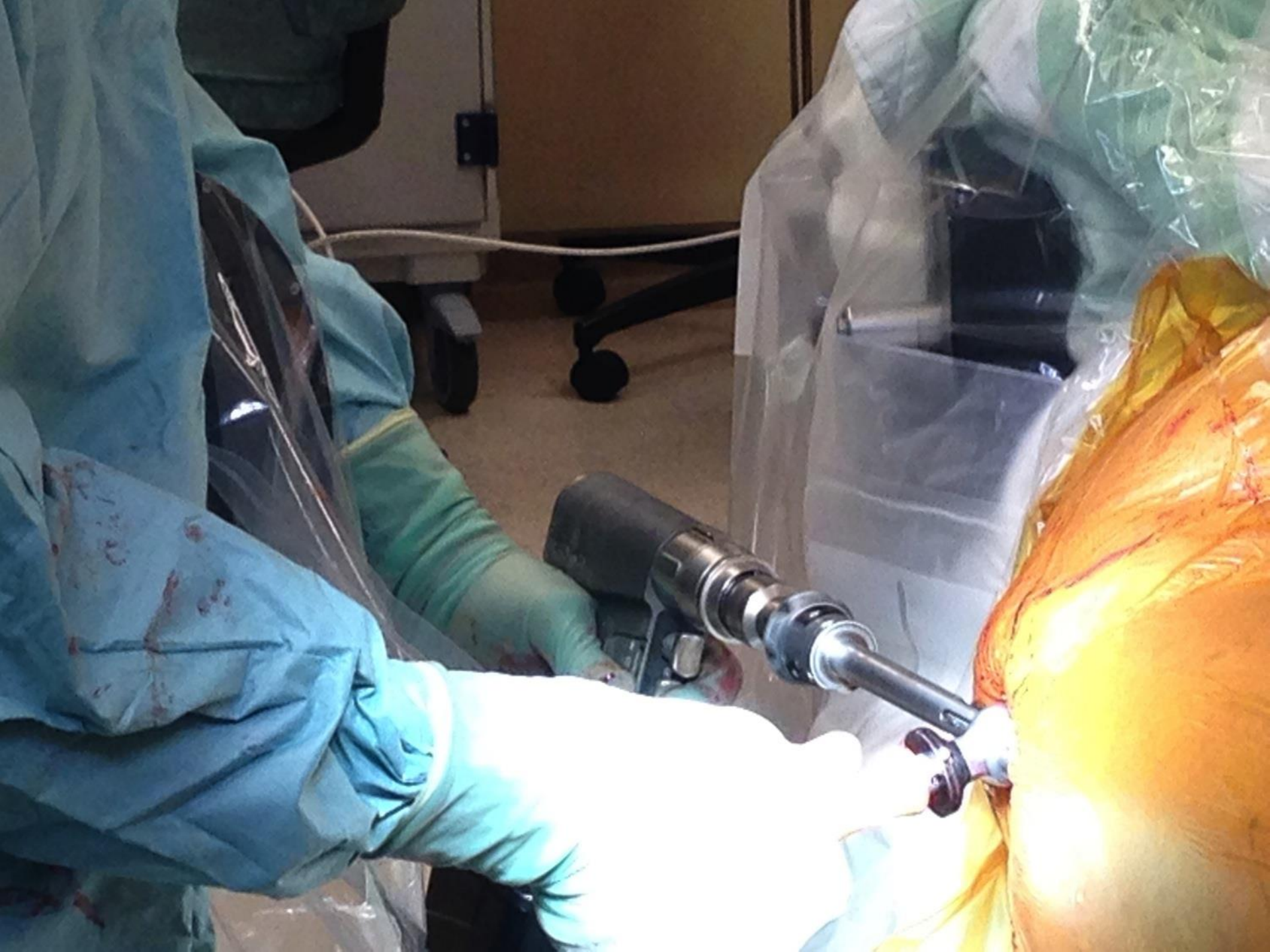

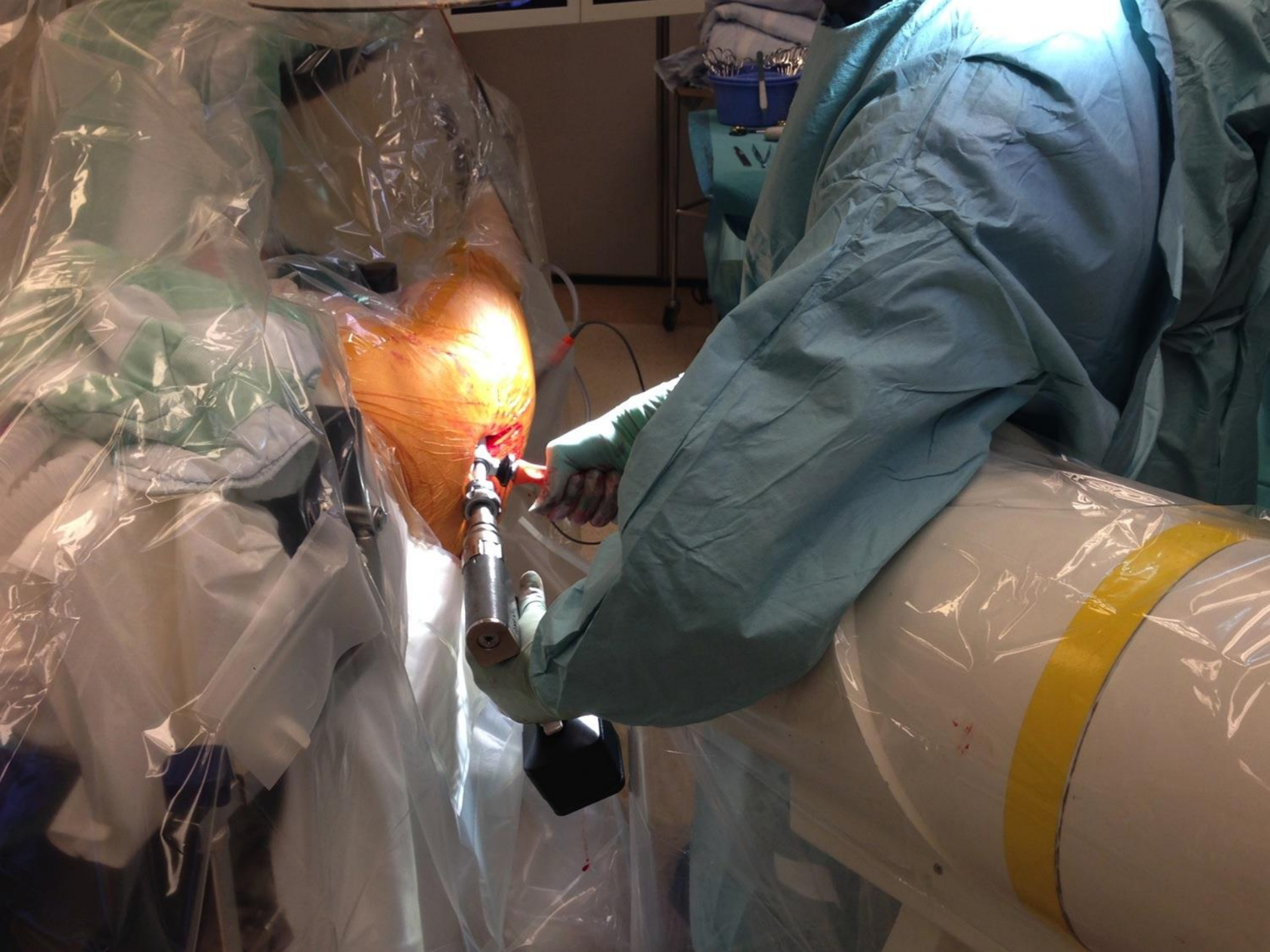

OLÓRIN

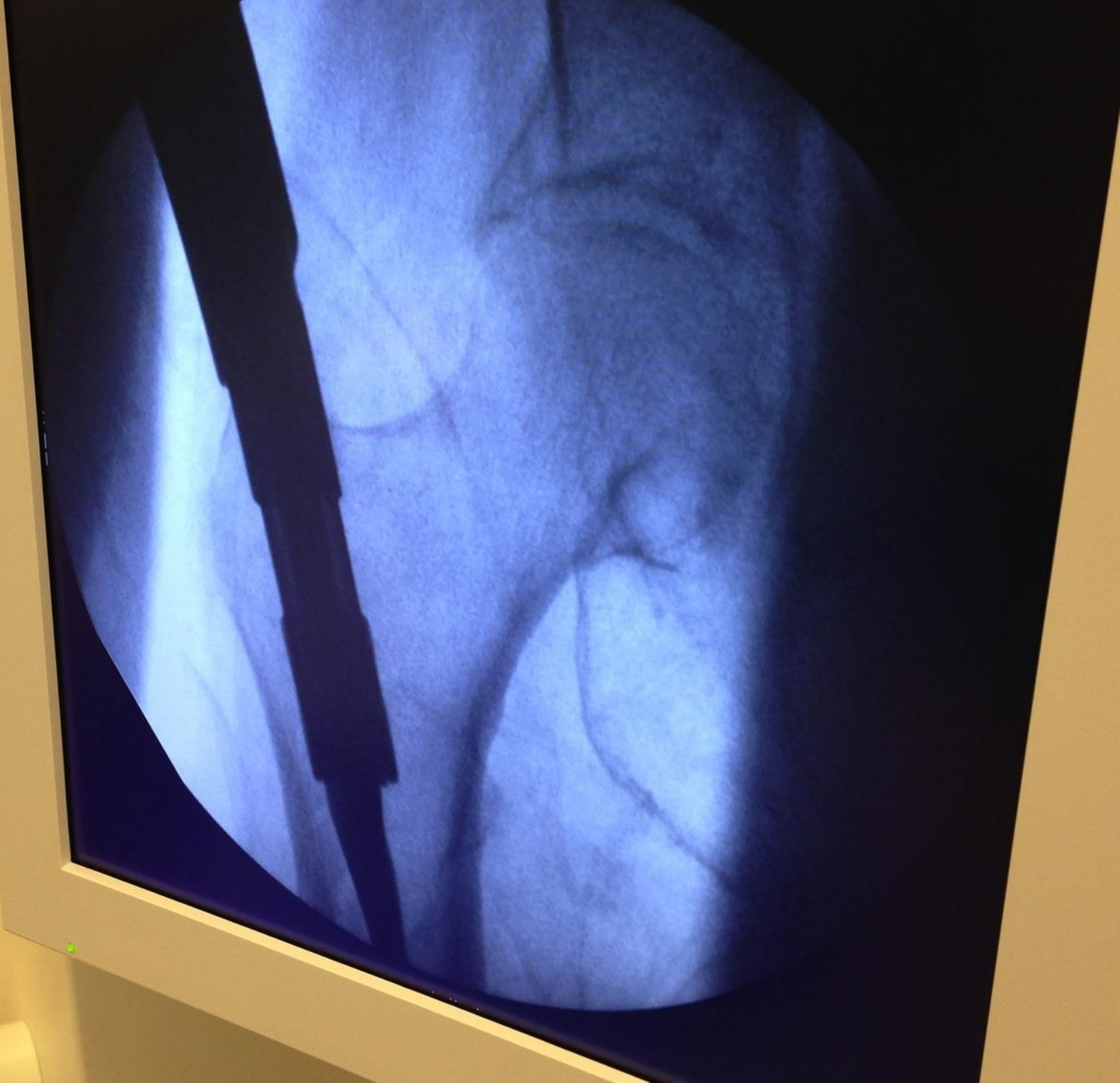

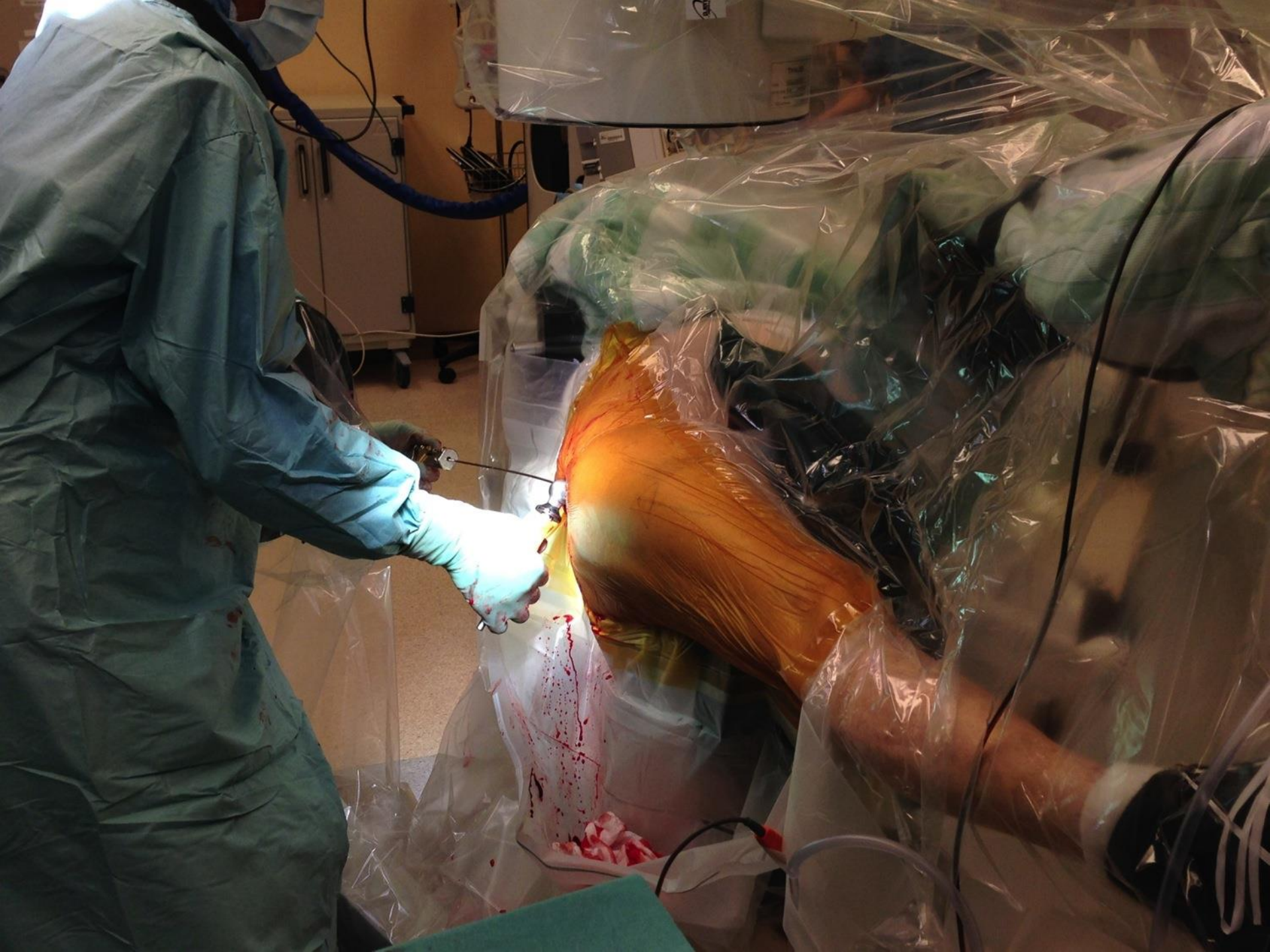

01407 0102

OLÖRIN

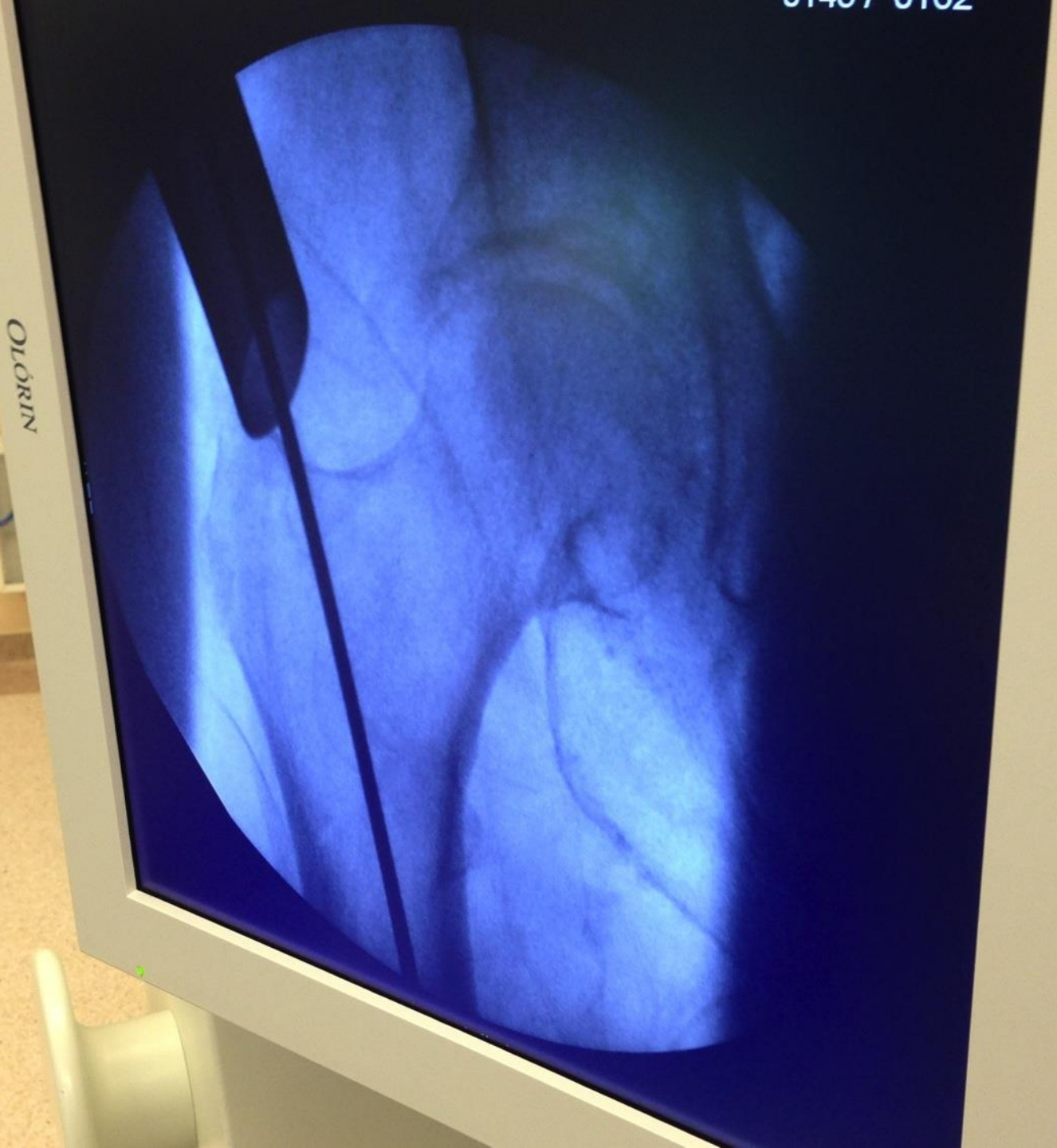

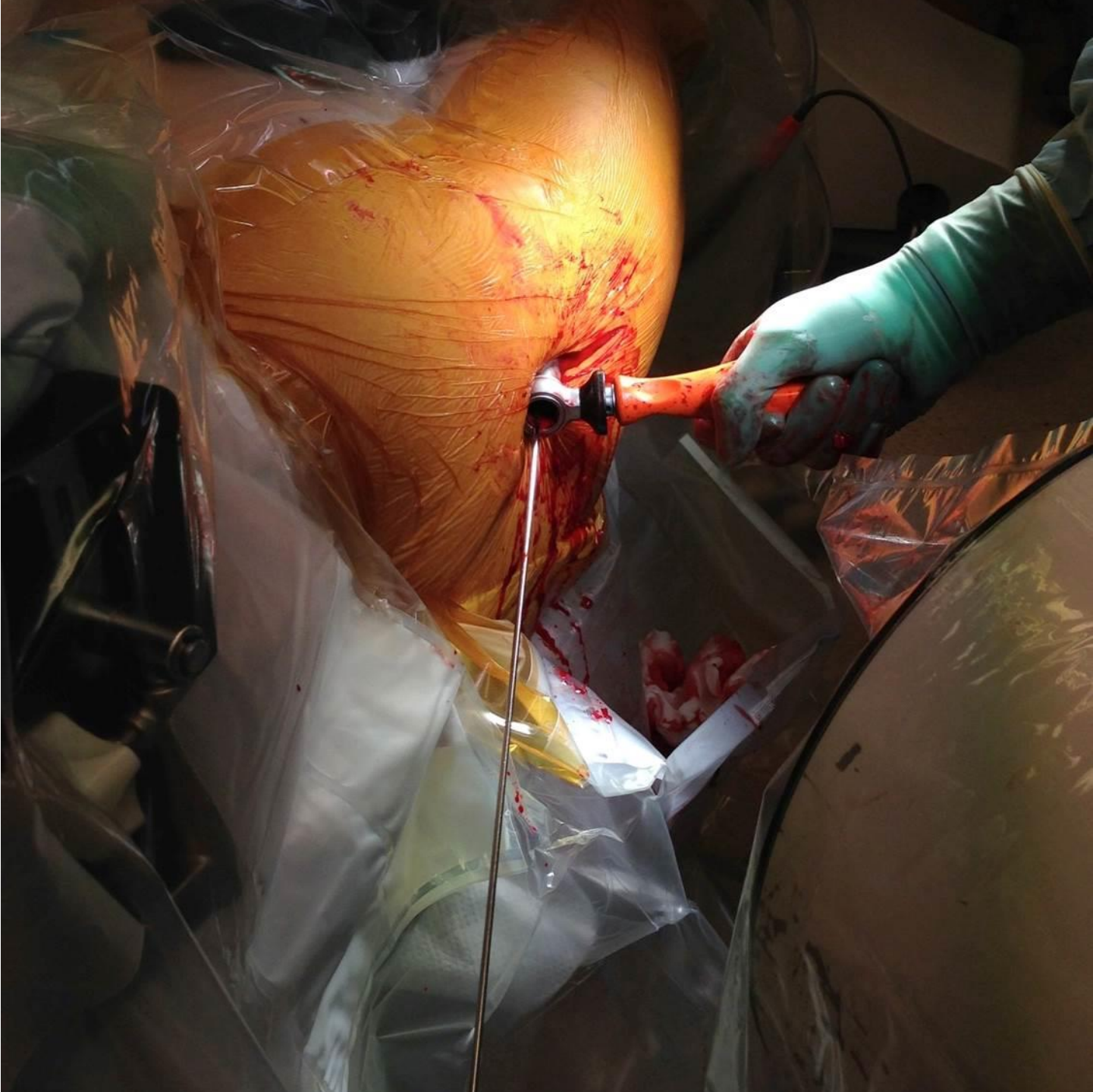

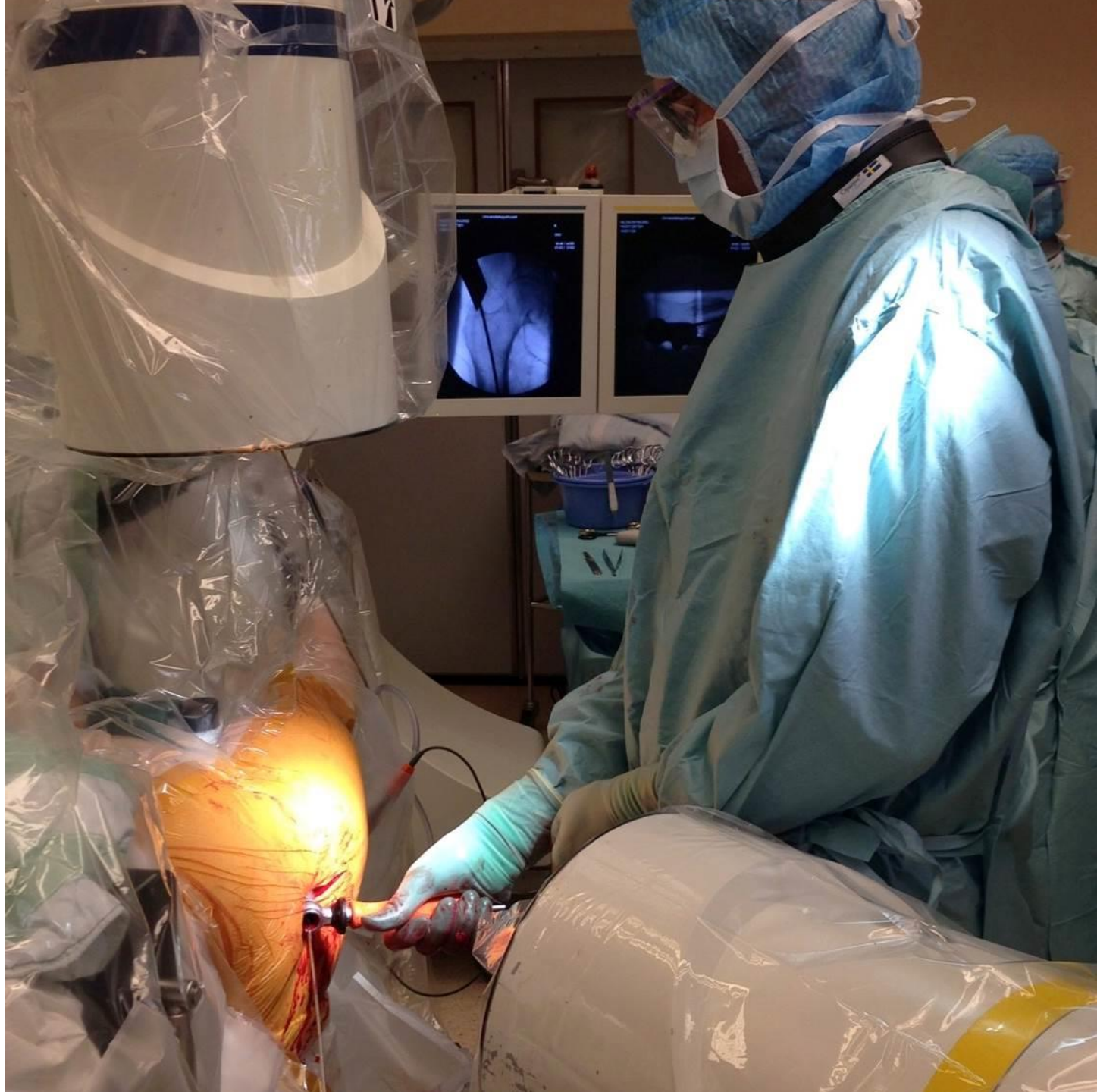

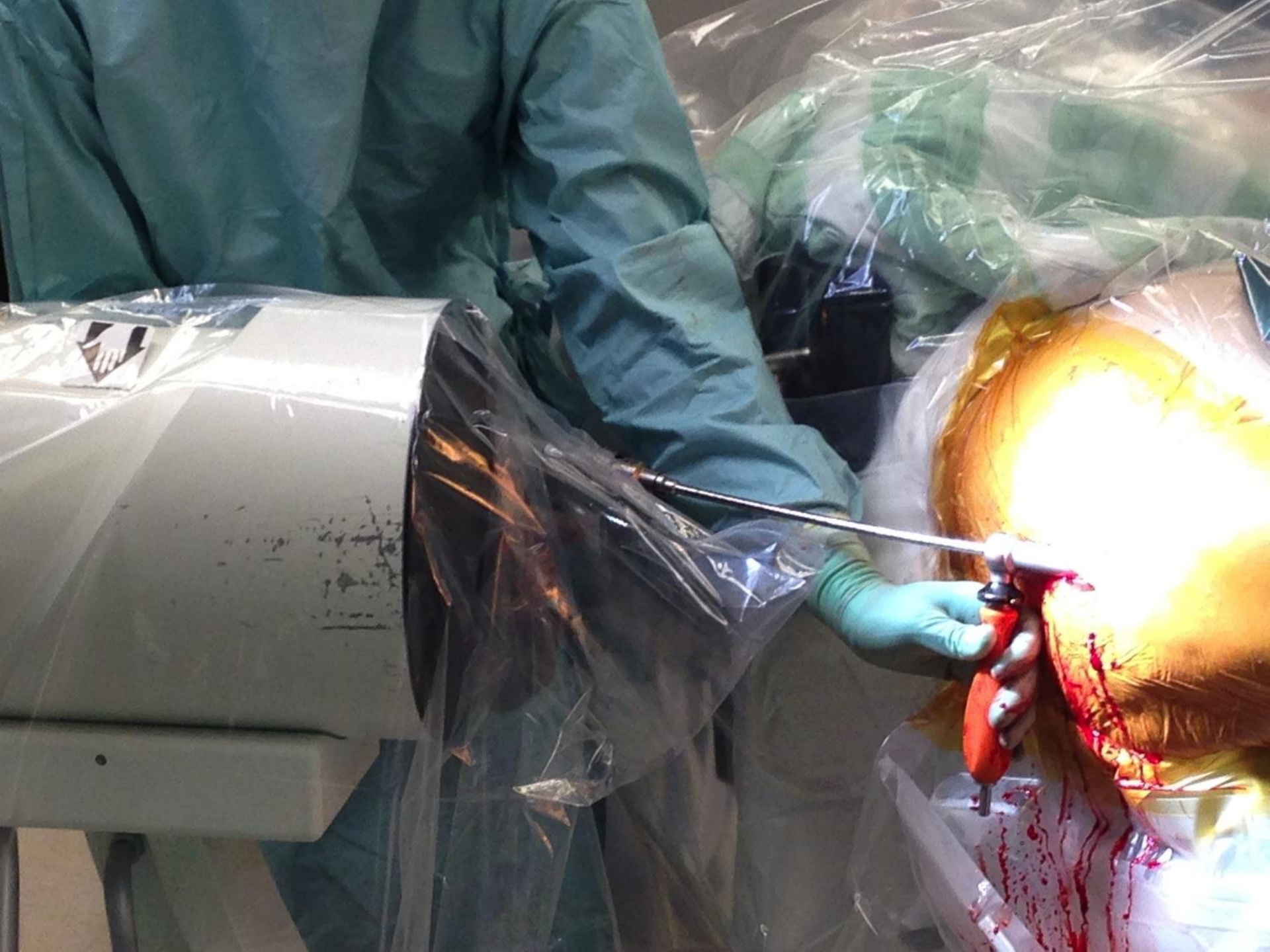

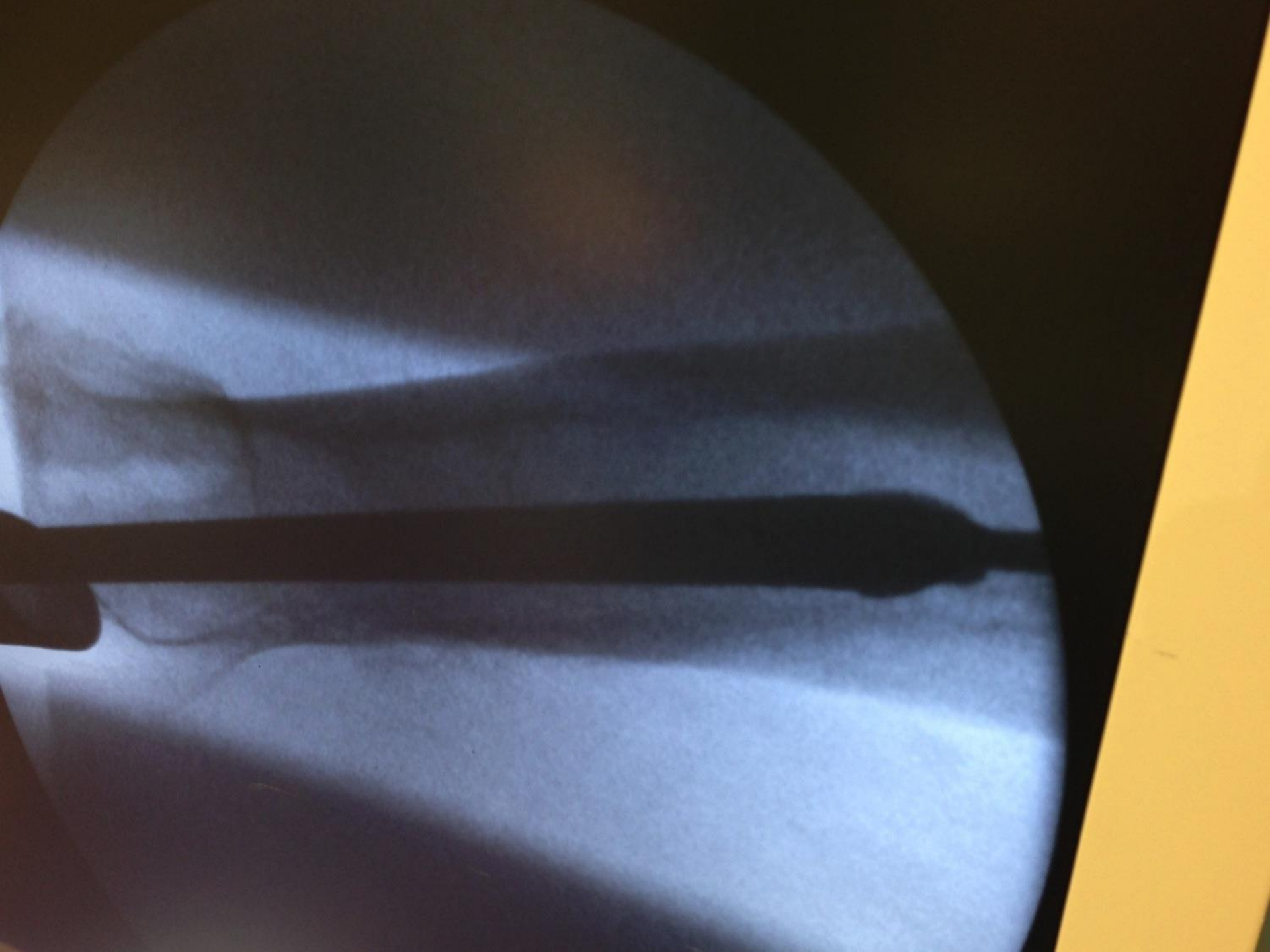

OLÓRIN







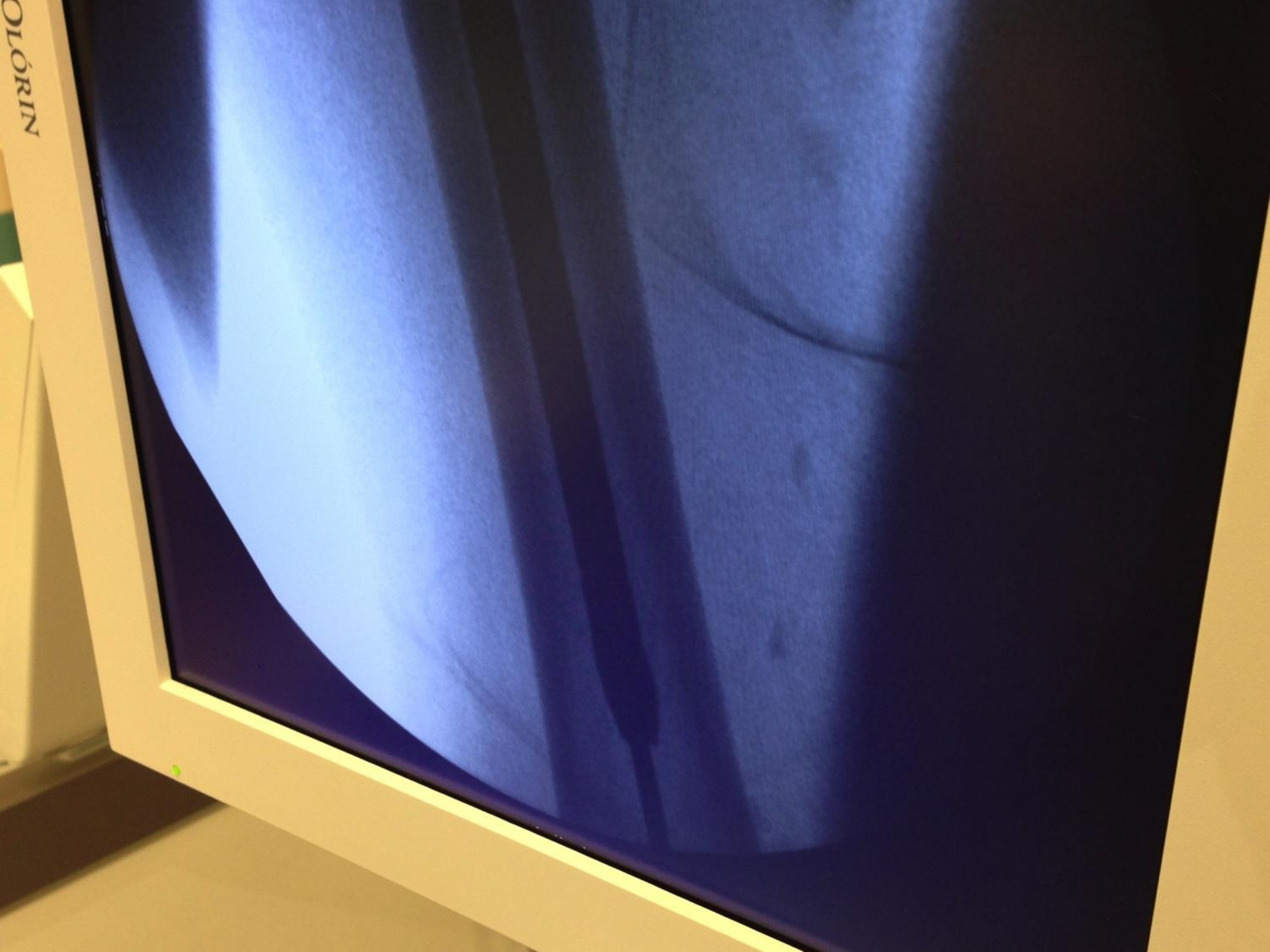

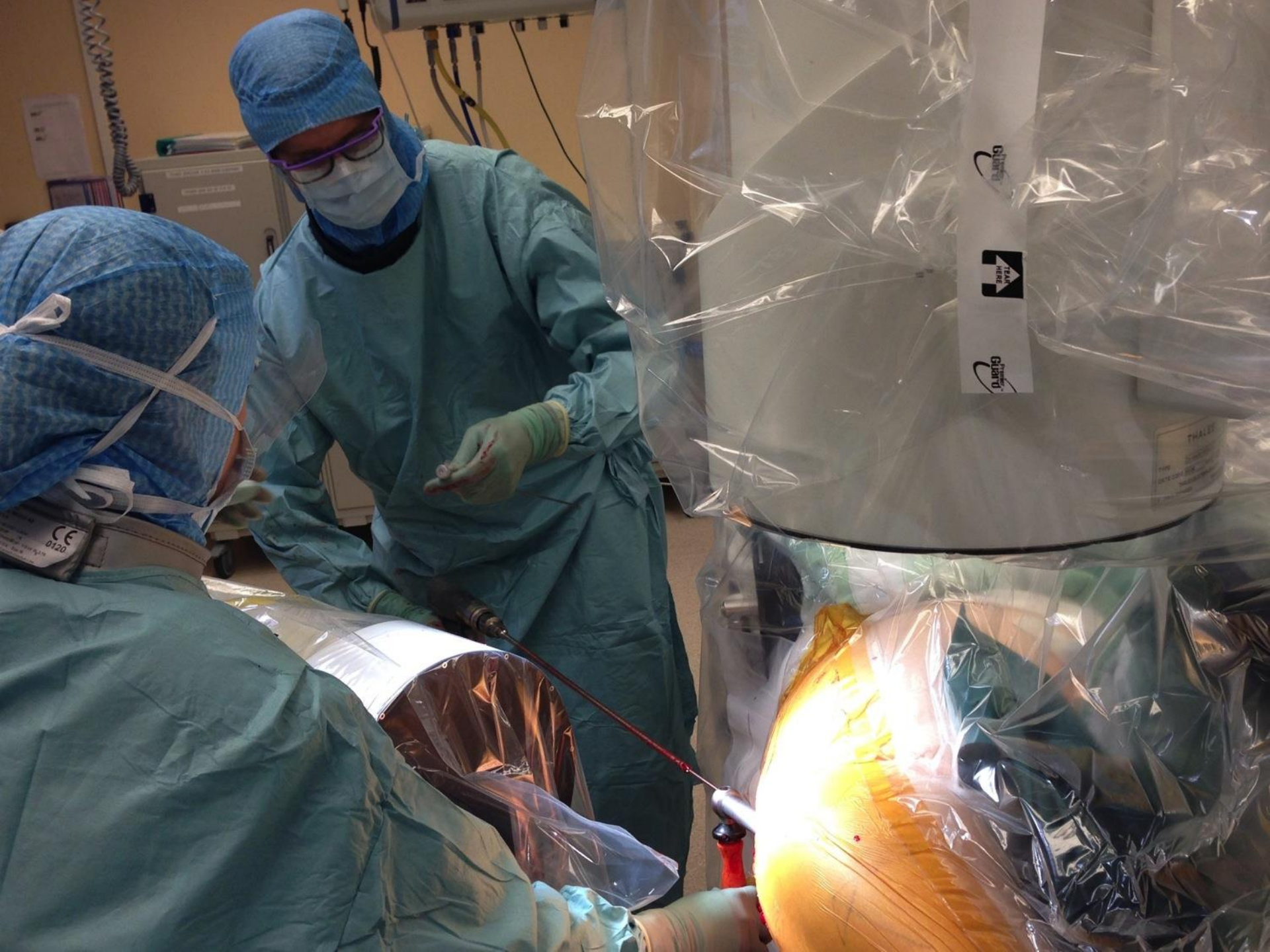

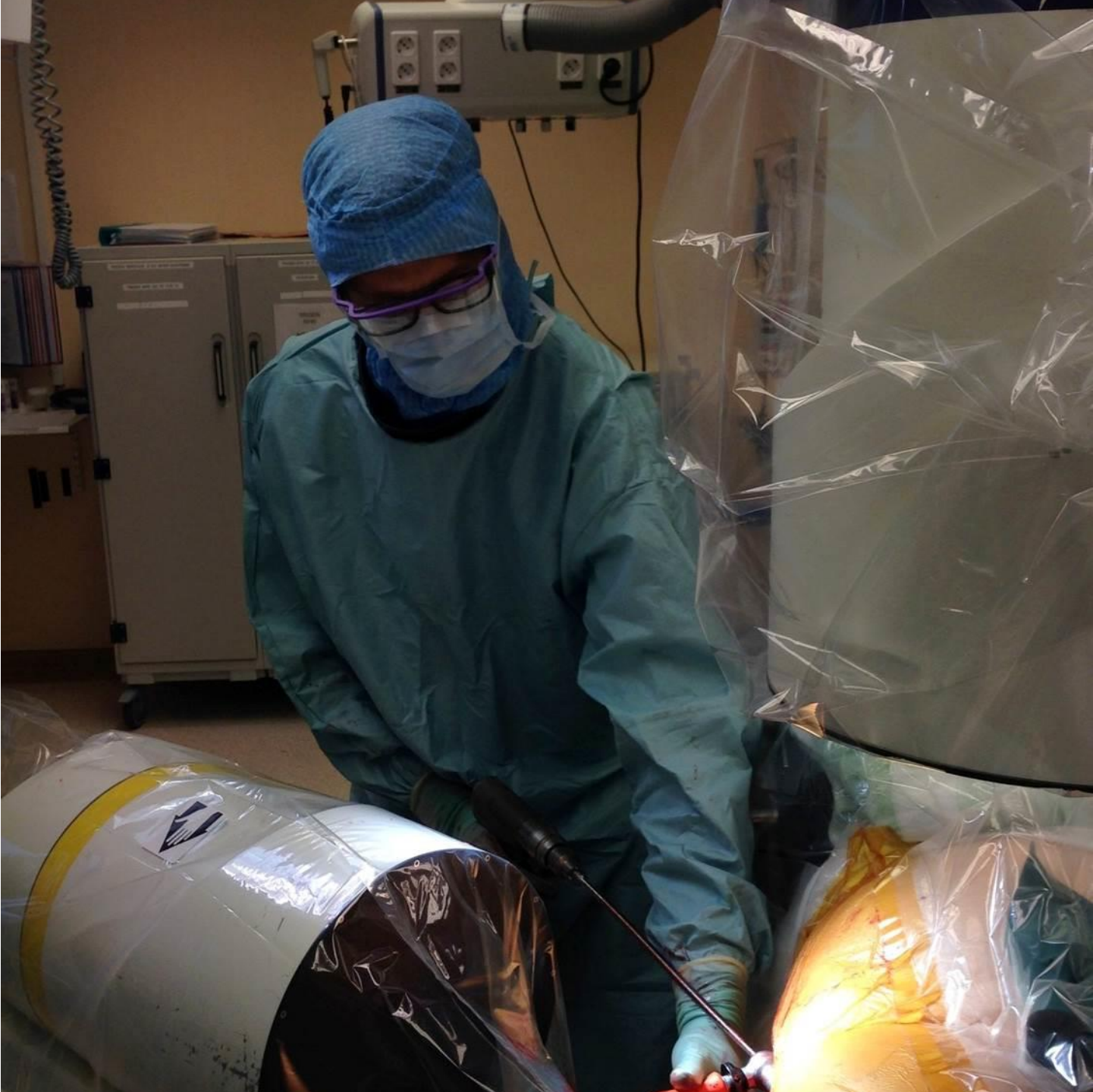

anar™

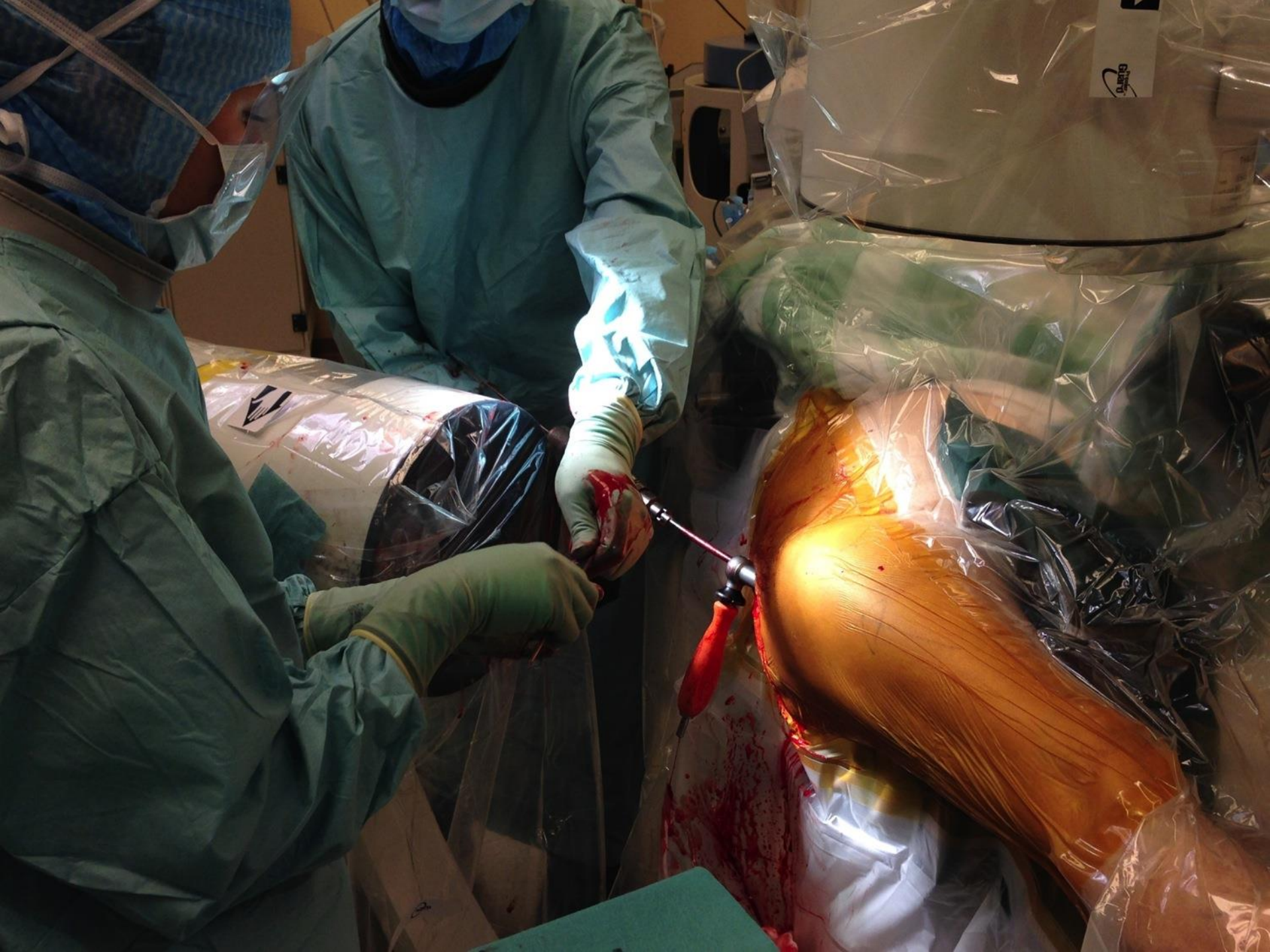

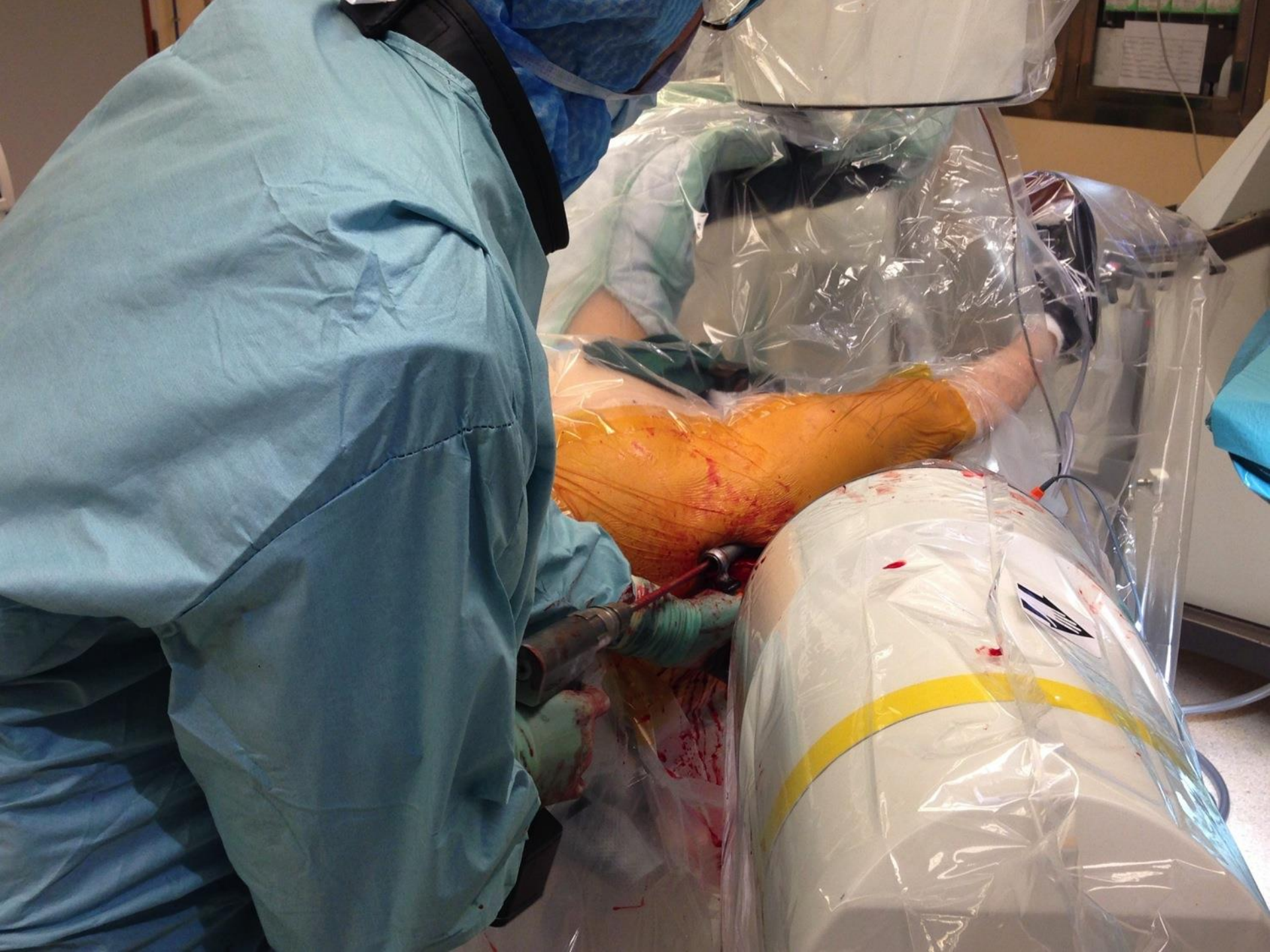

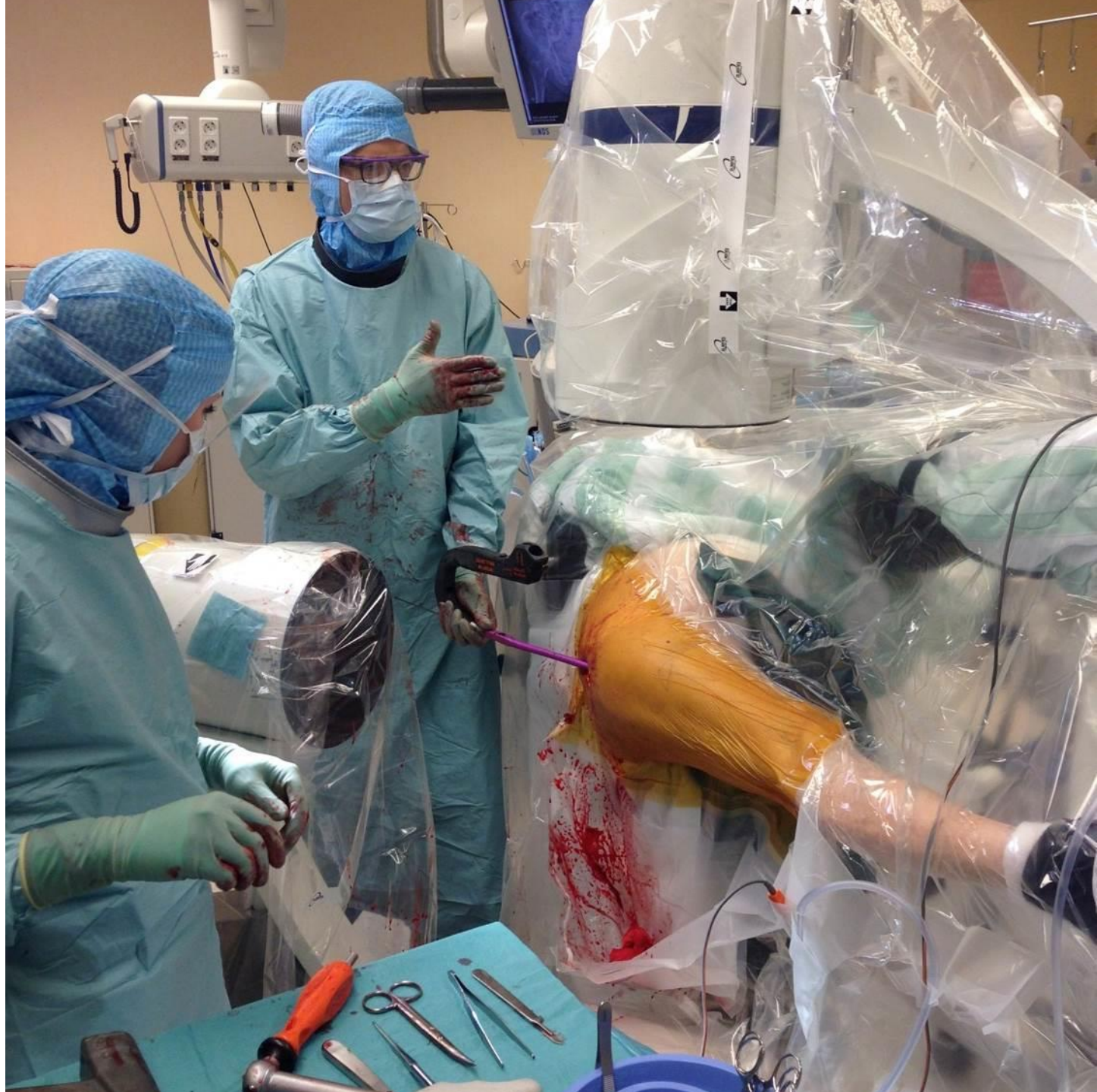

anar™









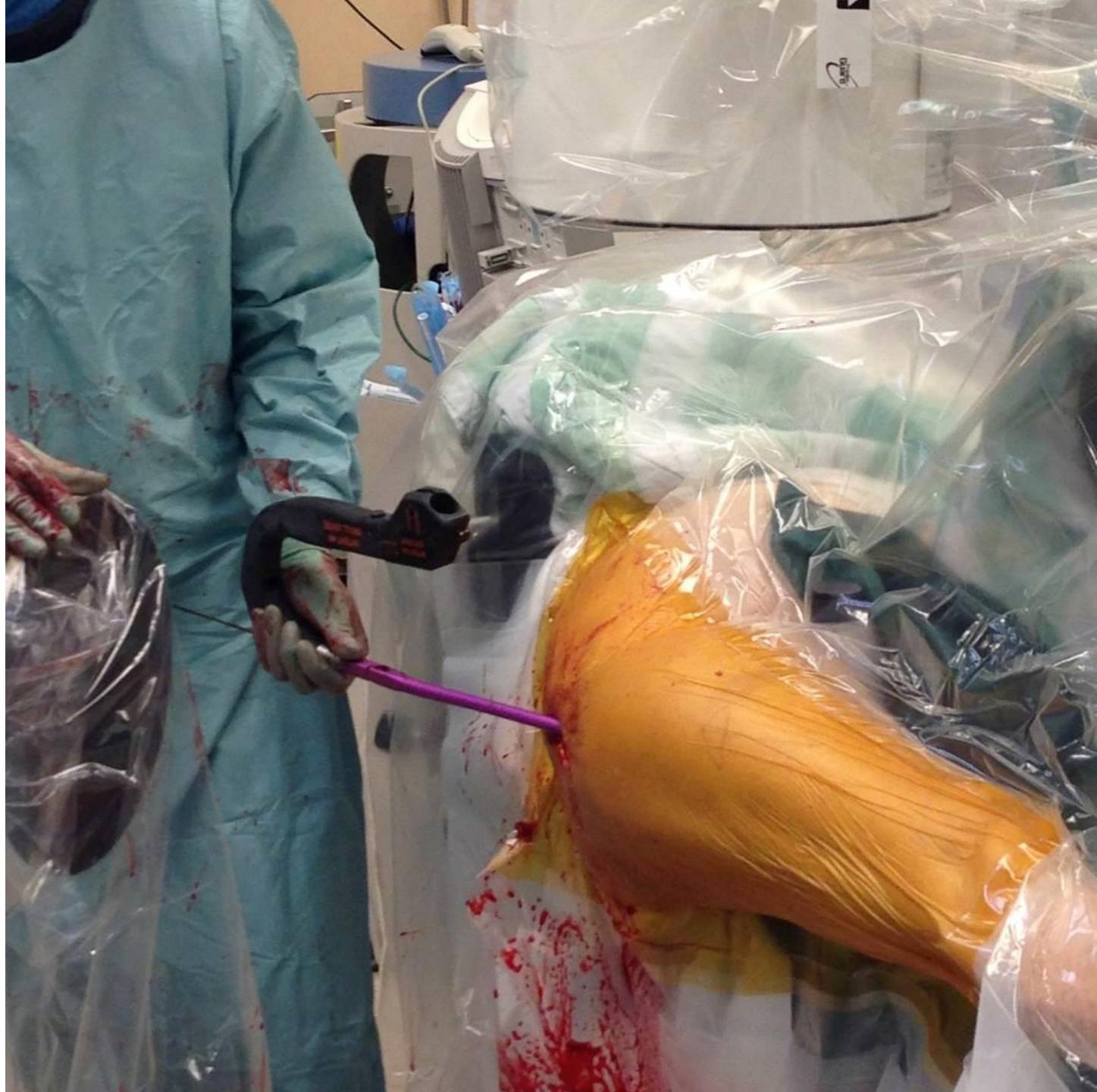

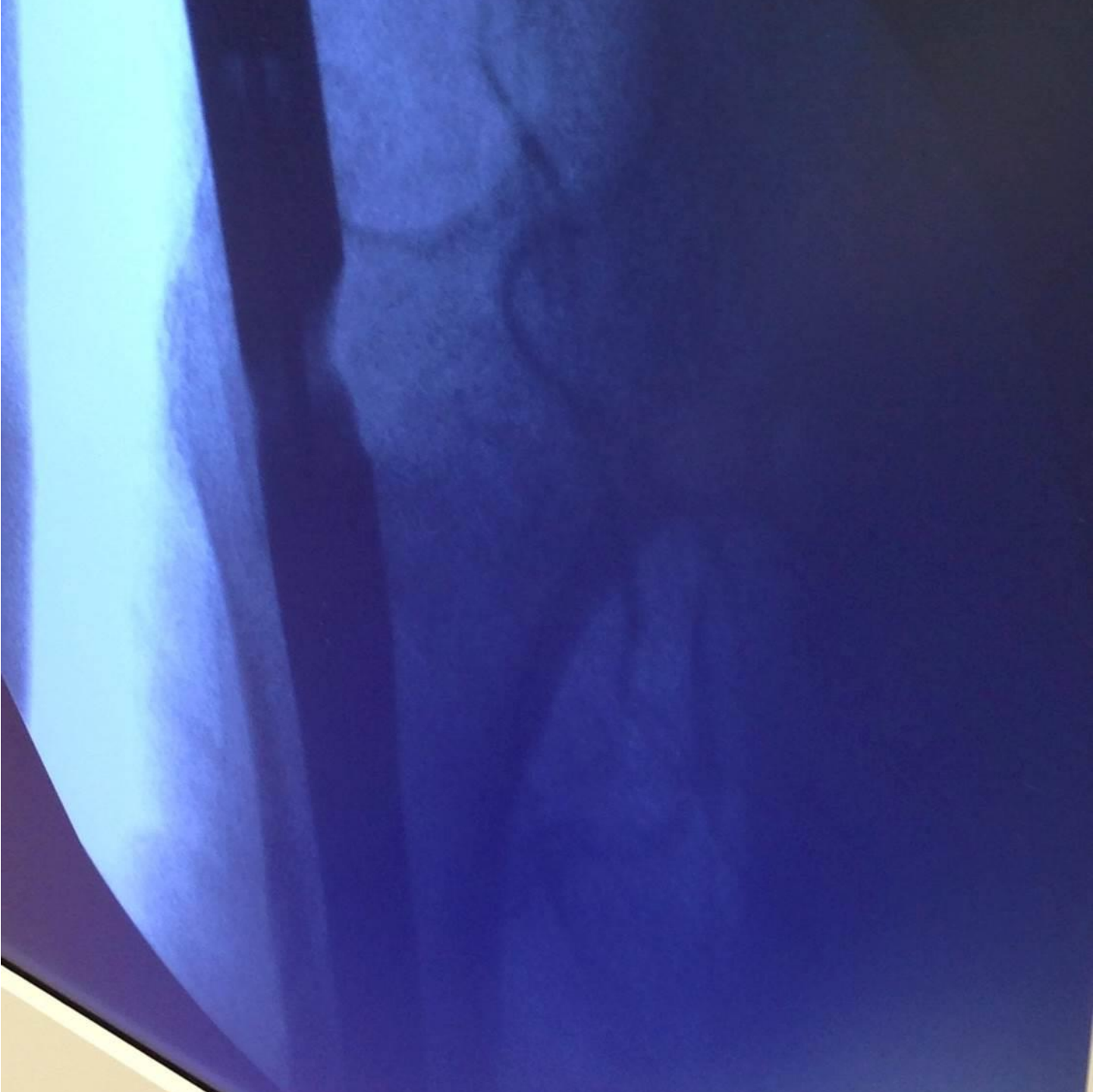

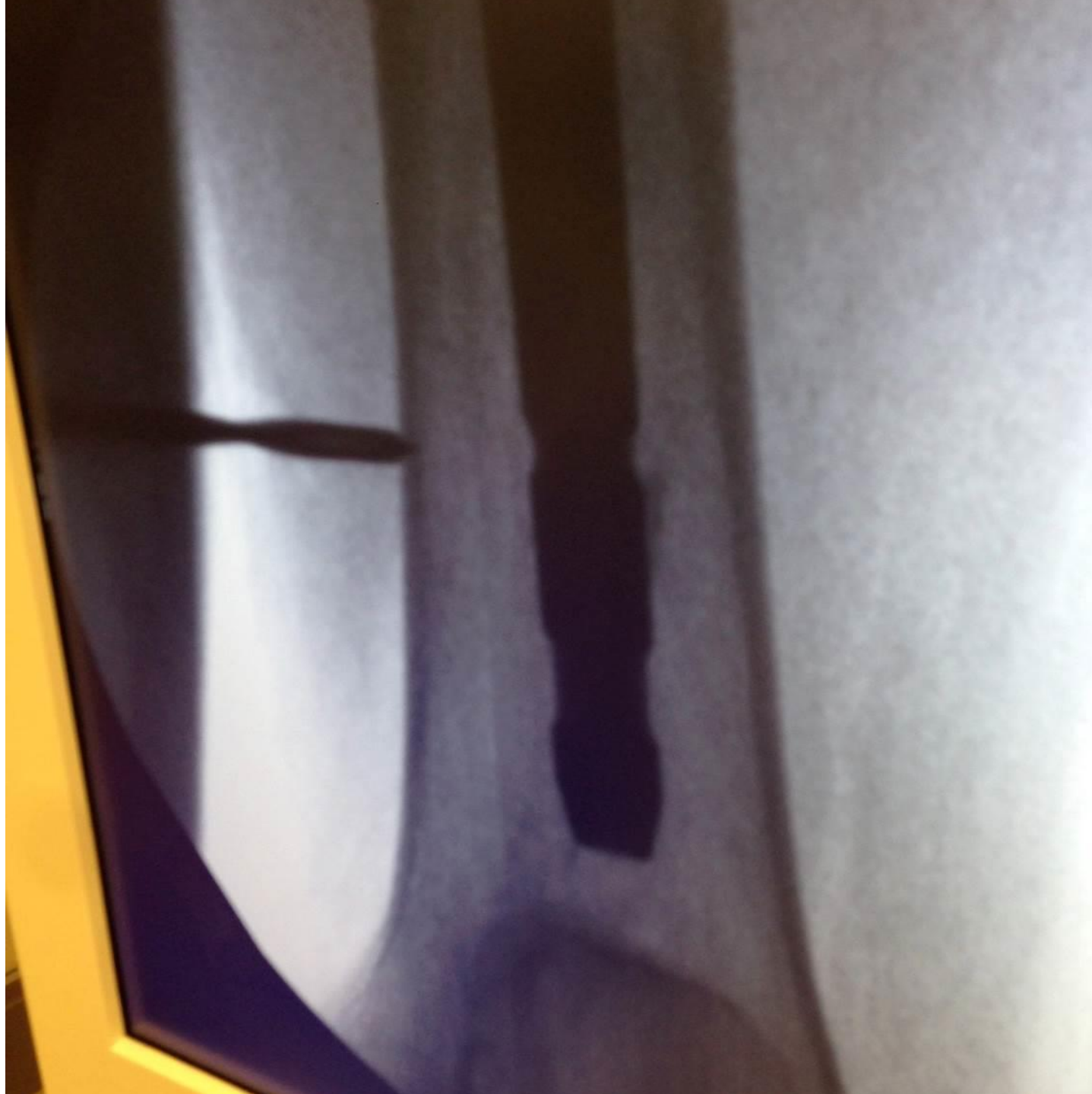

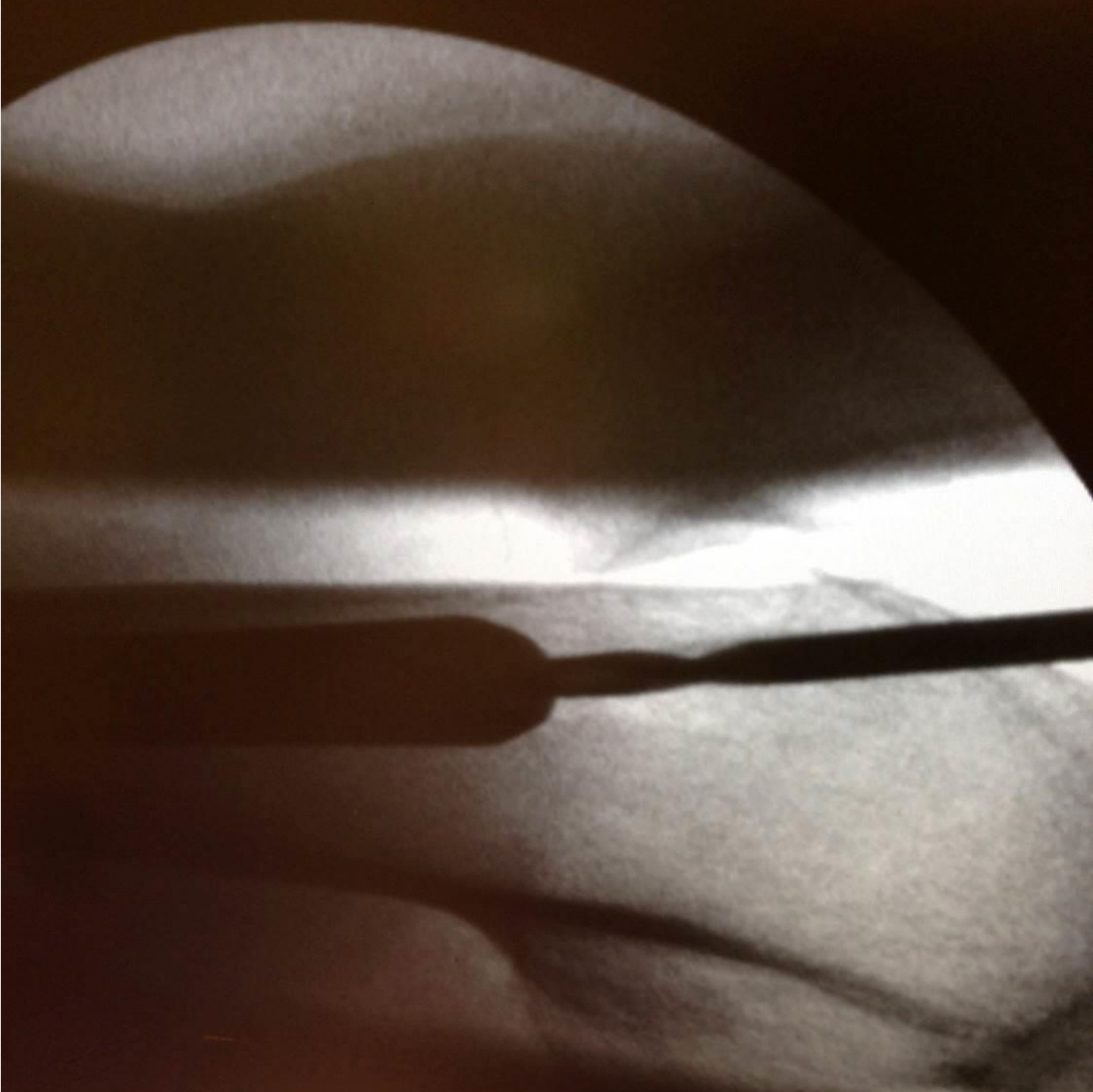

OLÓRIN

