Diverse surgeries
Dandery University Hospital 2017

Cervical femoral fracture



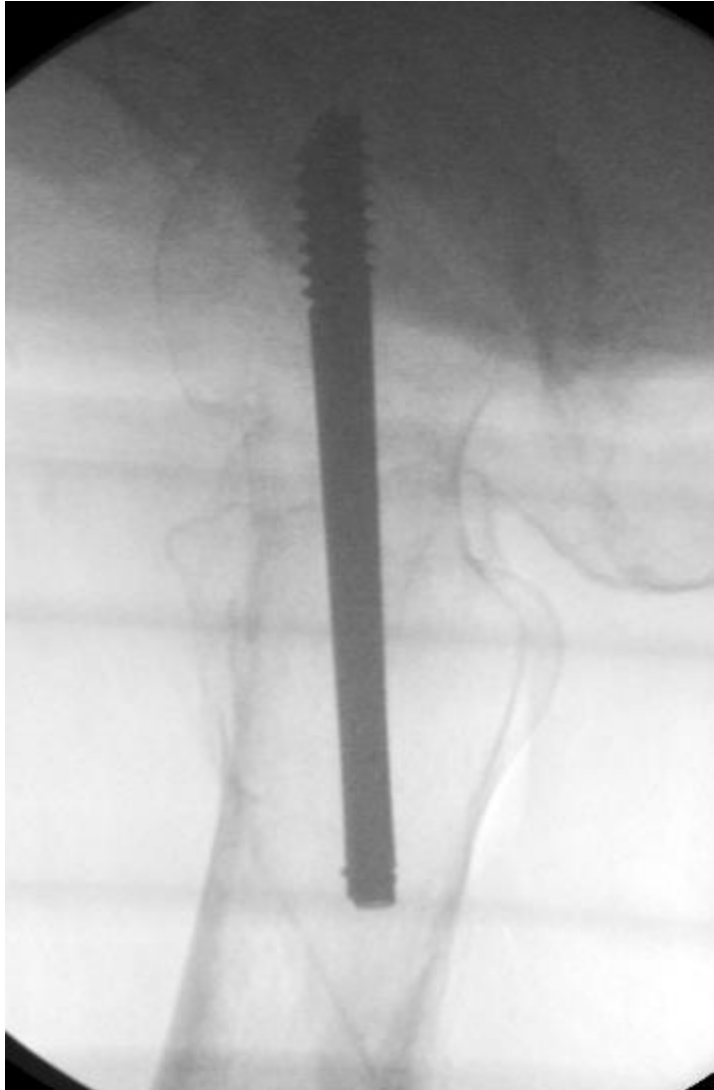

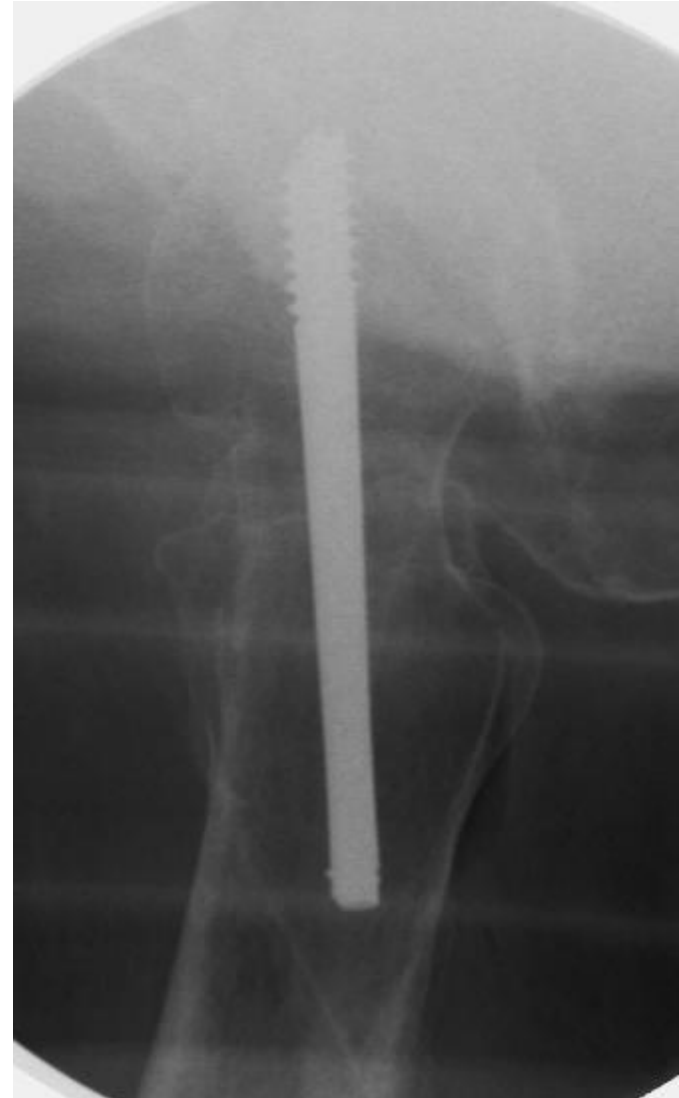

Cervical femoral fracture



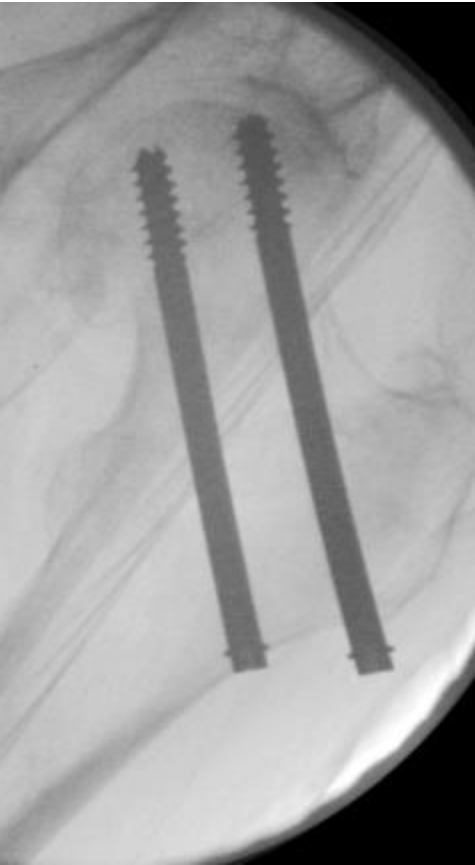

frontal

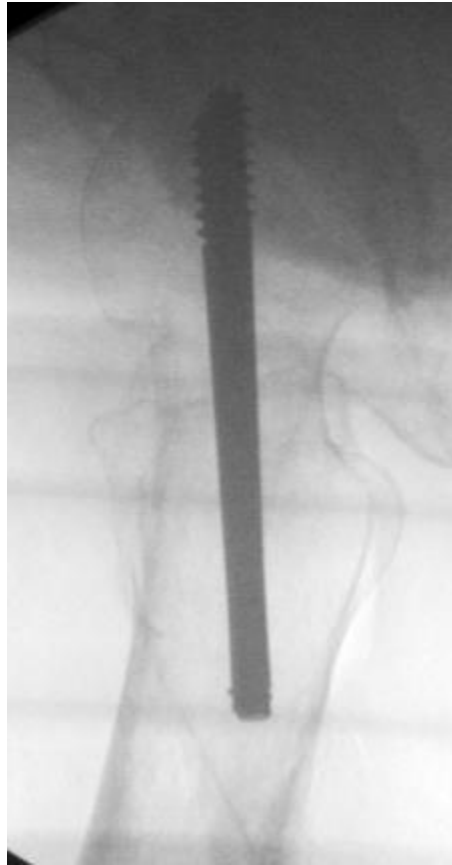

lateral

Pertrochanteric fractures of femur

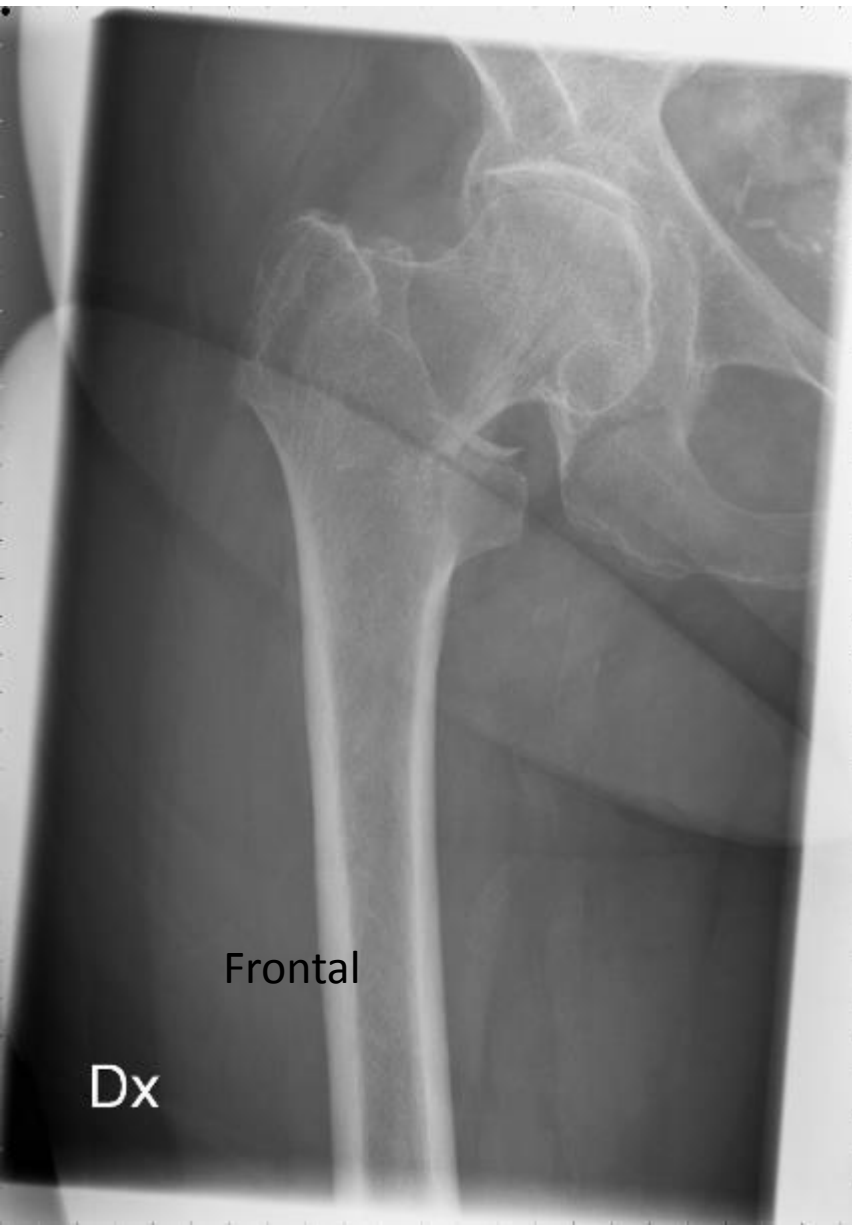

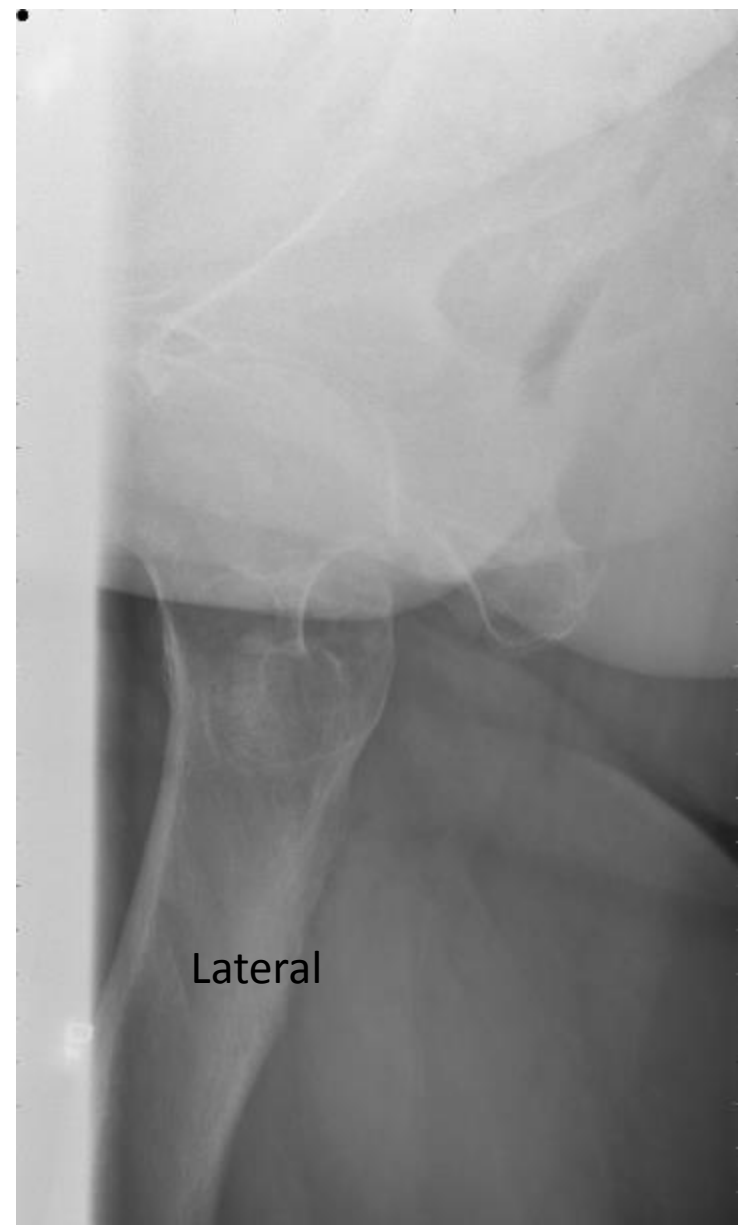

Pertrochanteric fractures of femur



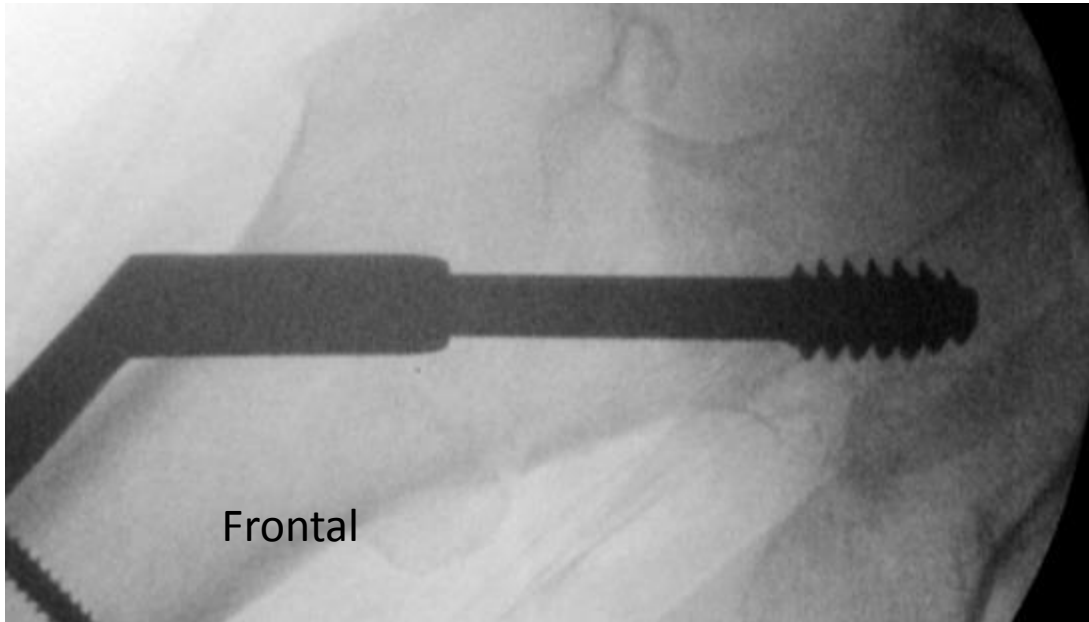

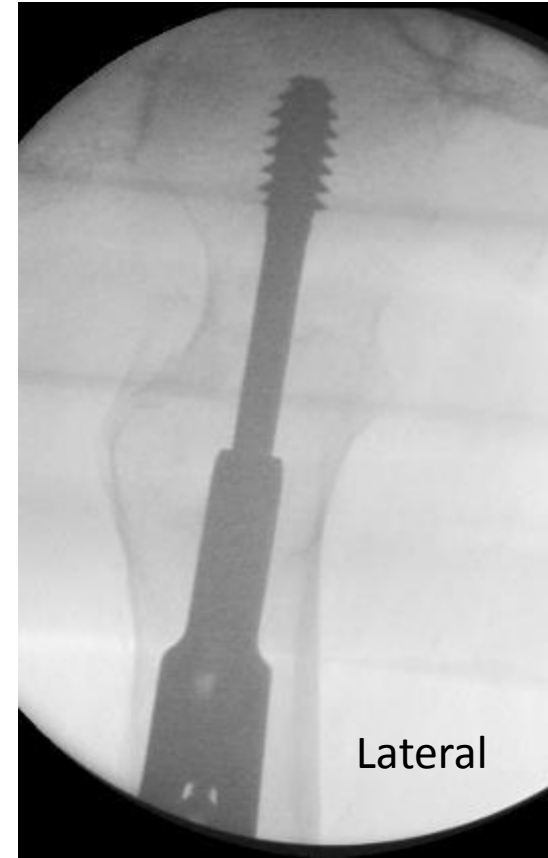

Gliding Screw

Pertrochanteric fractures of femur



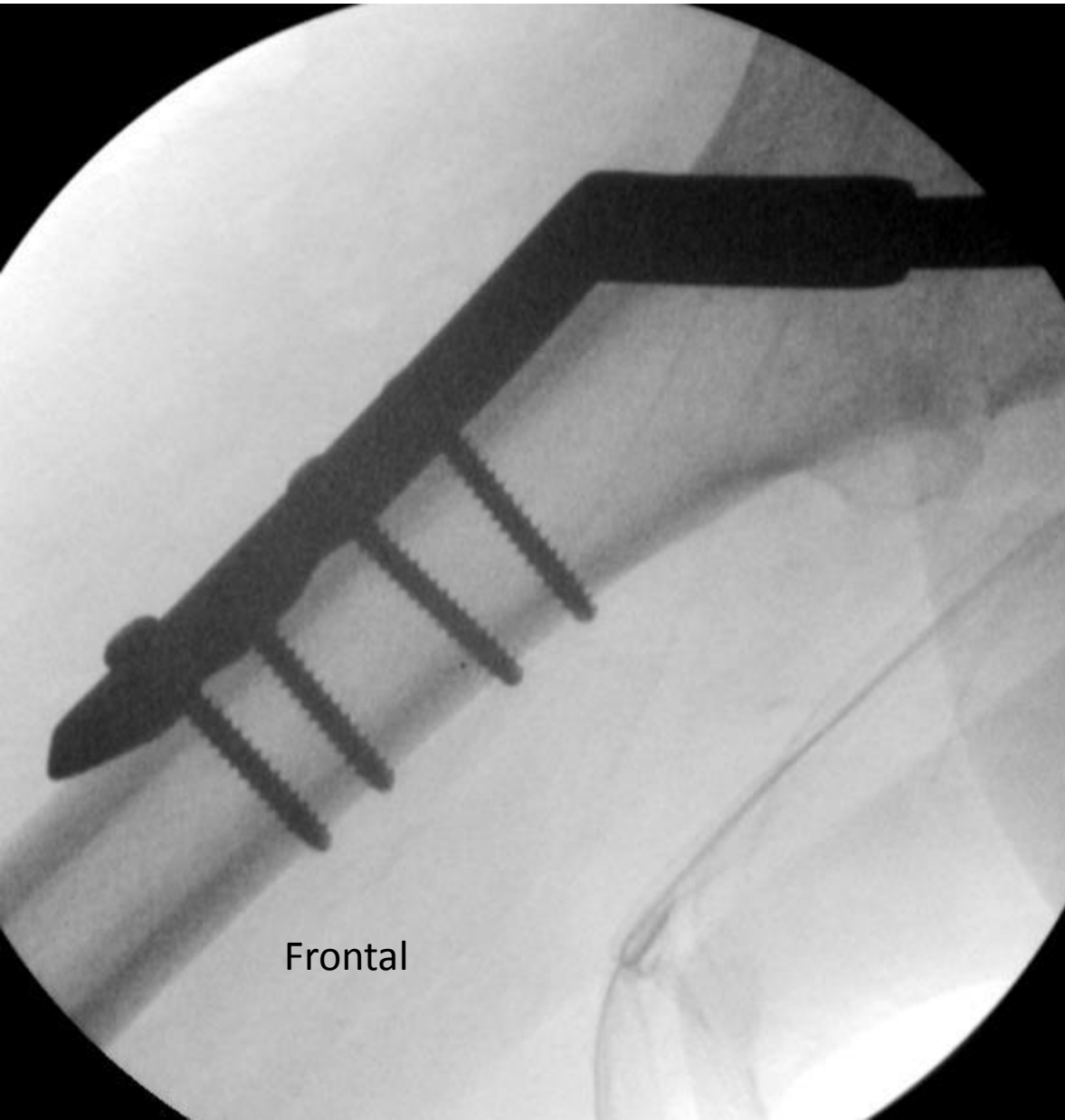

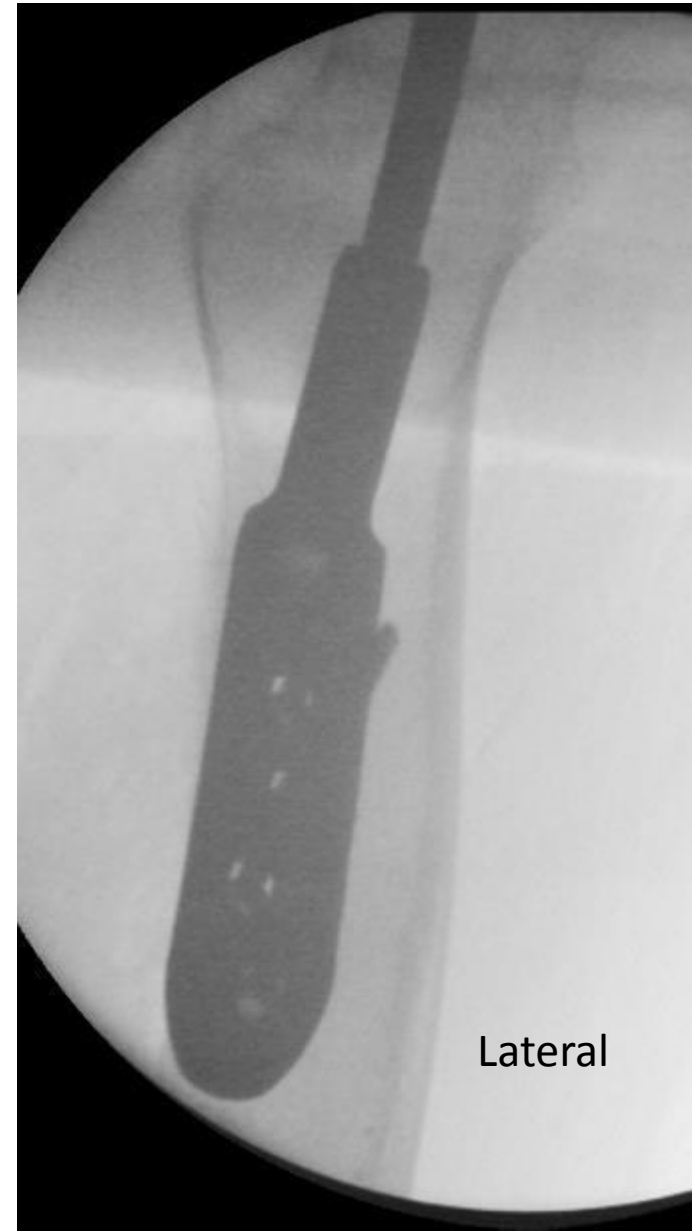

Subtrochanteric fractures of femur

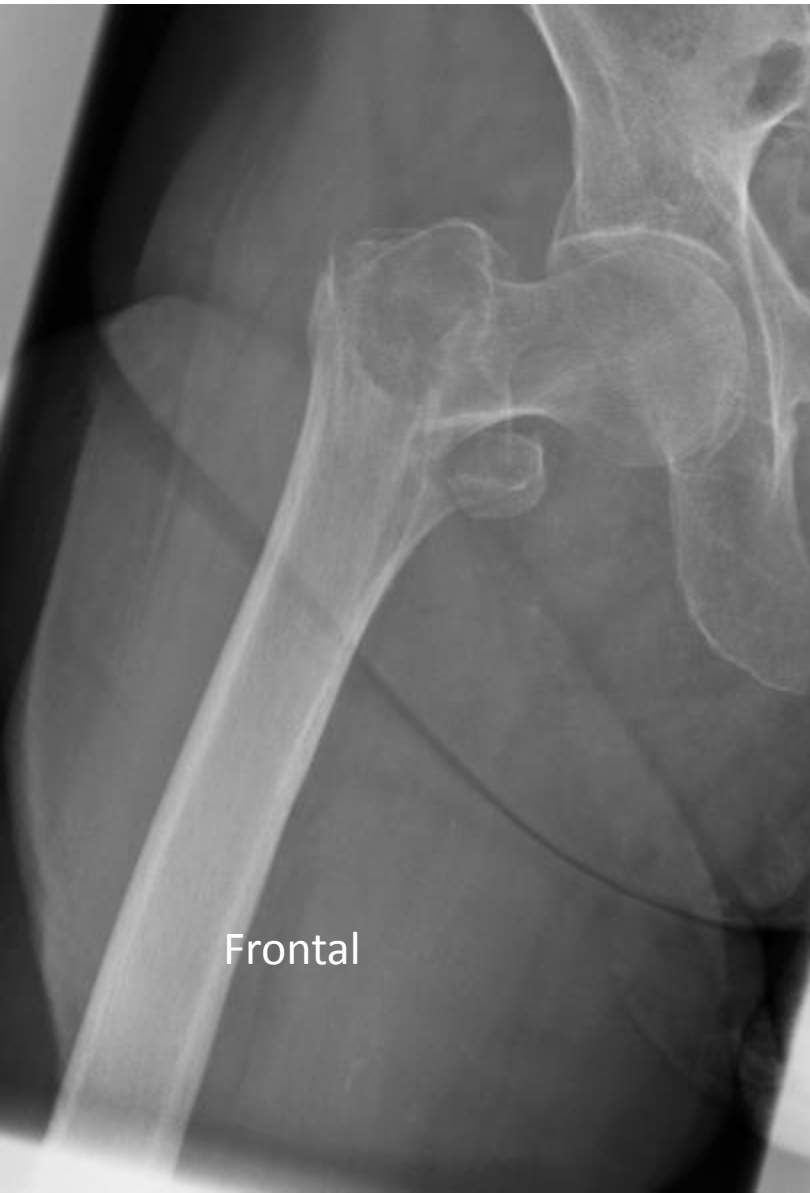

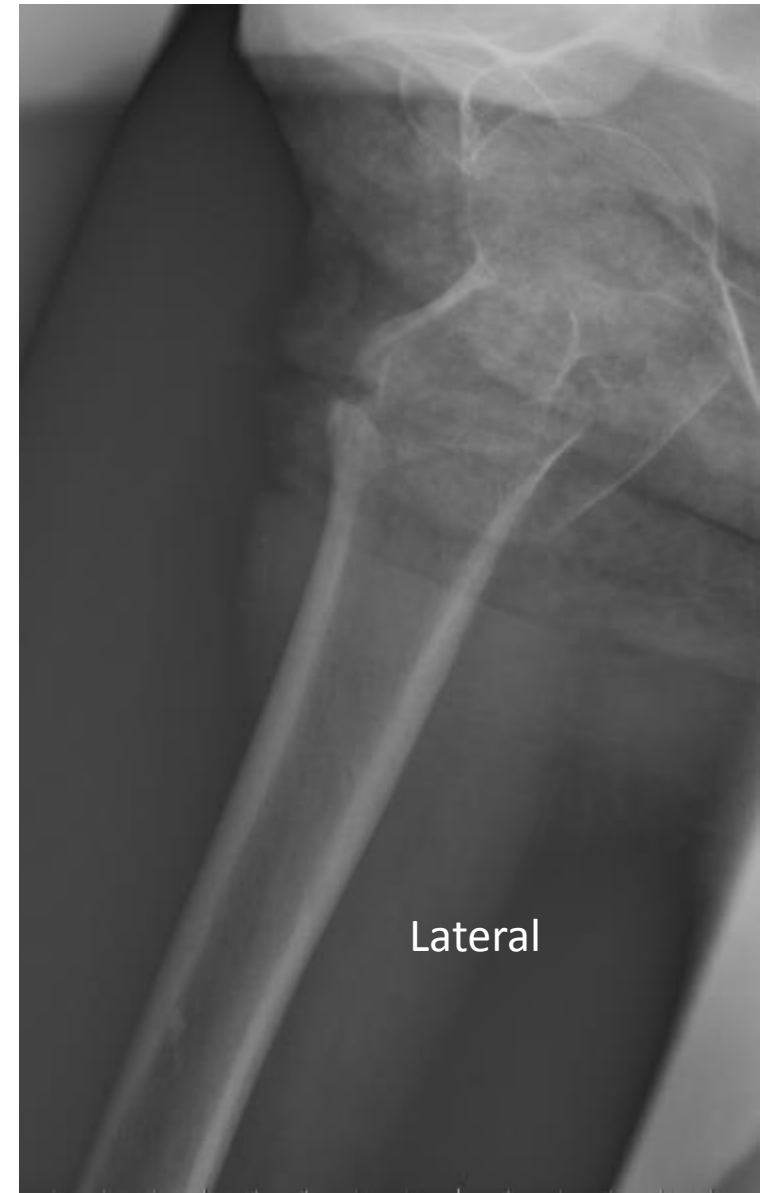

Subtrochanteric fractures of femur



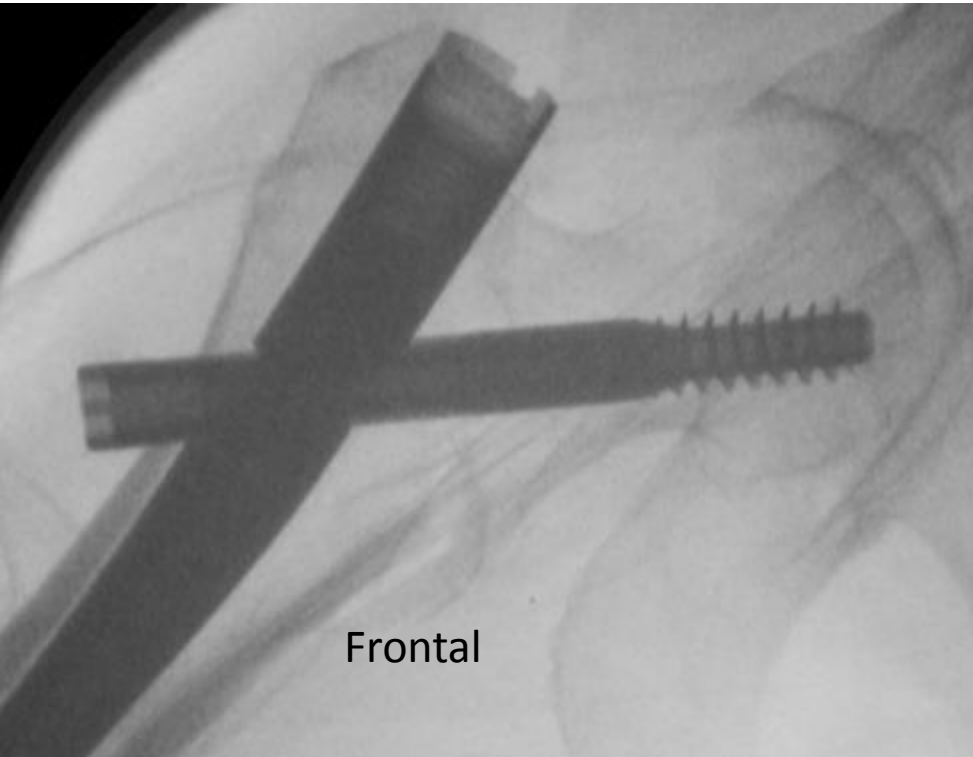

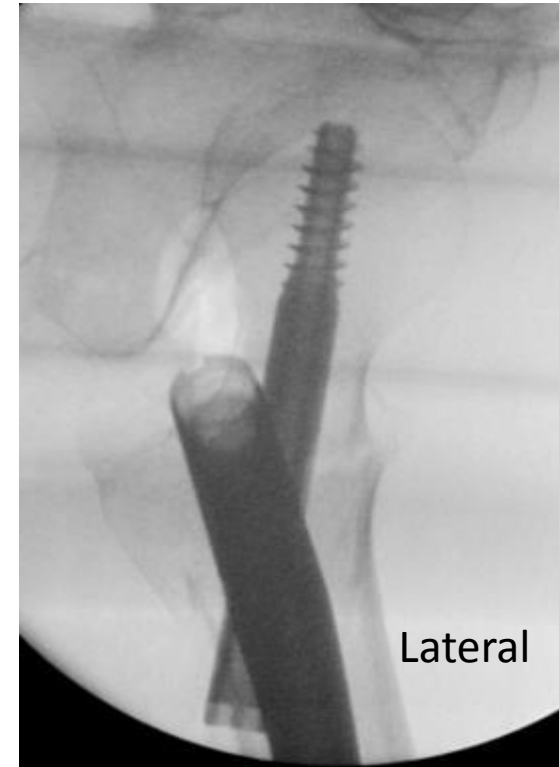

Gamma Nail

Subtrochanteric fractures of femur



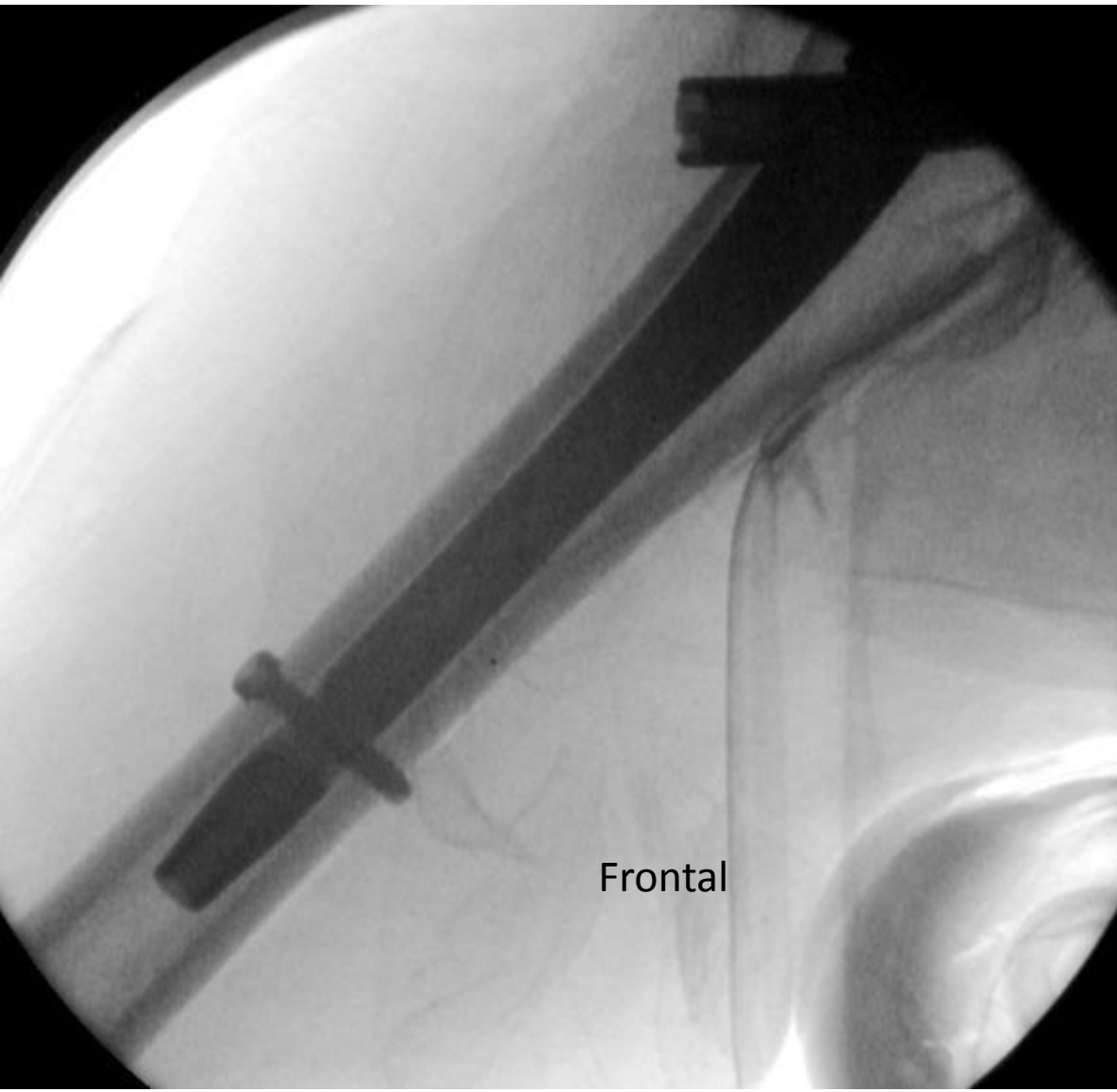

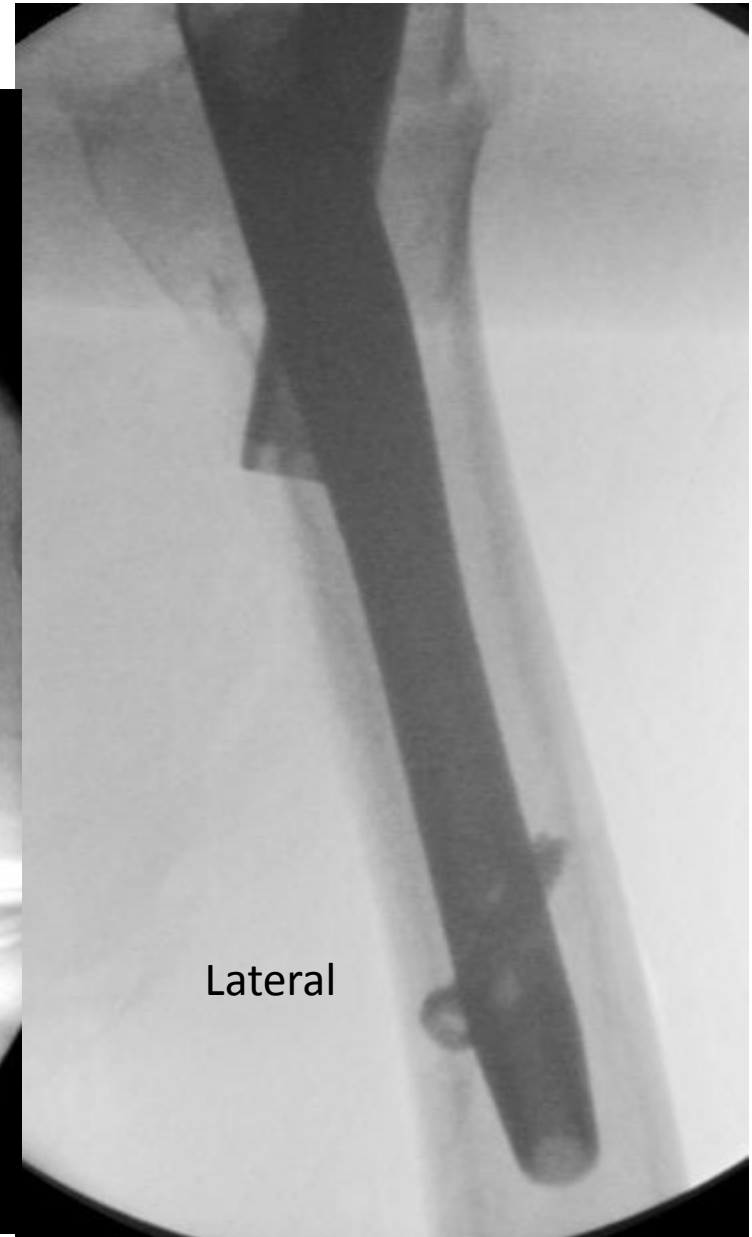

Subtrochanteric fractures of femur



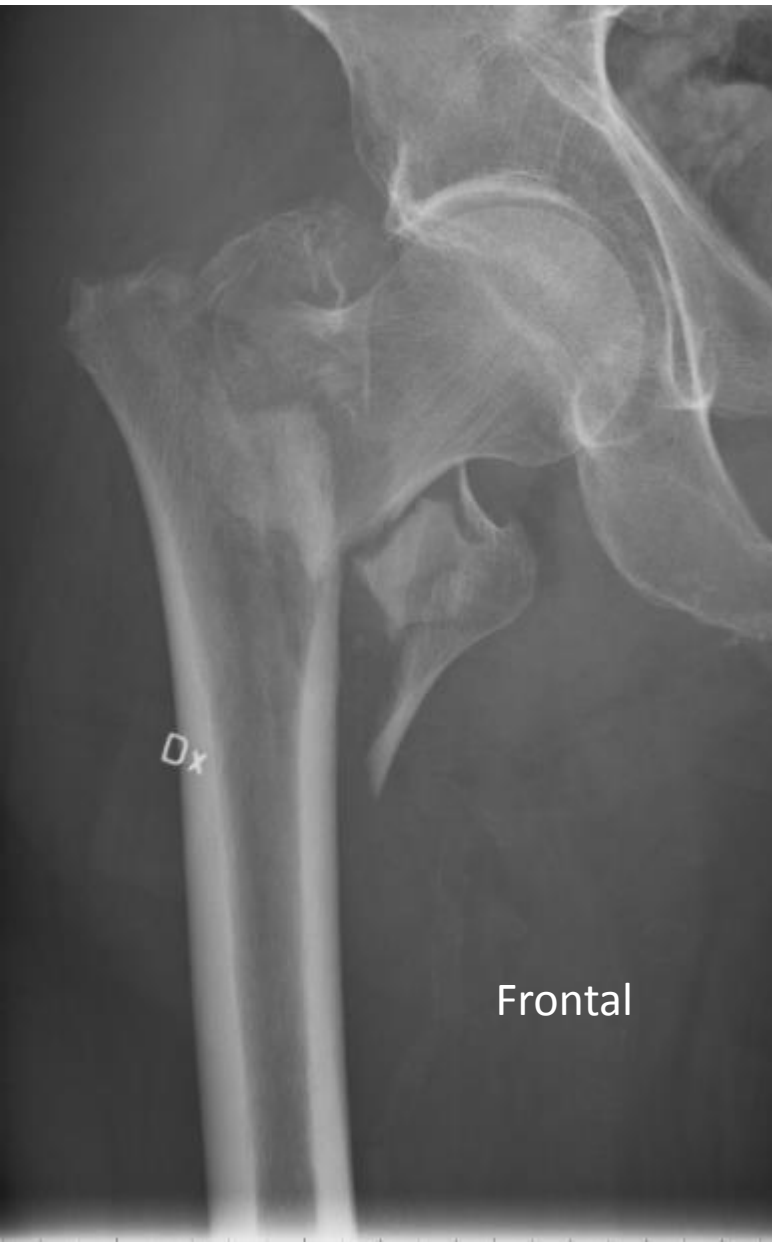

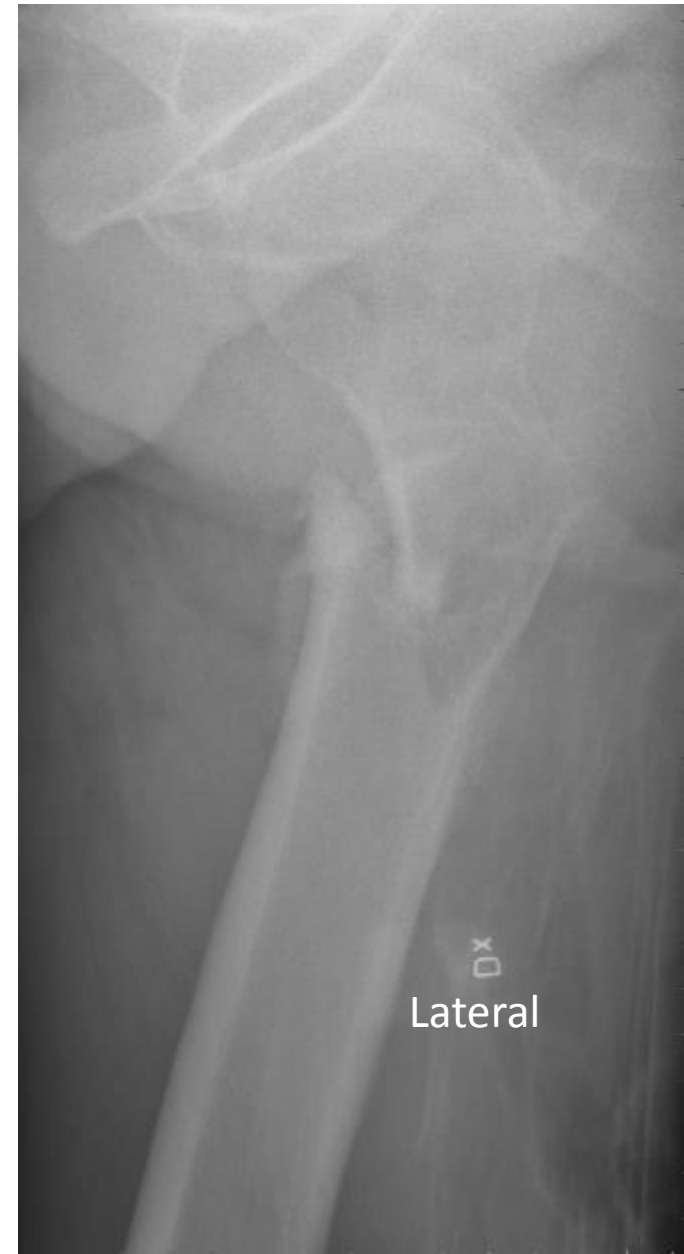

Subtrochanteric fractures of femur



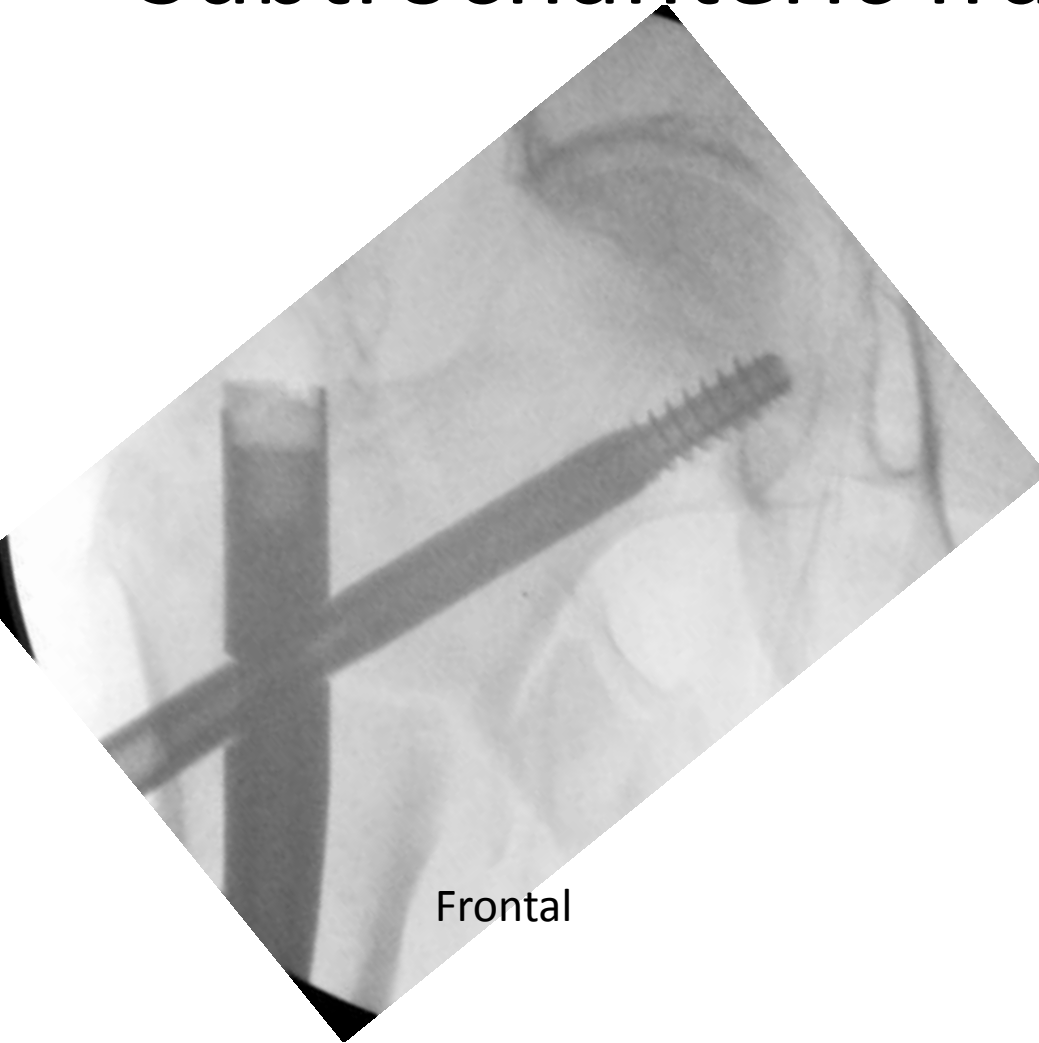

Frontal



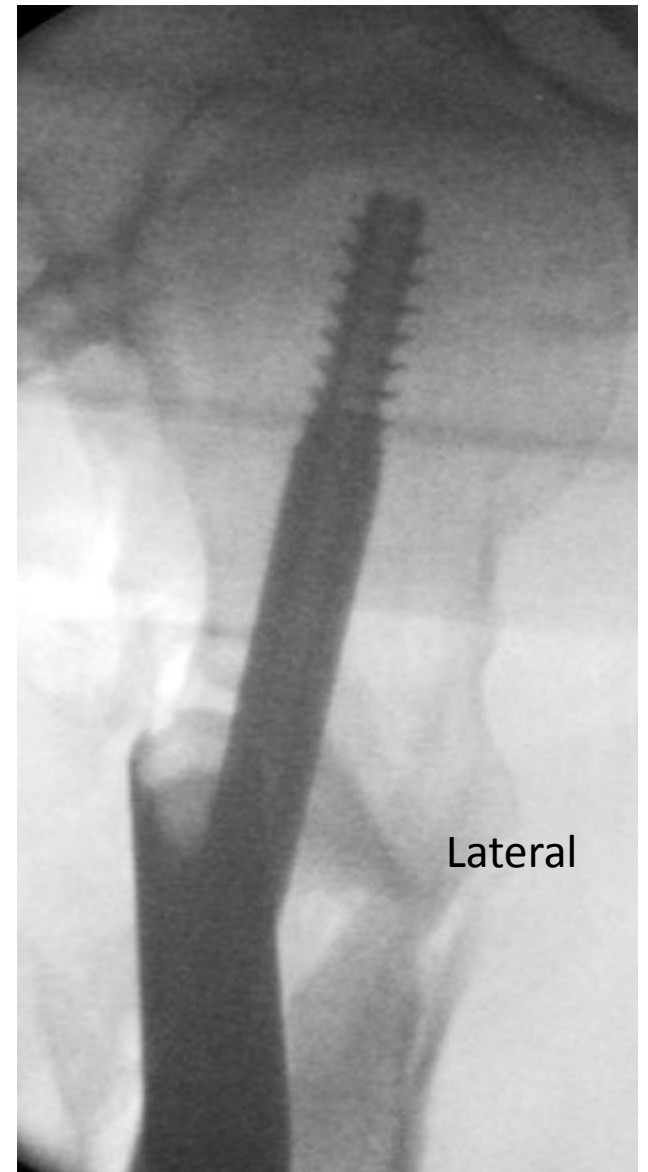

Lateral



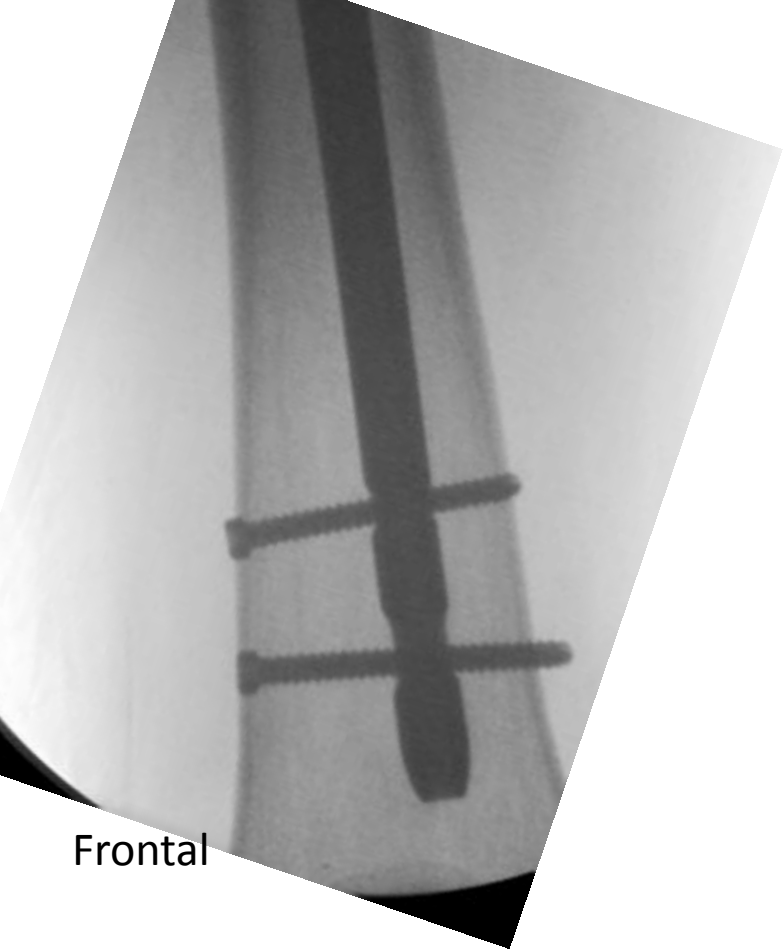

Frontal

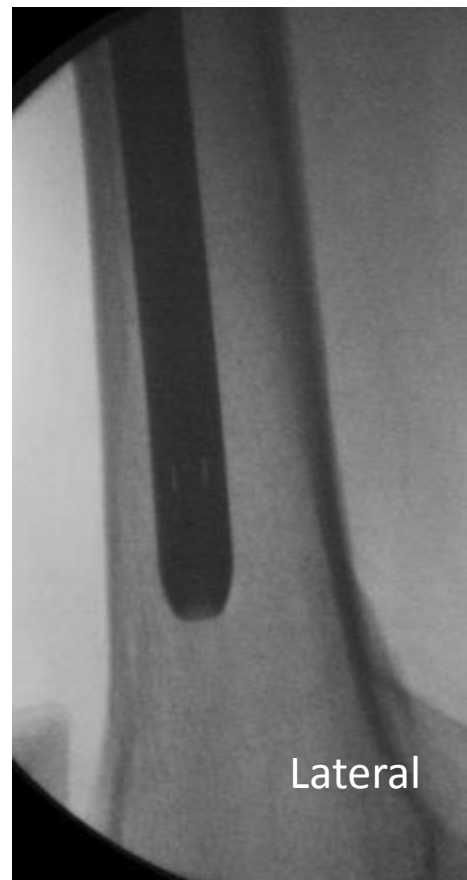

Lateral

Ankle fractures



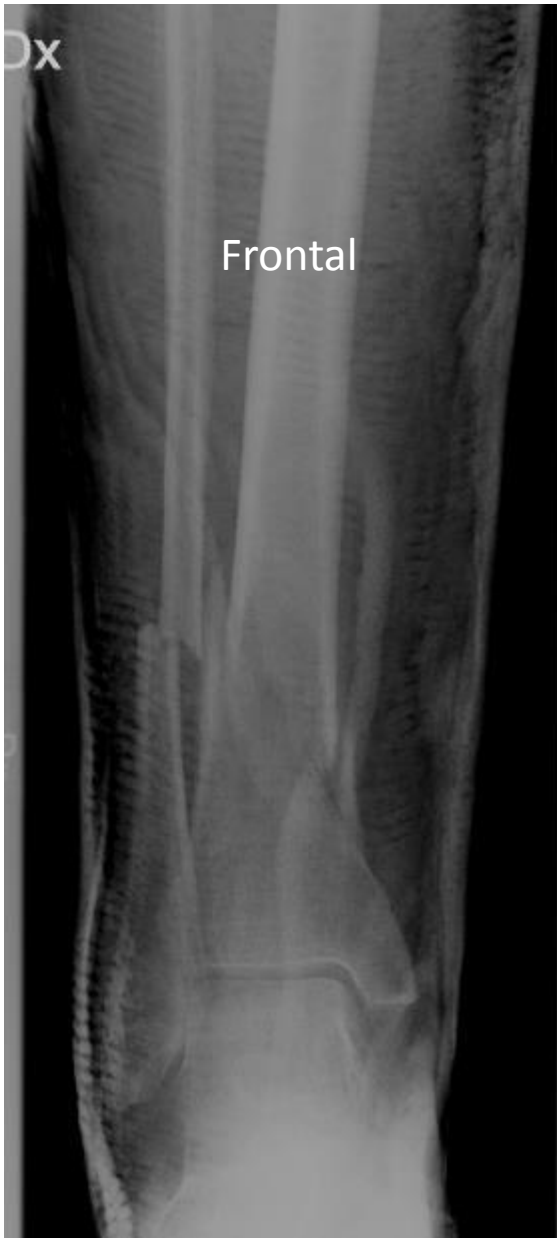

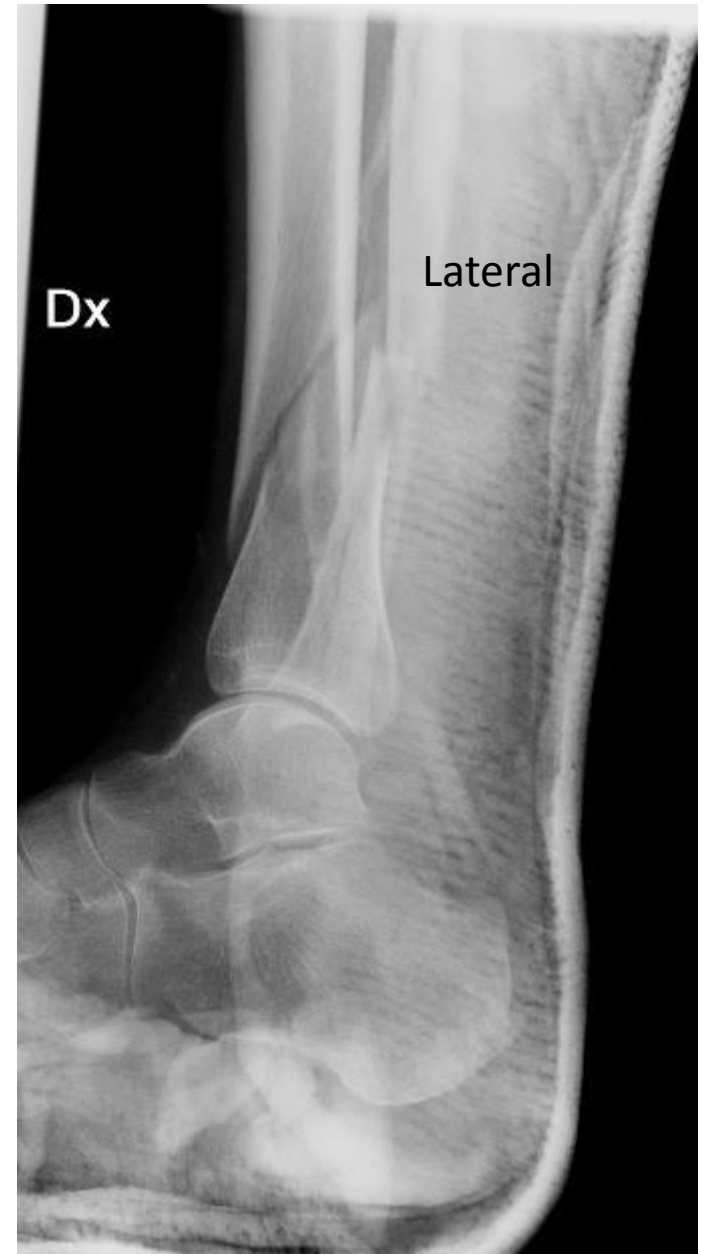

Ankle fractures





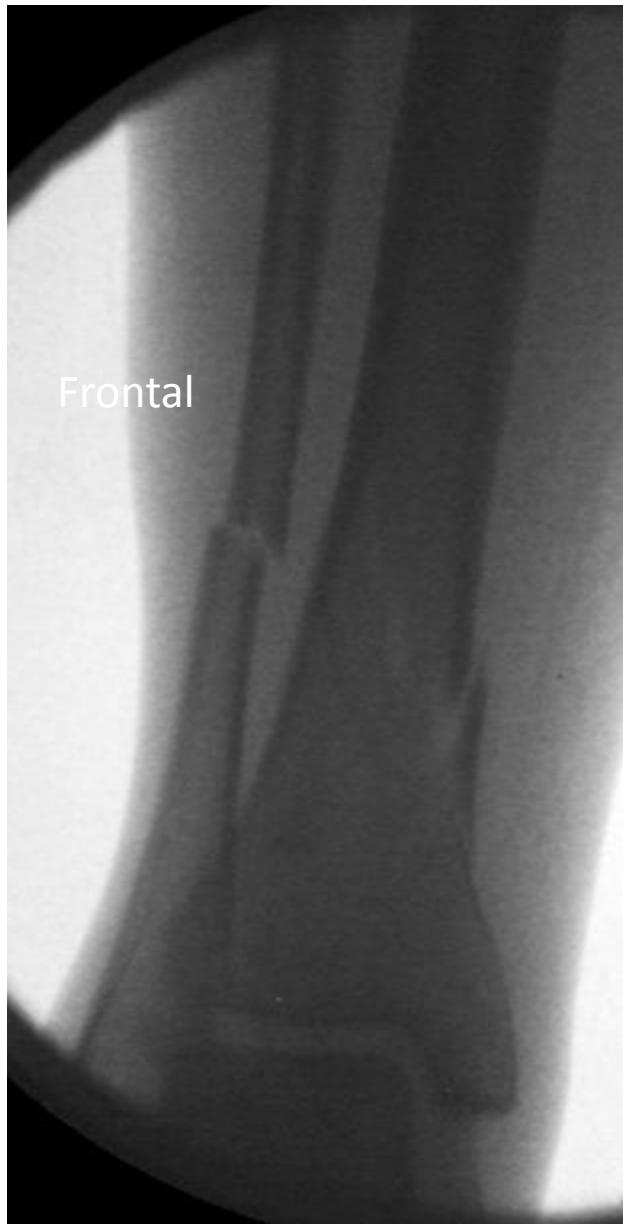

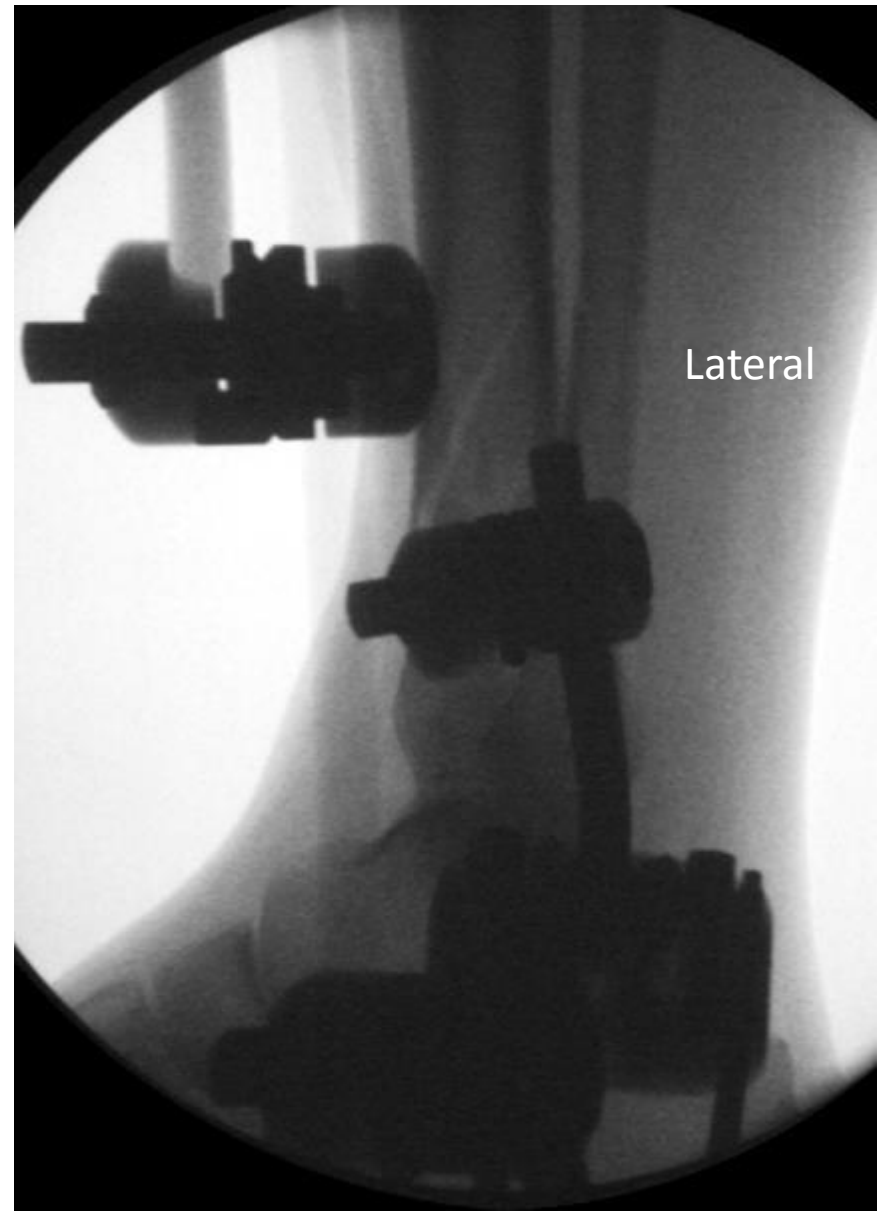

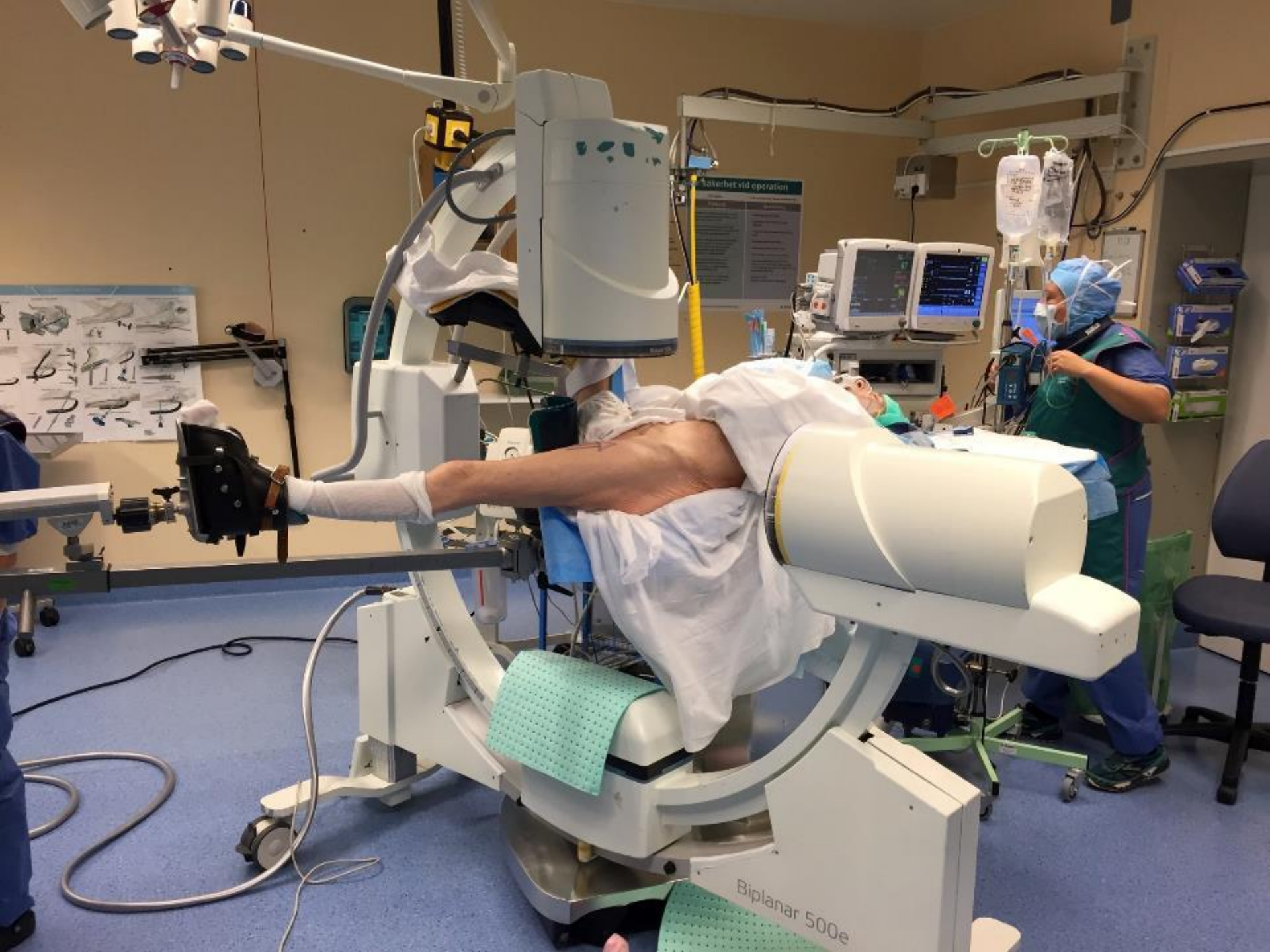

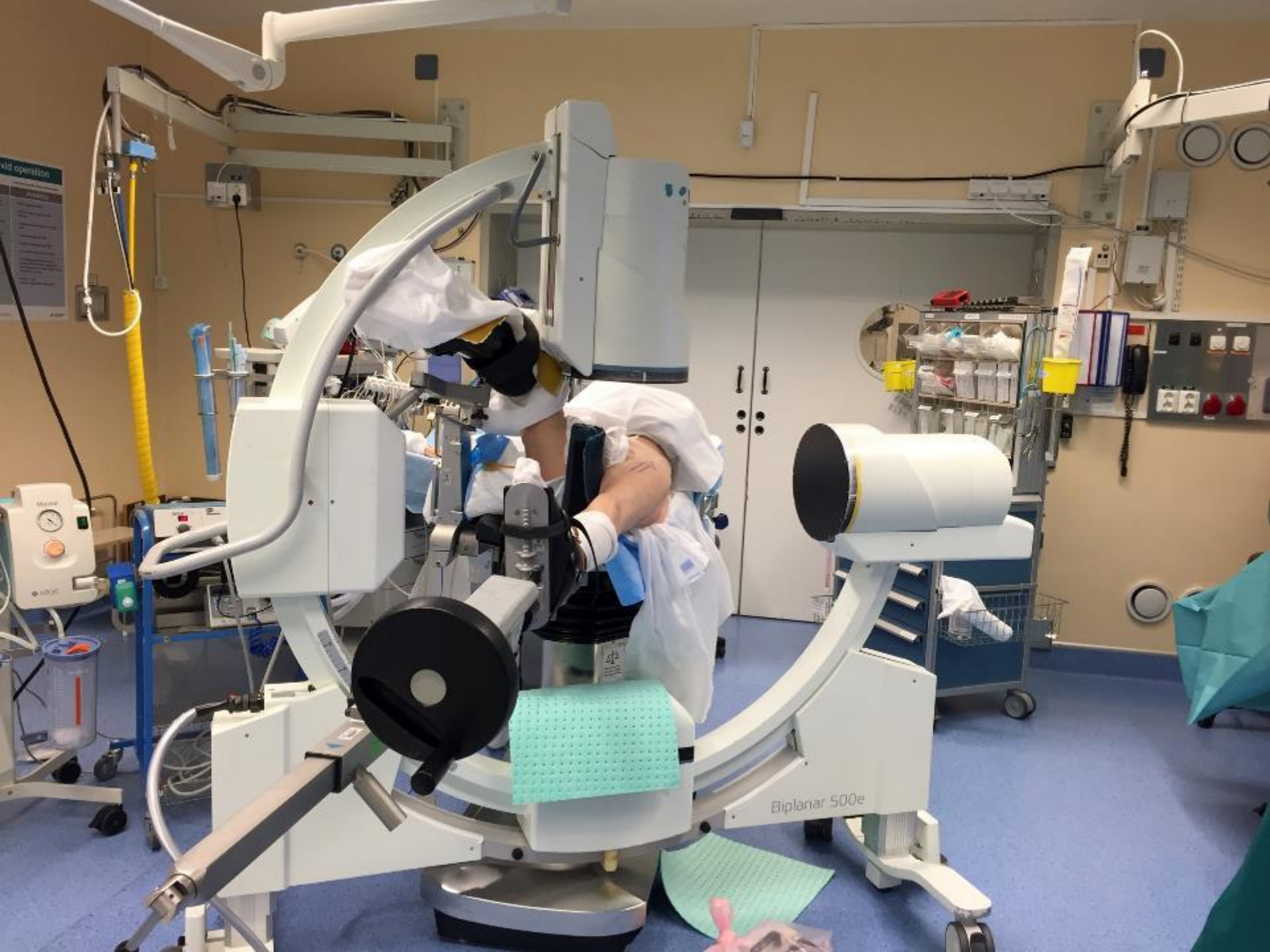

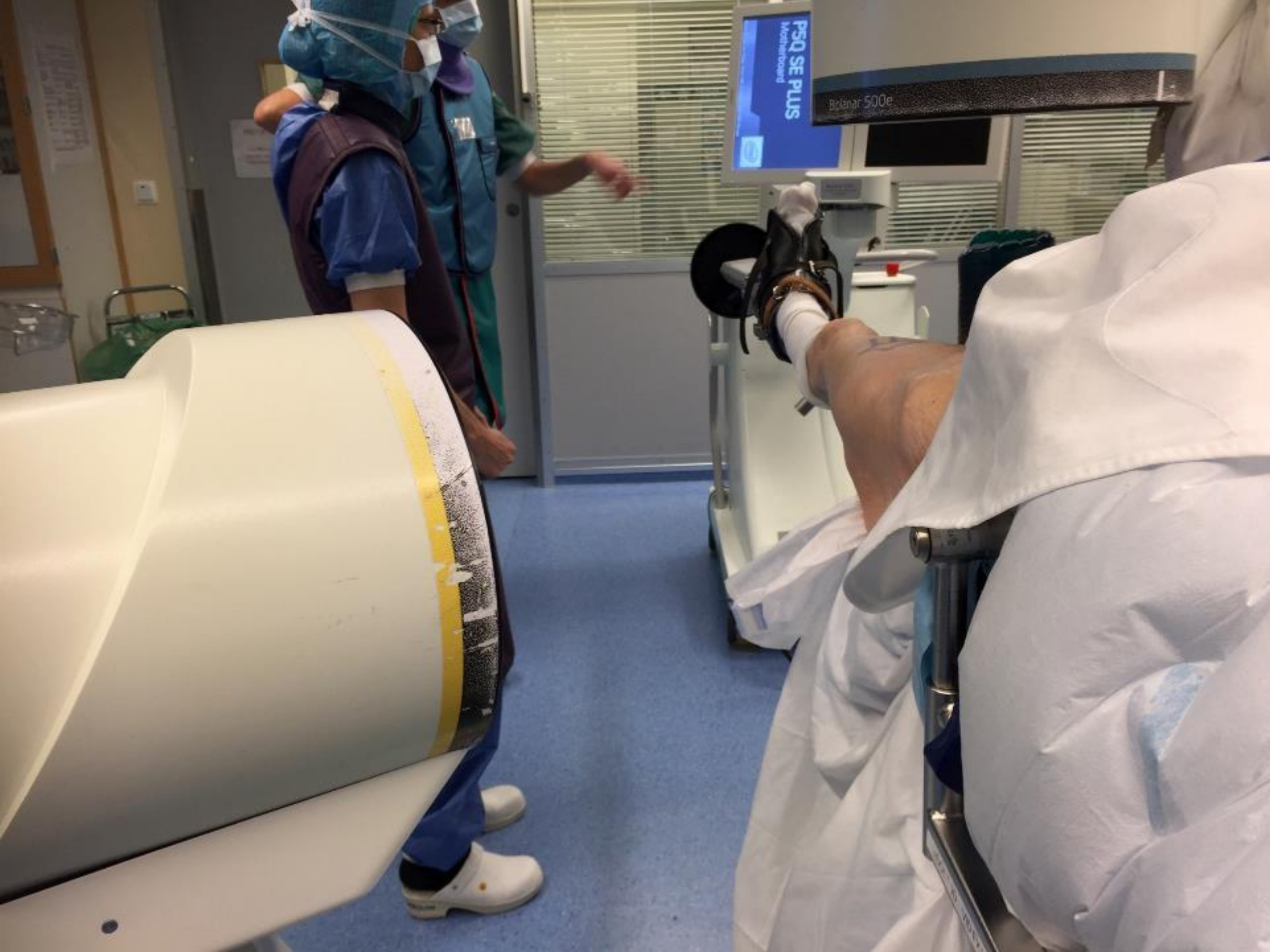

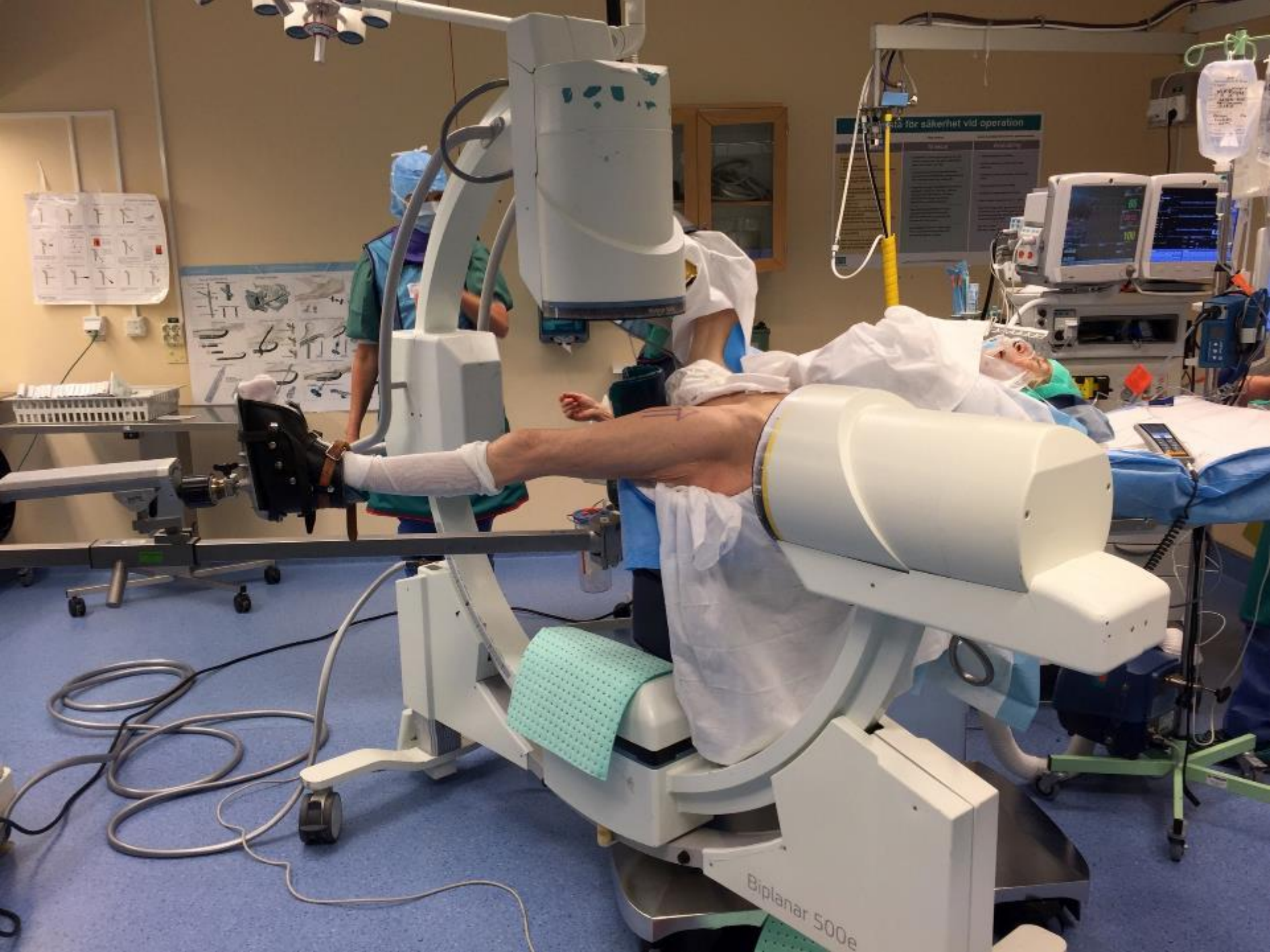

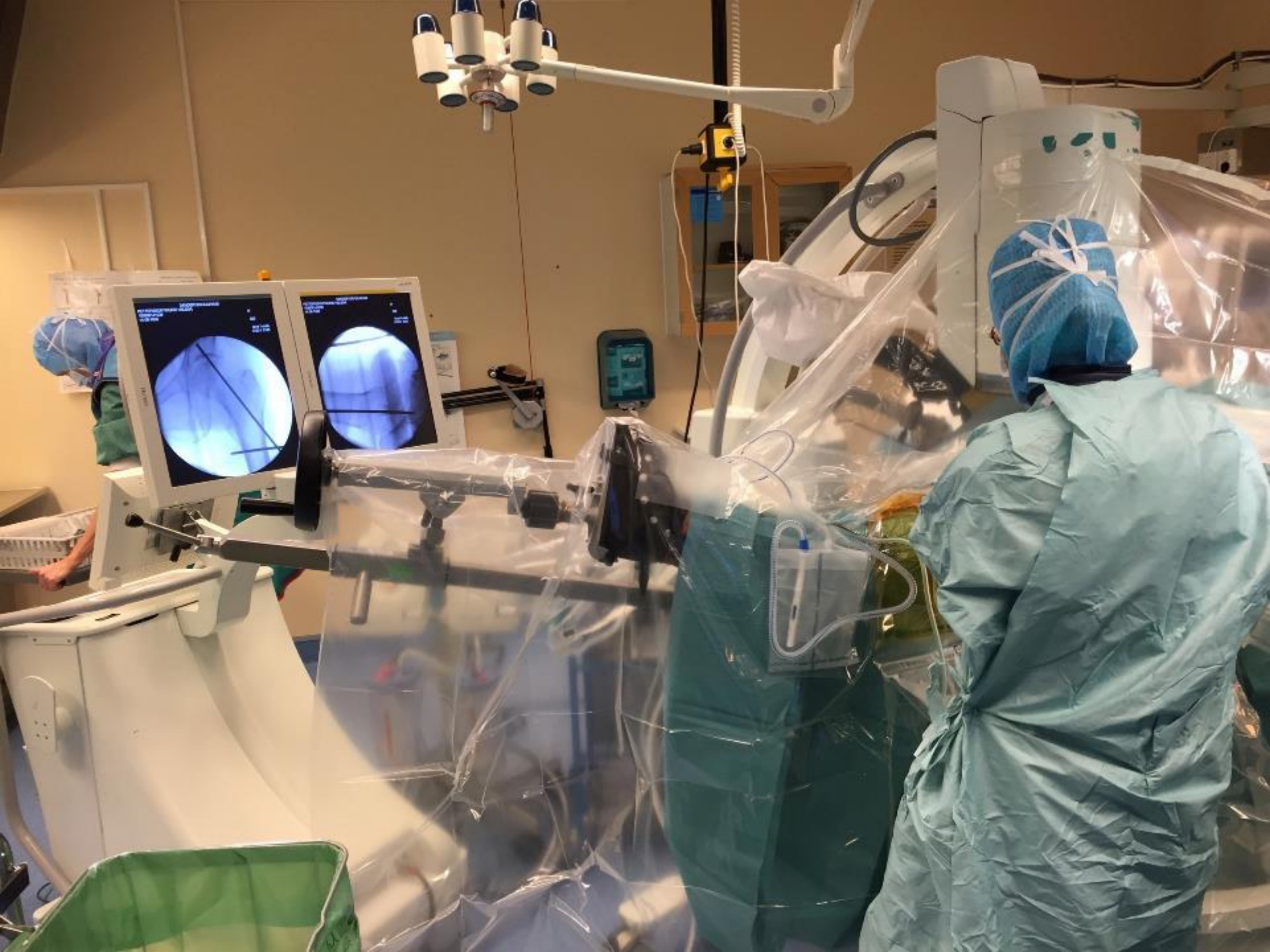

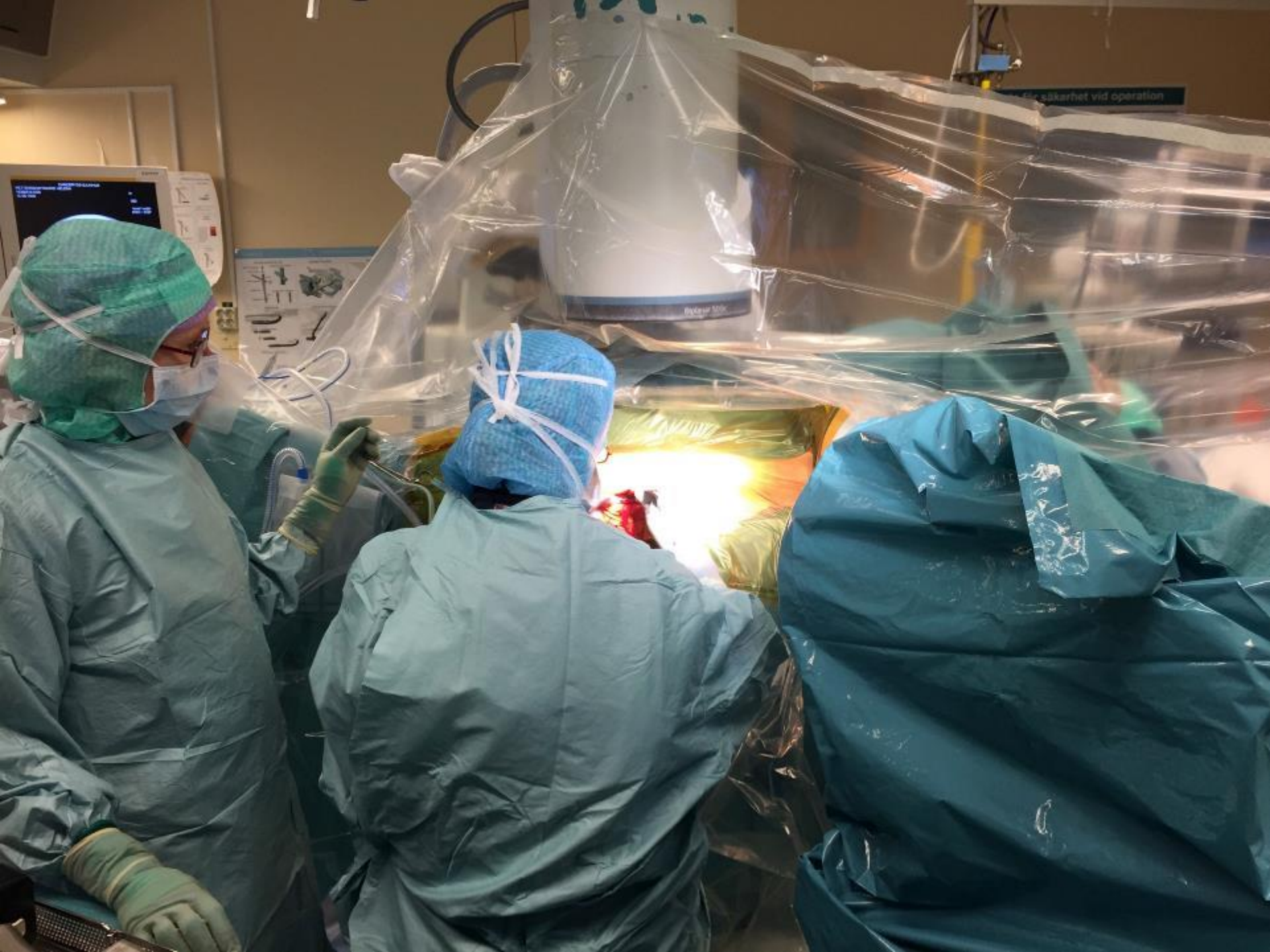

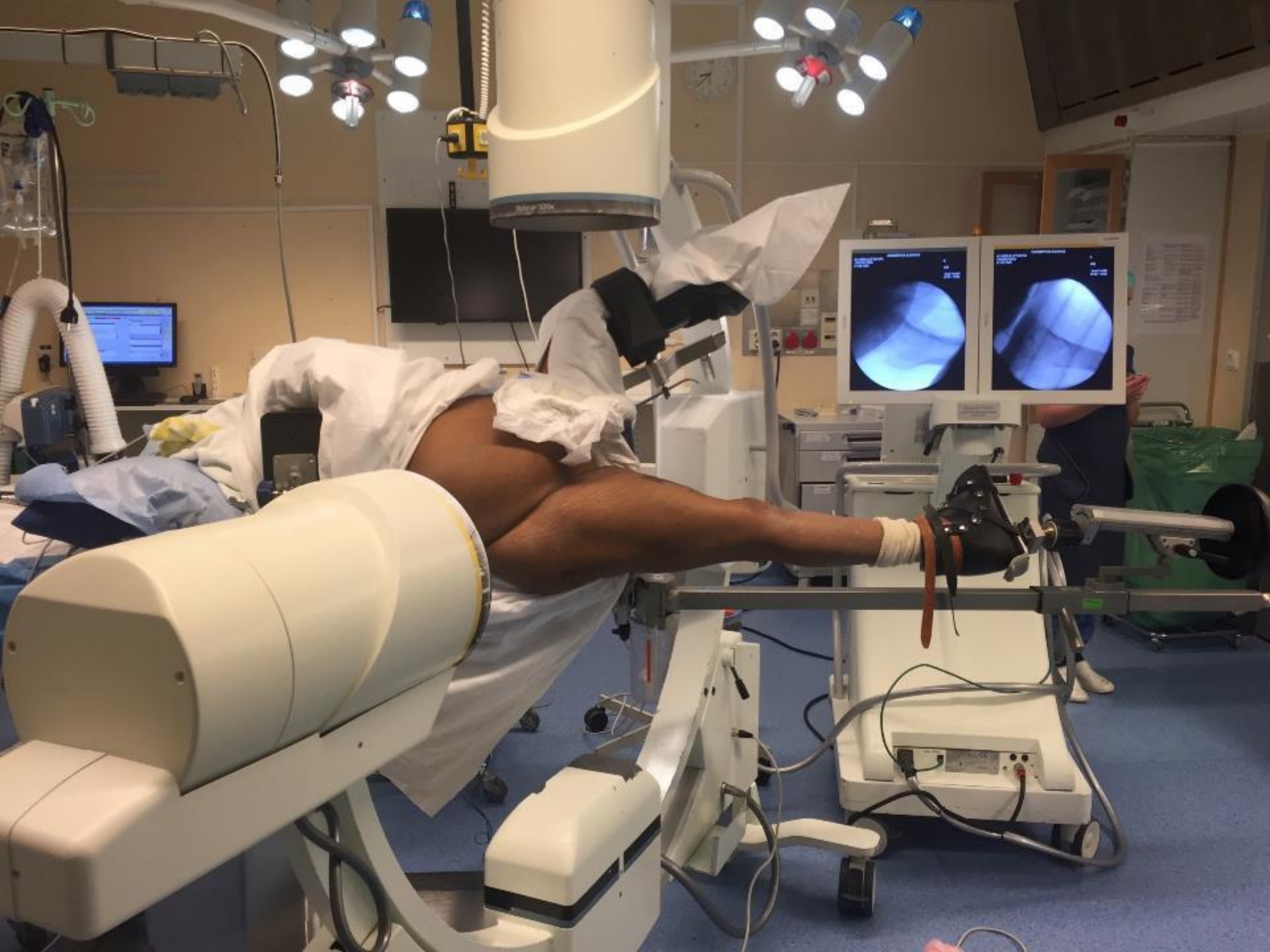

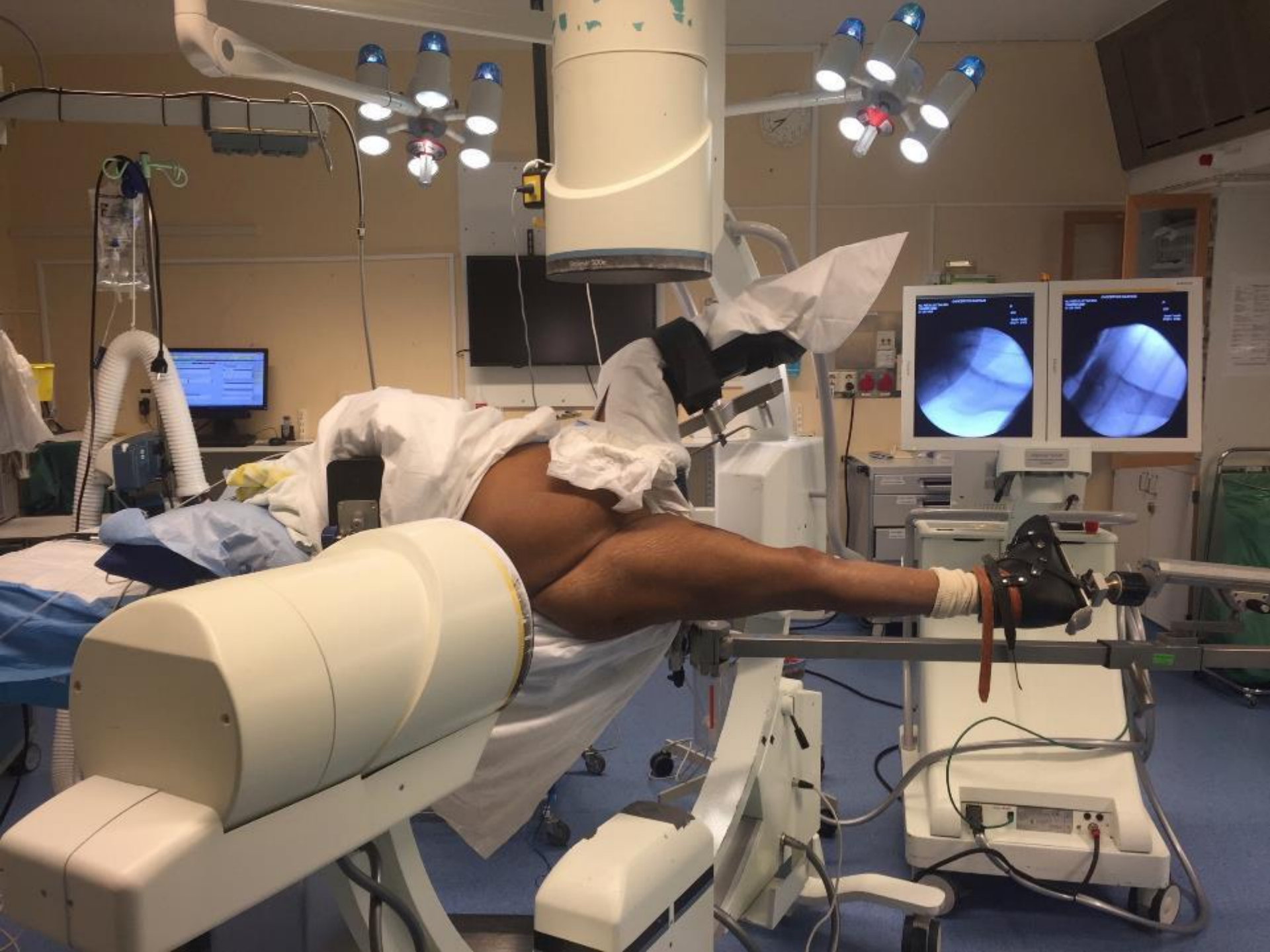

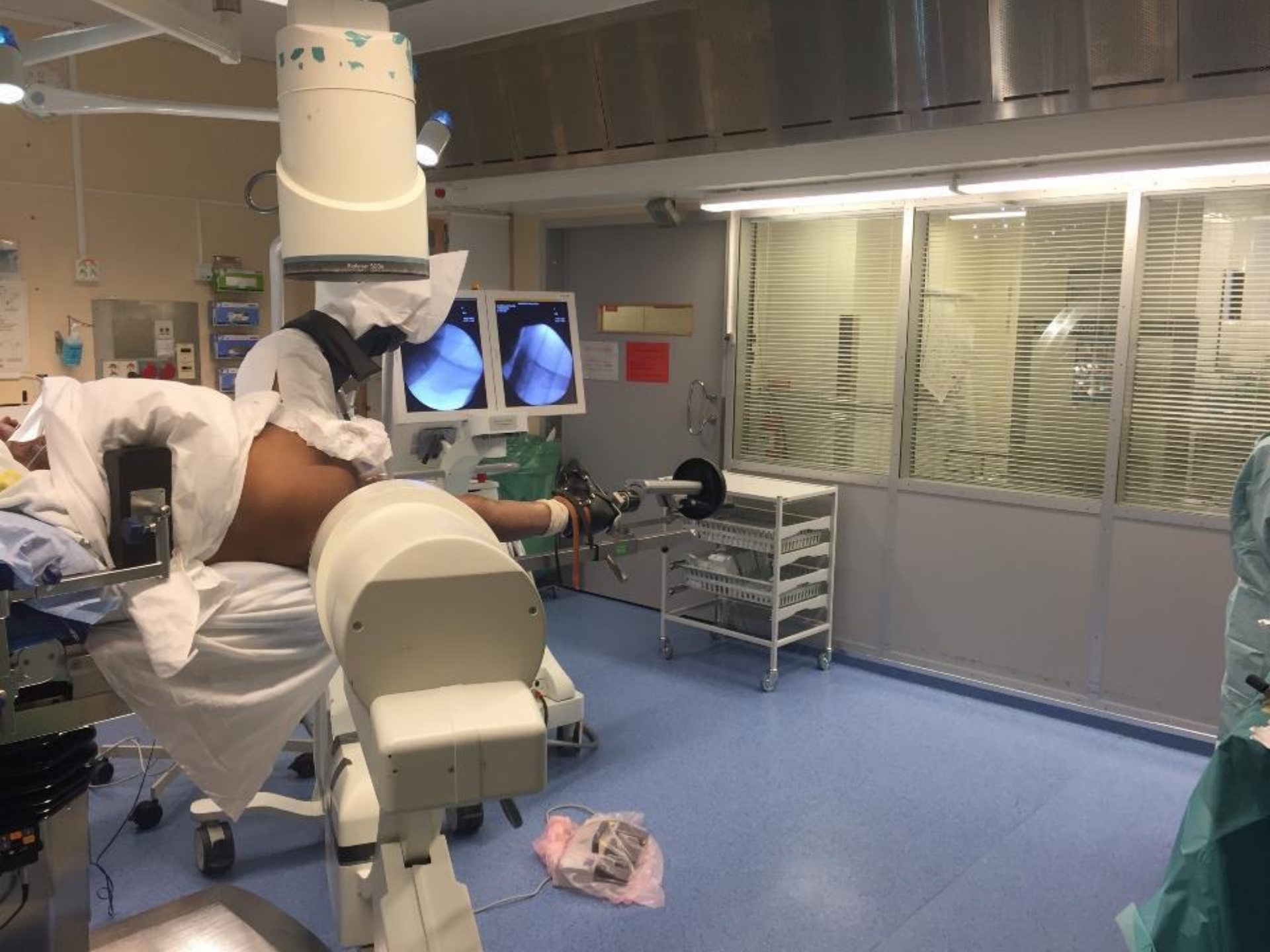

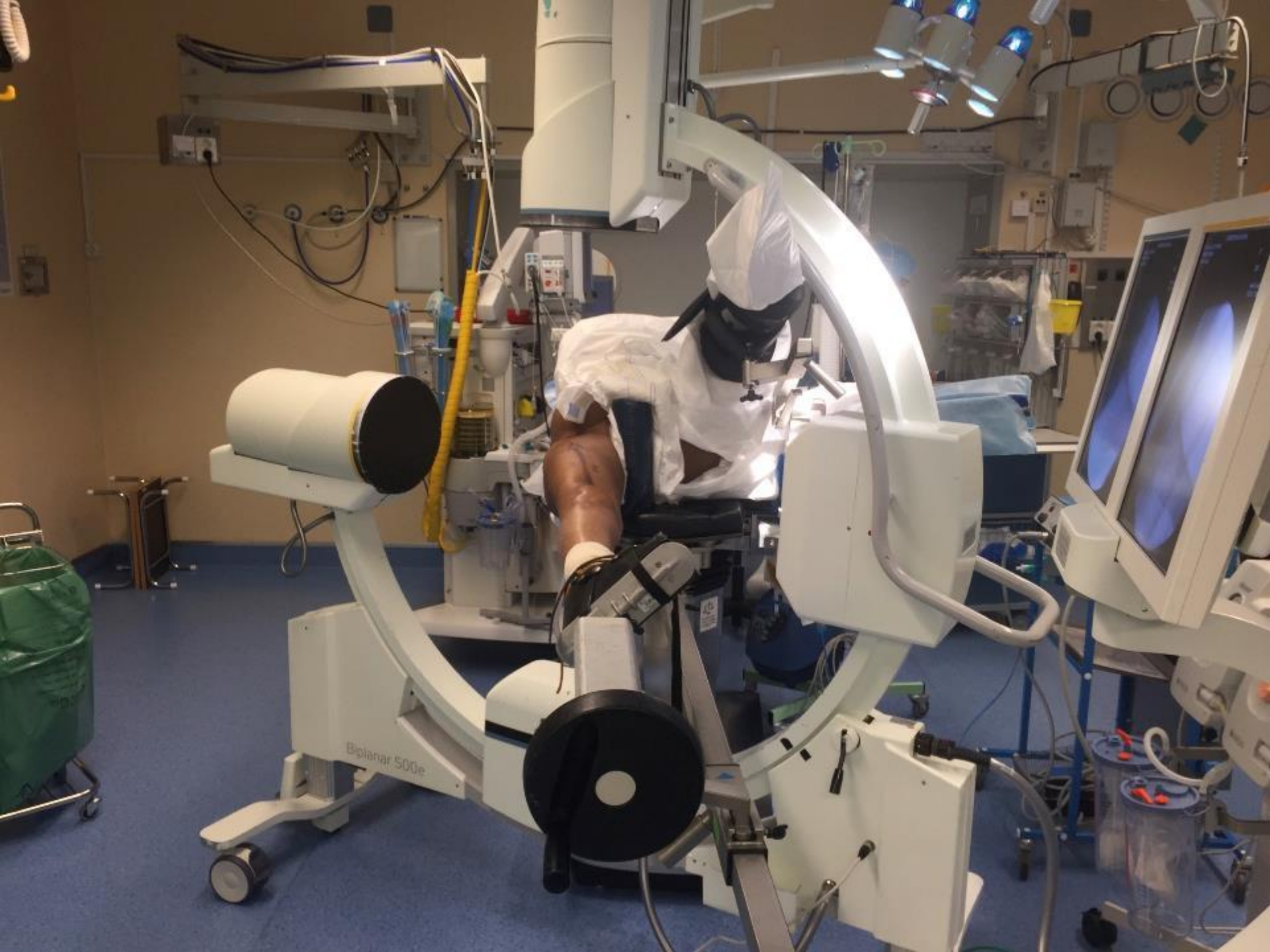

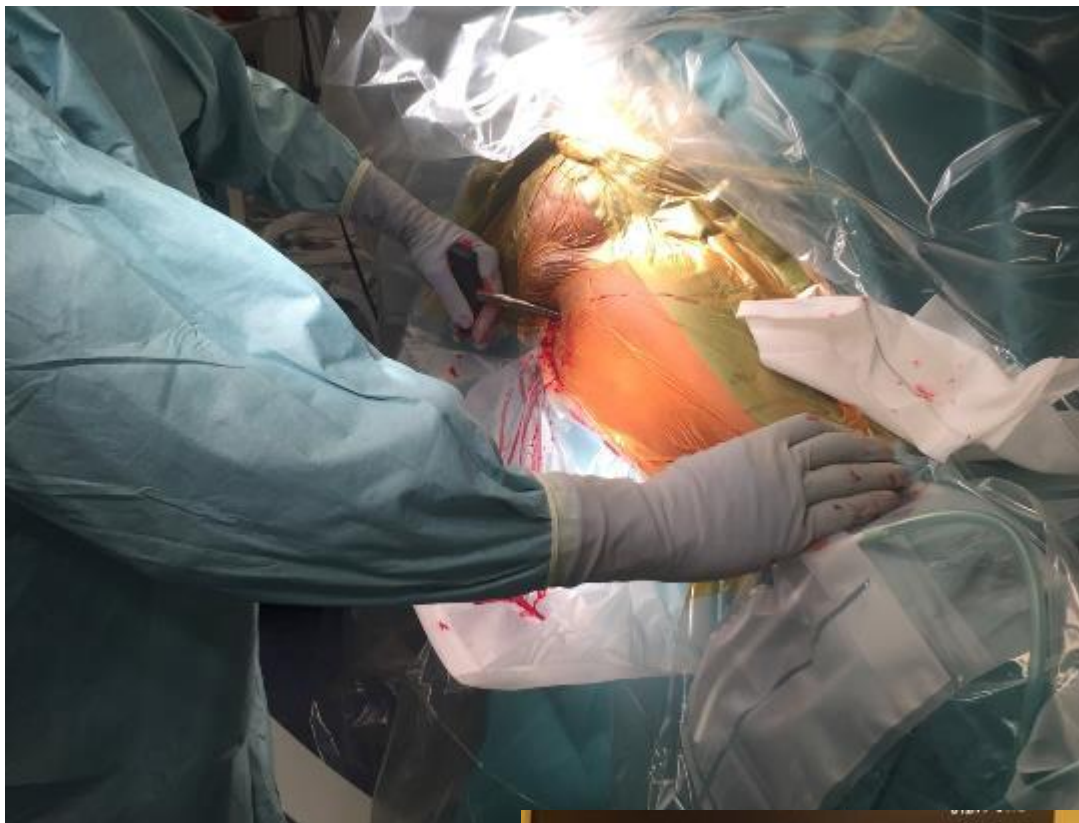

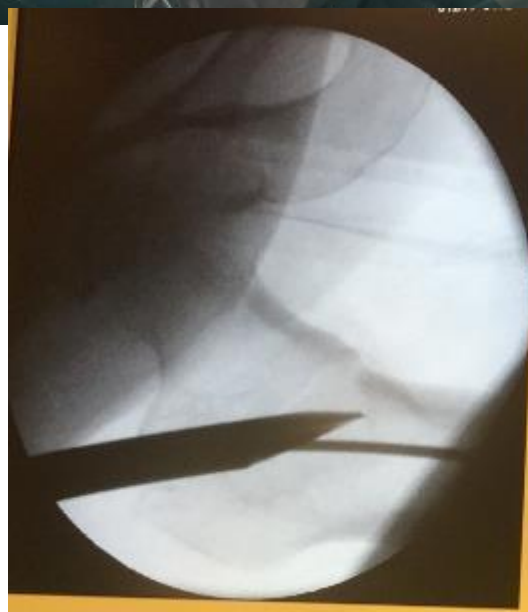

OLORIN

